



Ortopóvoa

Caso de mordida
cruzada anterior



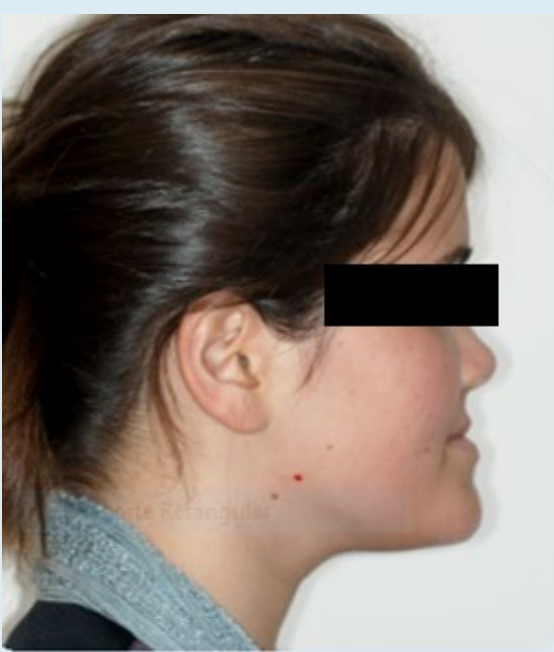

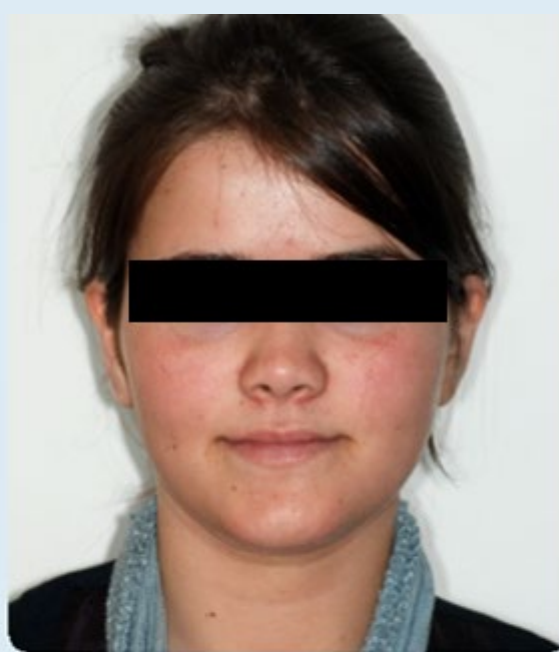

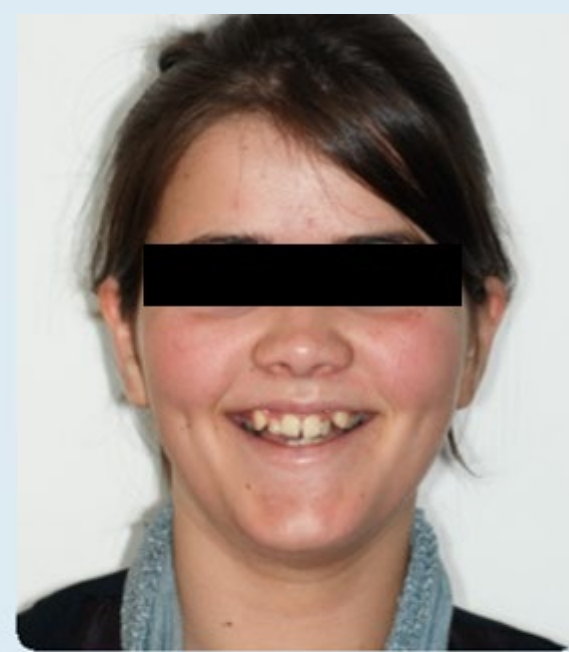

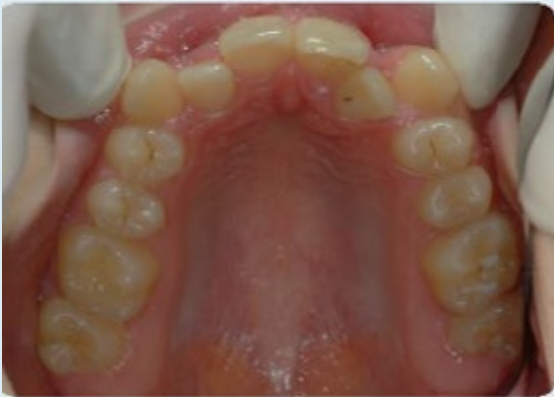

Mordida cruzada anterior

Inicial



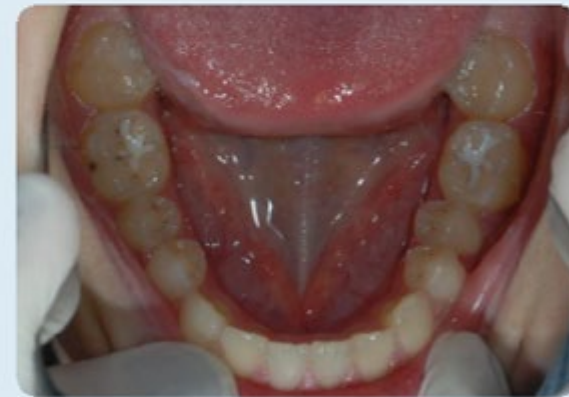

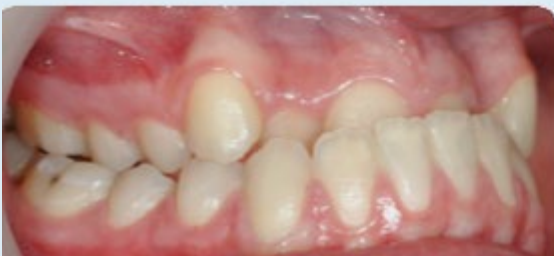

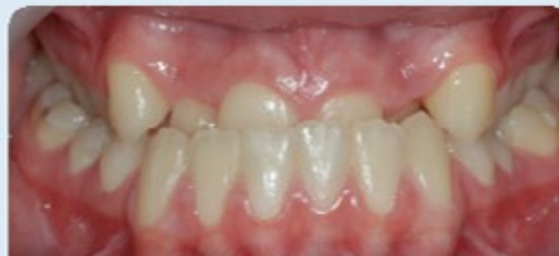

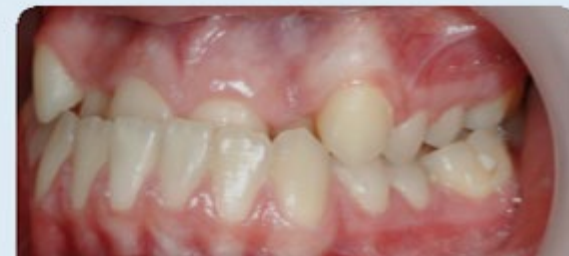

Mordida cruzada anterior

Progresso



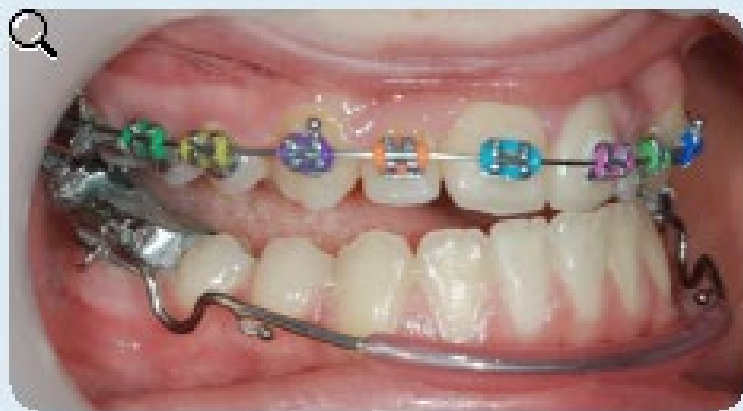

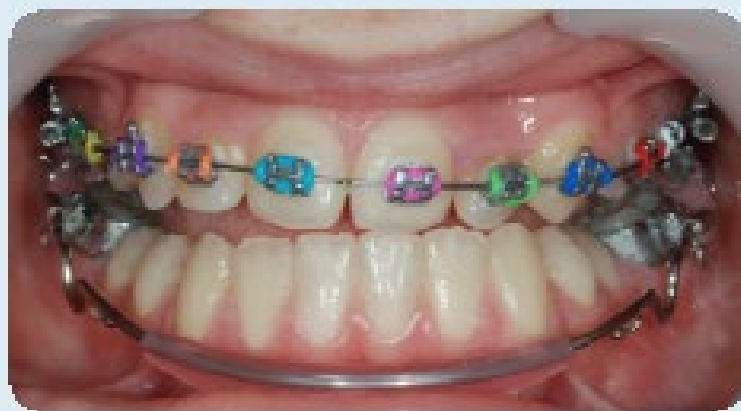

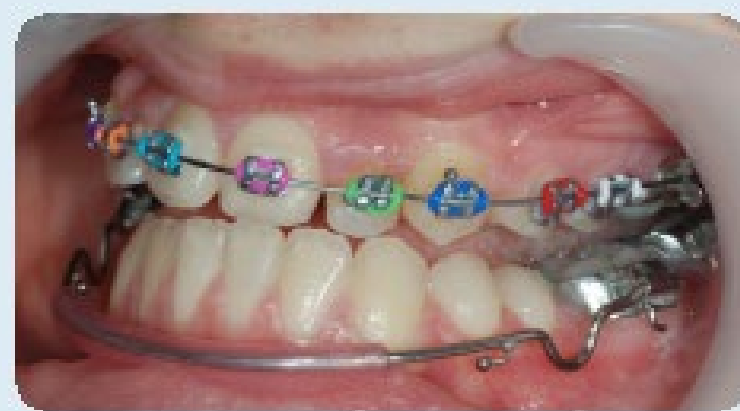

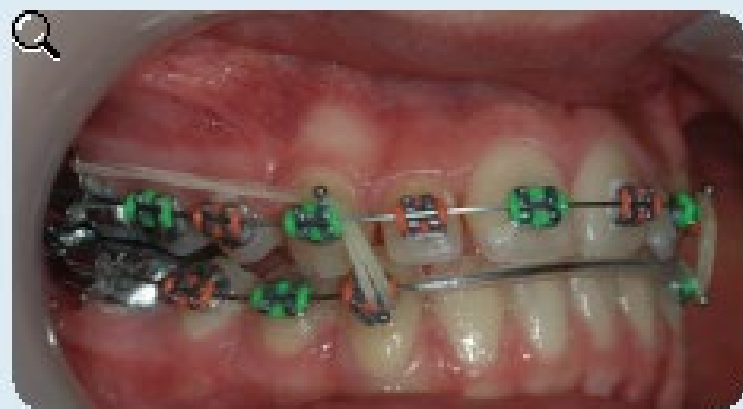

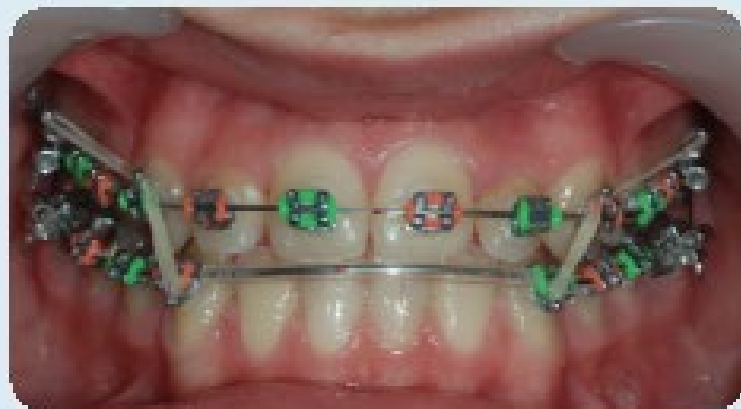

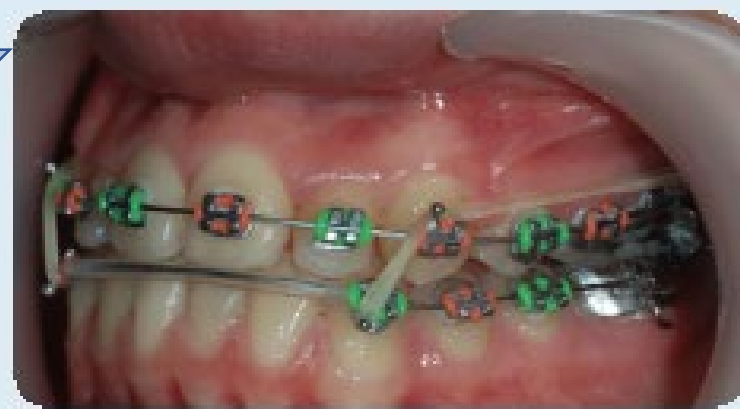

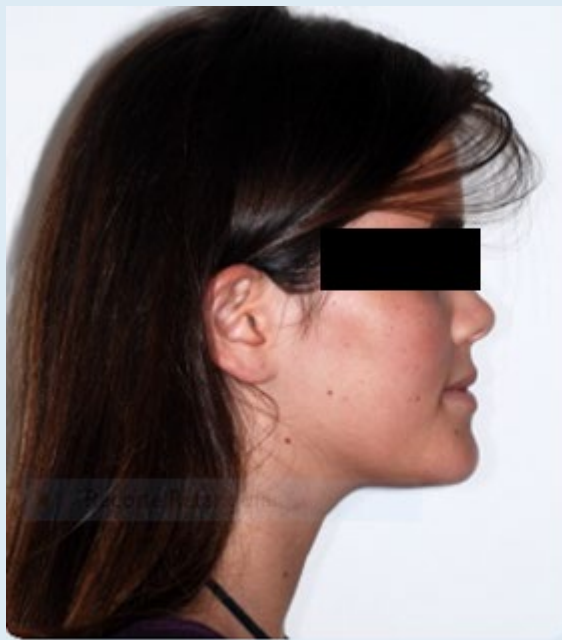

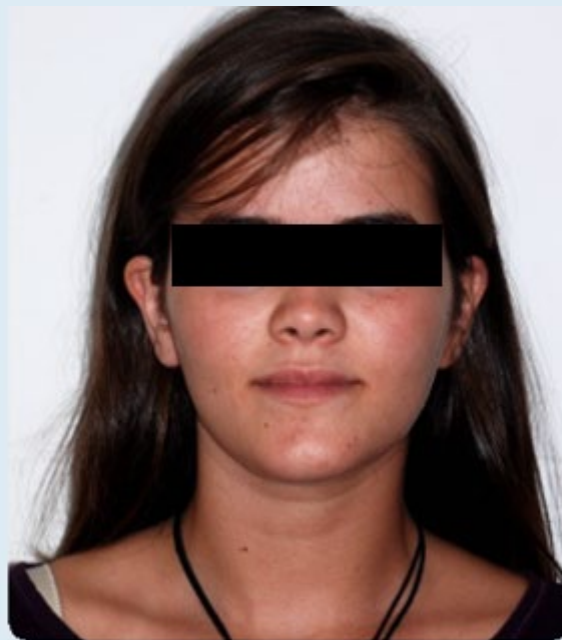

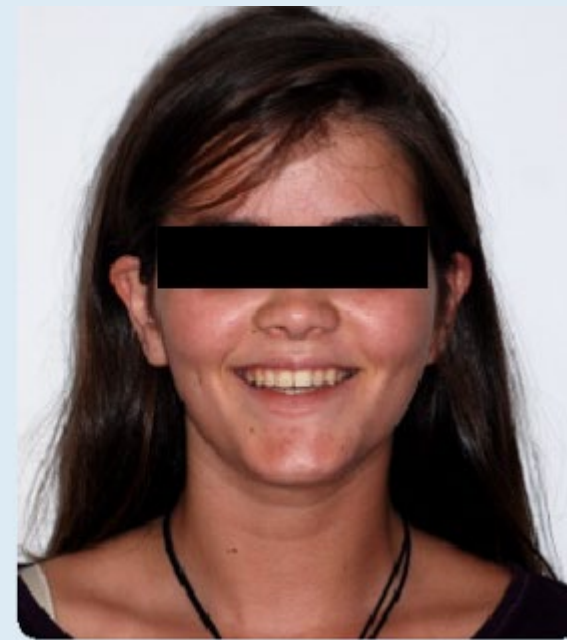

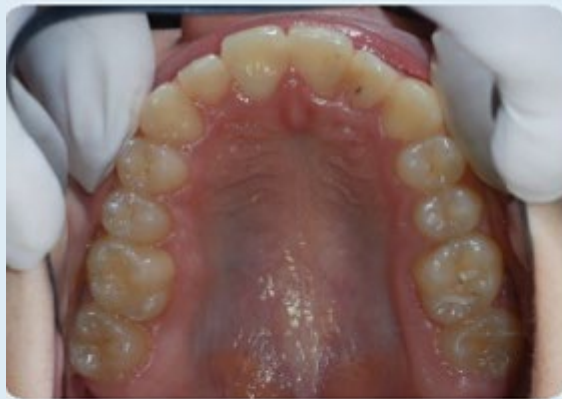

Mordida cruzada anterior



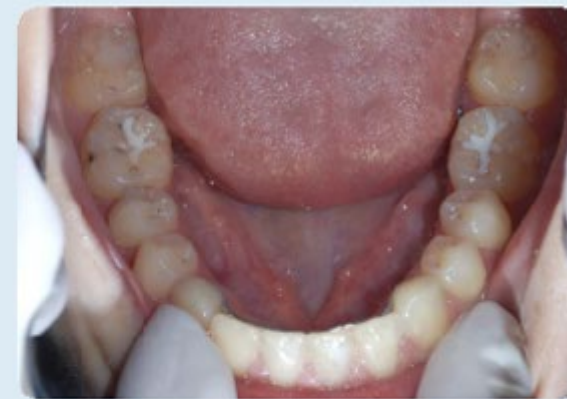

Final





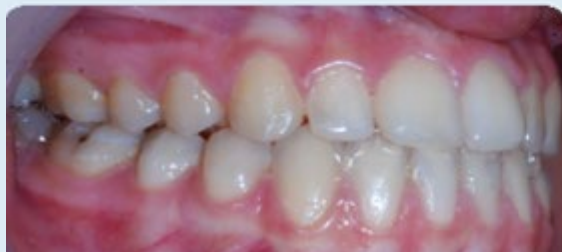

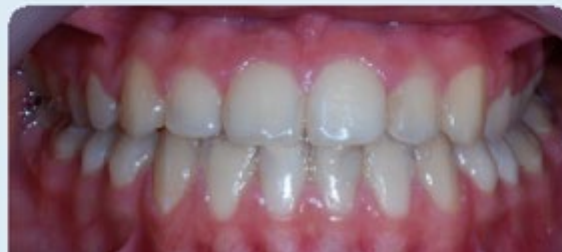

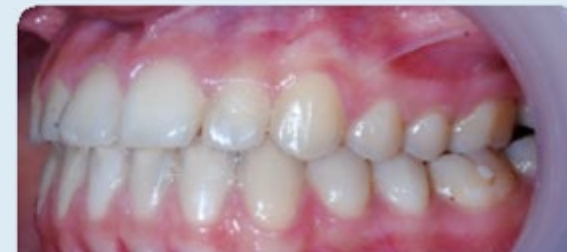

Mordida cruzada anterior

2 anos após o tratamento

