



Ortopóvoa

Caso de mordida
cruzada posterior



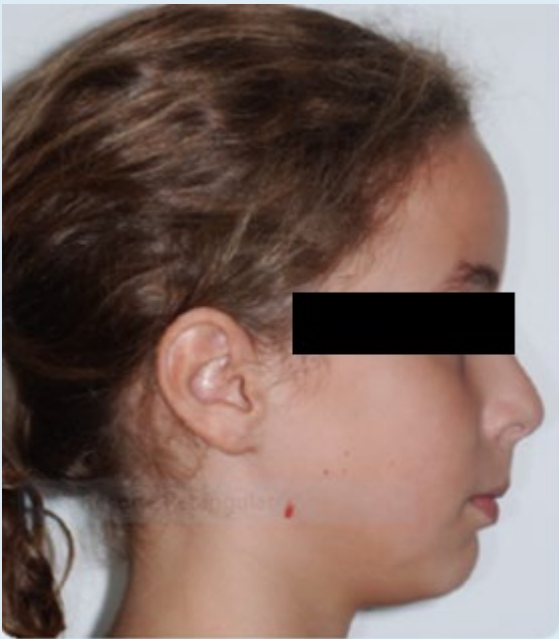

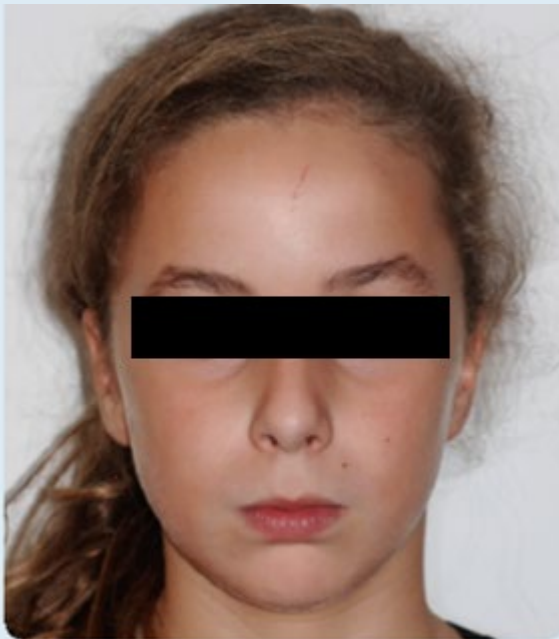

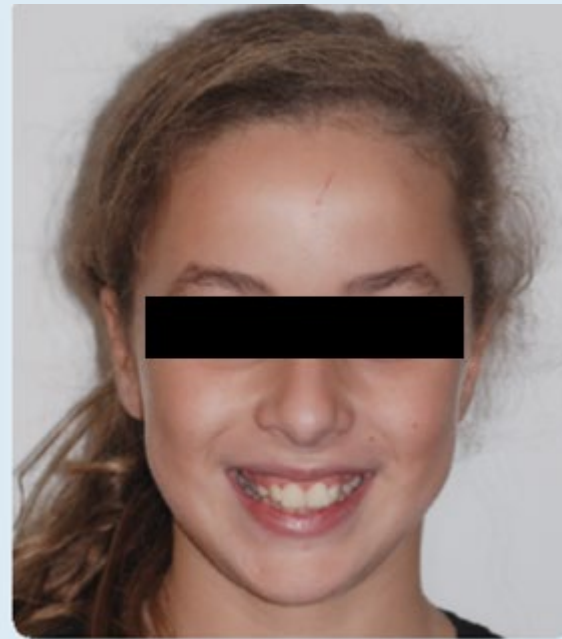

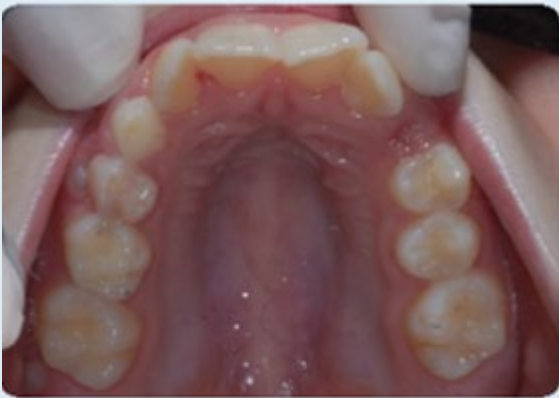

Mordida cruzada posterior

Inicial



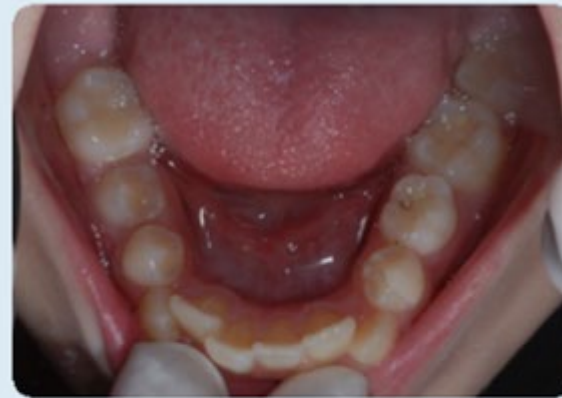

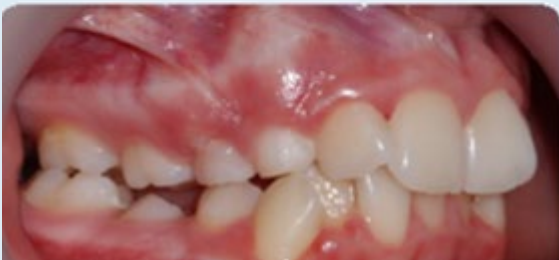

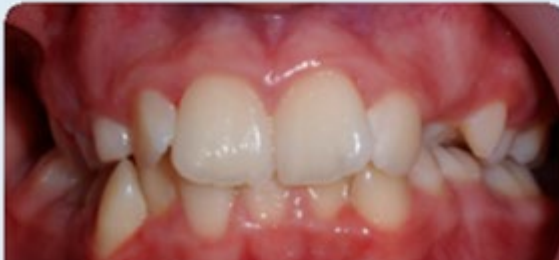

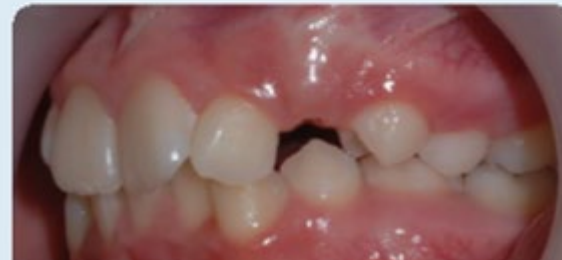

Mordida cruzada posterior

Progresso





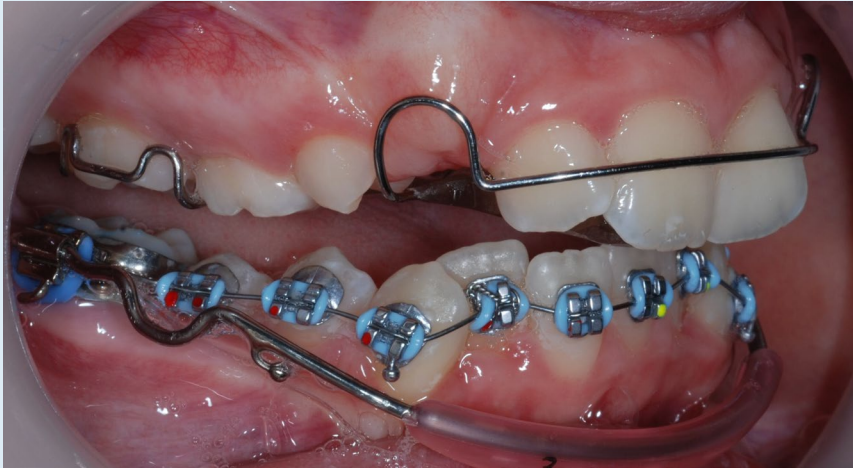

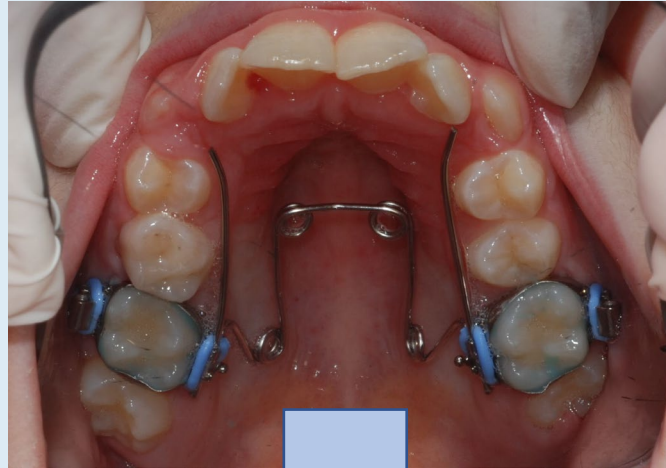

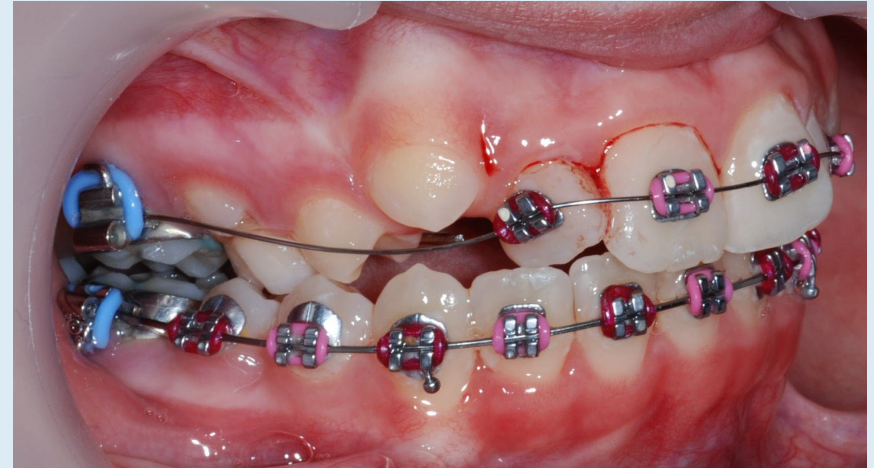

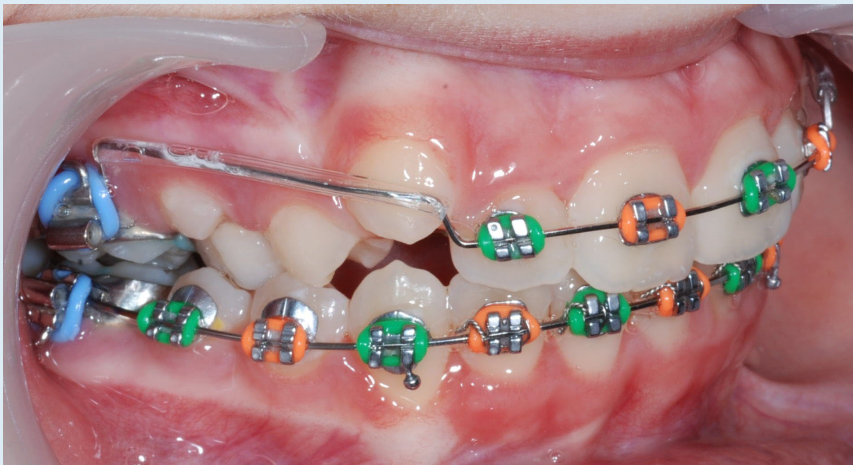

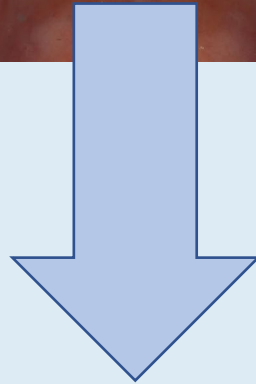

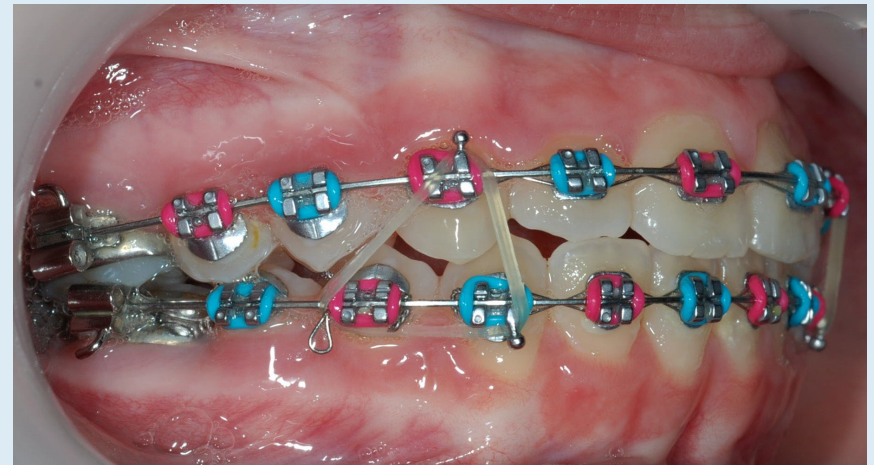

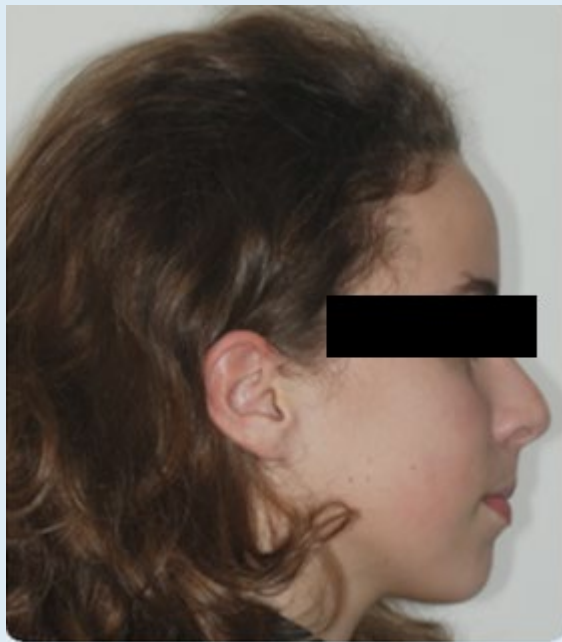

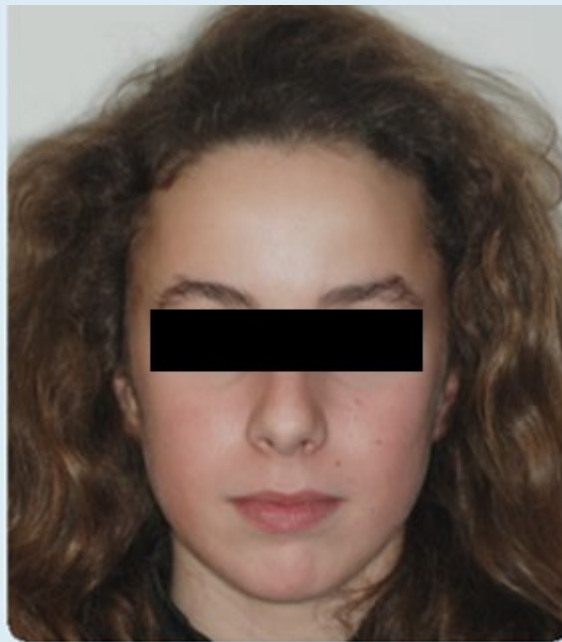

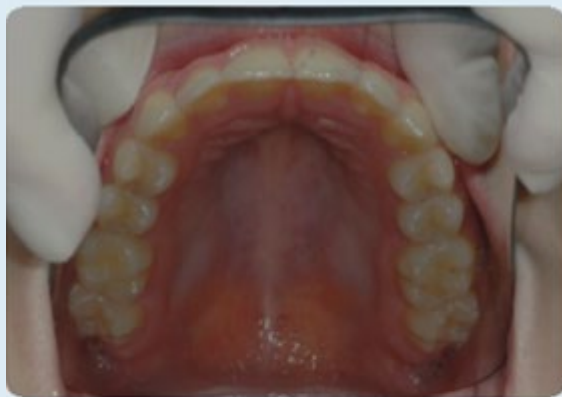

Mordida cruzada posterior

Final





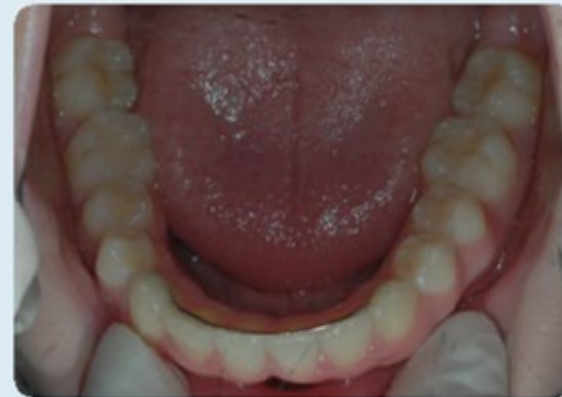

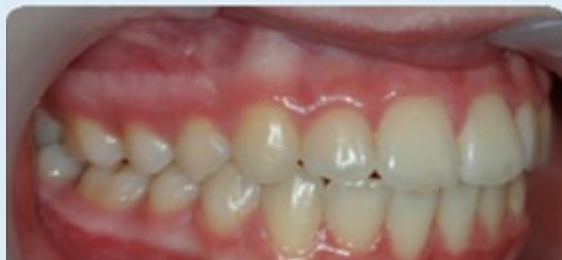

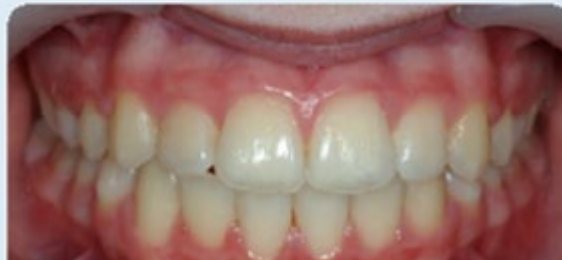

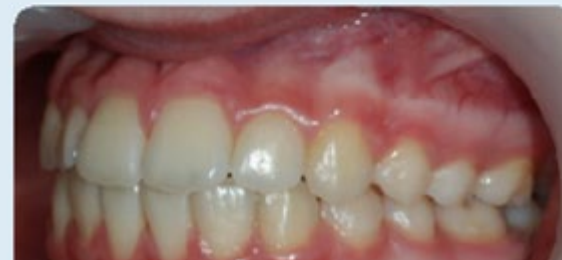

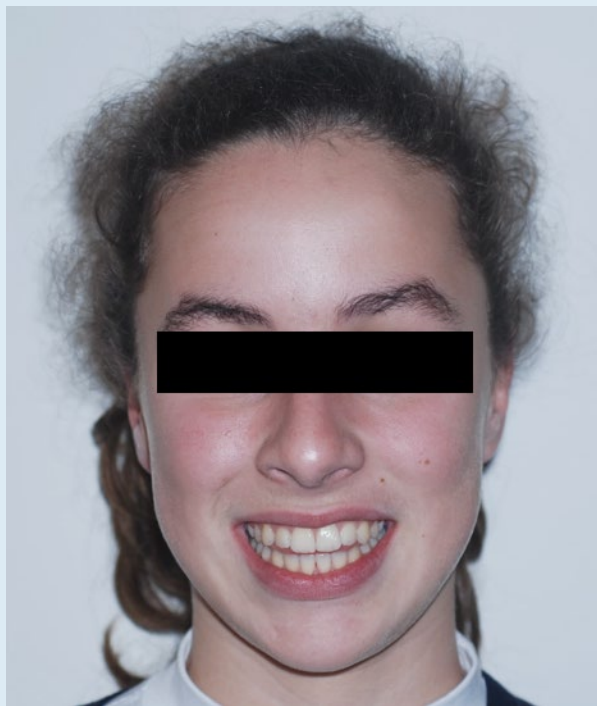

Mordida cruzada posterior

2 anos após o tratamento

