



Ortopóvoa

Case of adult severe
crowding class I treated
with extractions



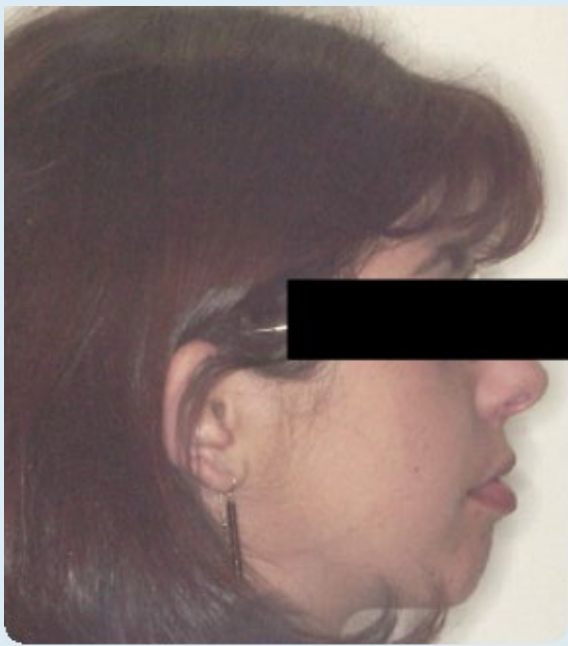

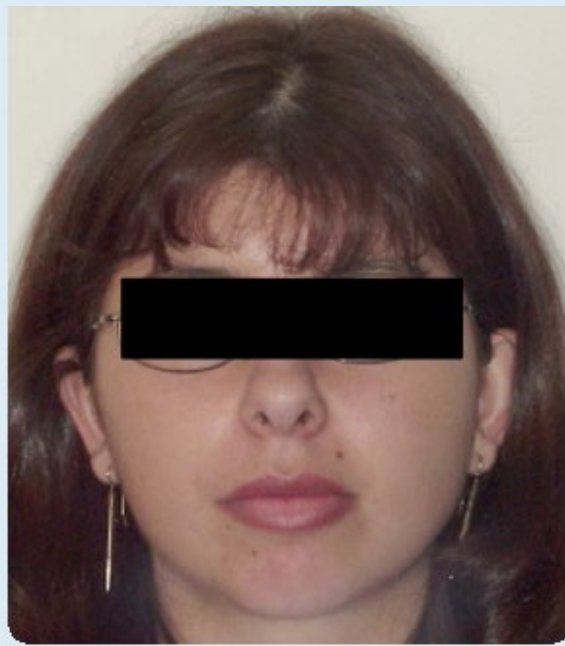

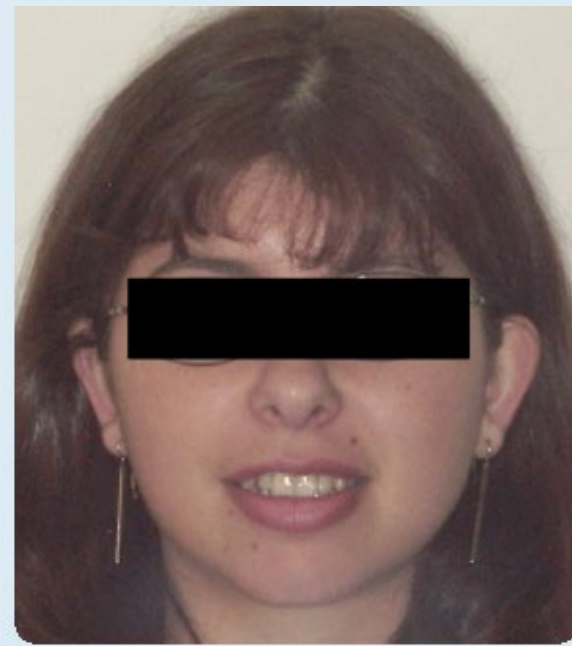

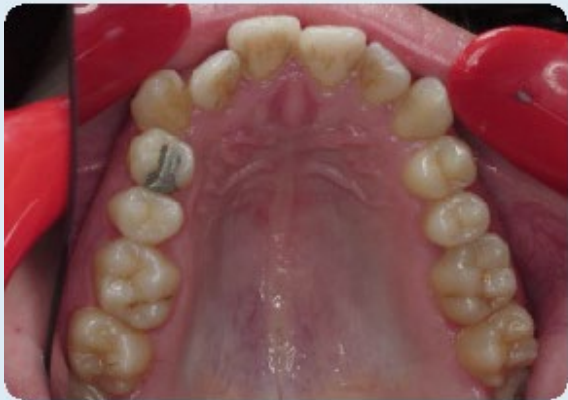

**Adult severe crowding Class I
treated with extractions**



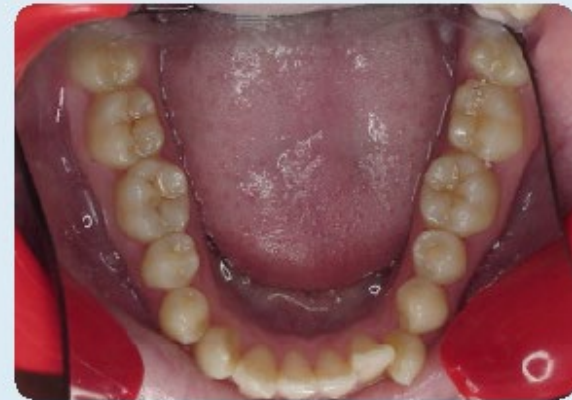

Initial





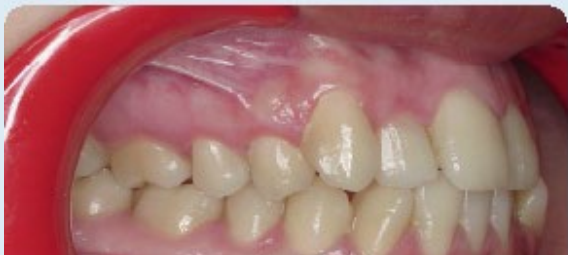

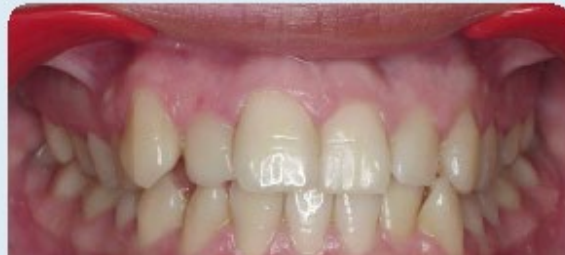

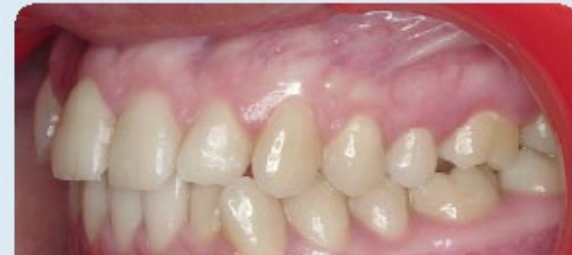

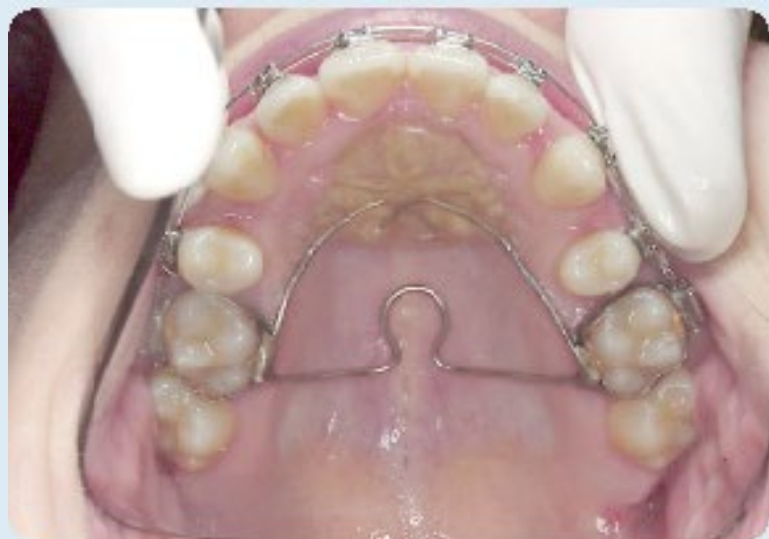

**Adult severe crowding Class I
treated with extractions**

Progress





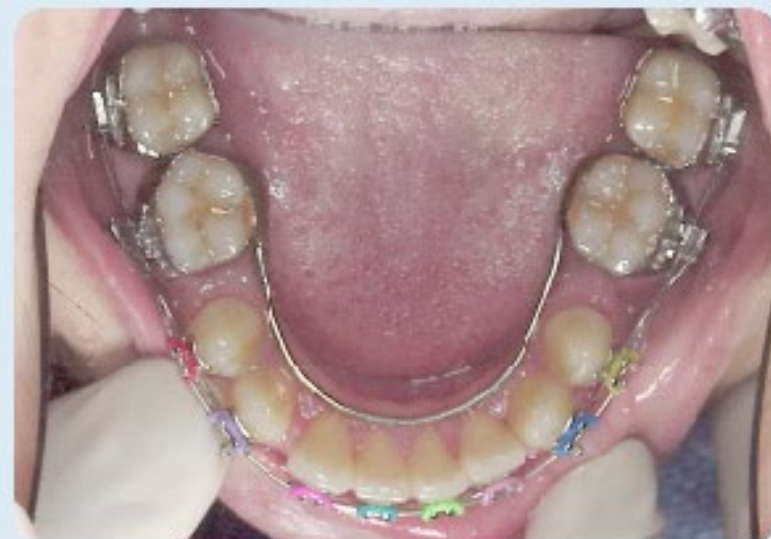

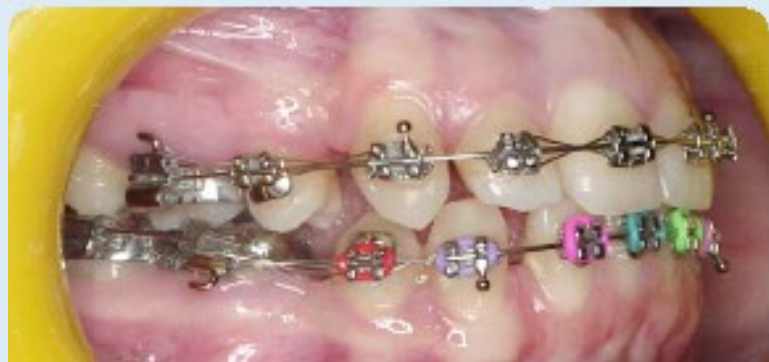

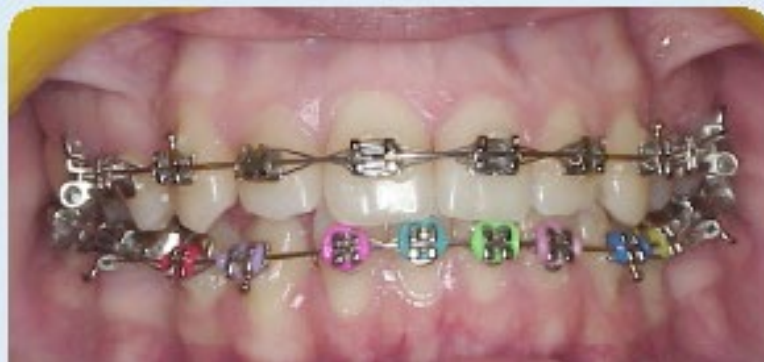

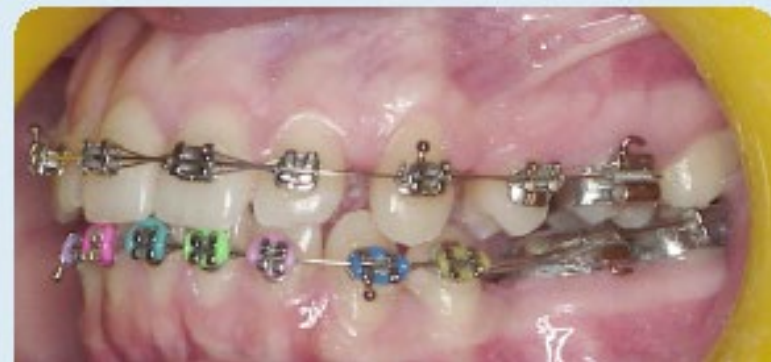

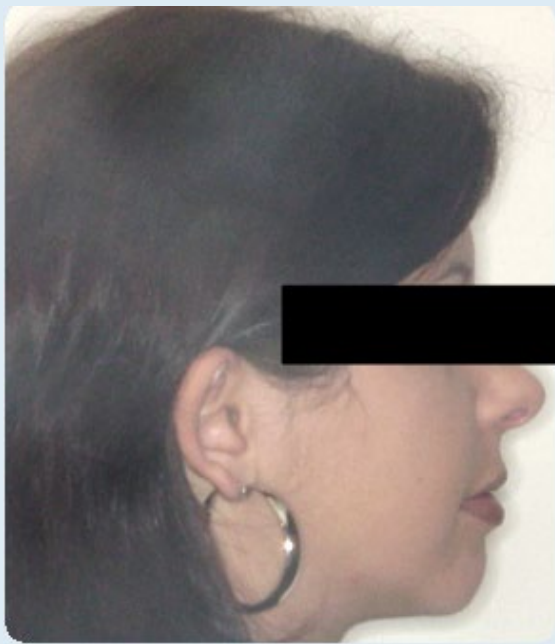

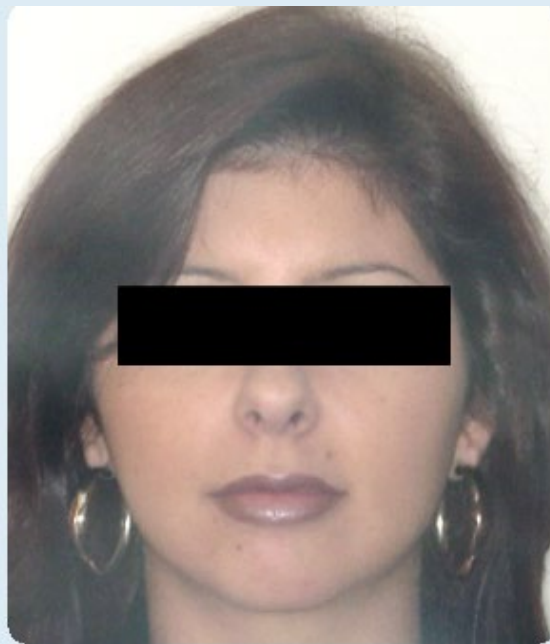

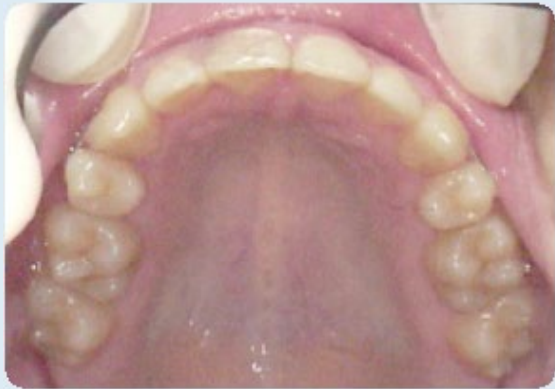

**Adult severe crowding Class I
treated with extractions**



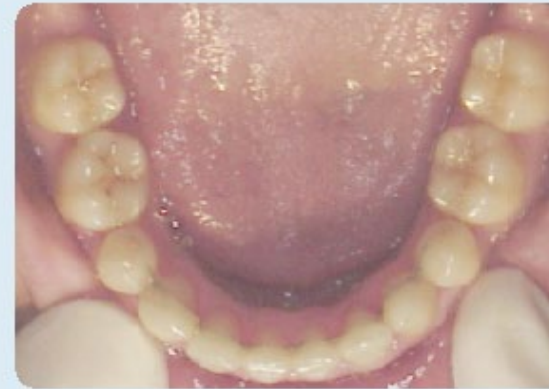

Final





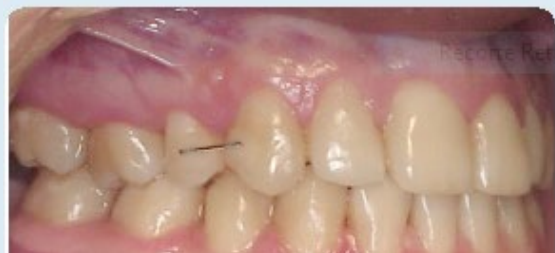

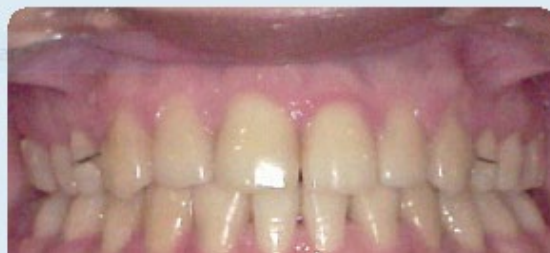

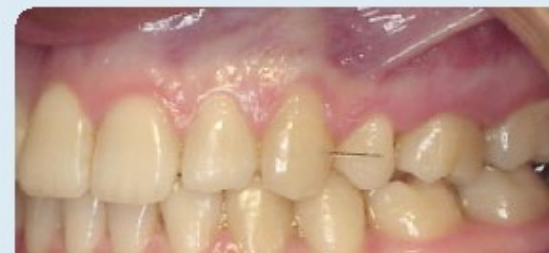

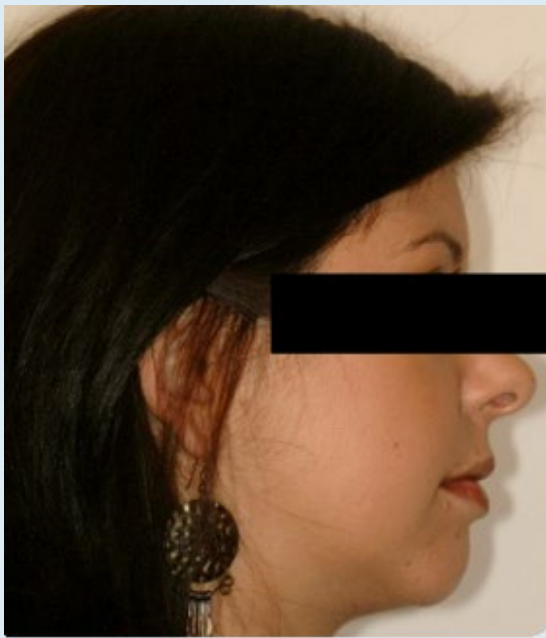

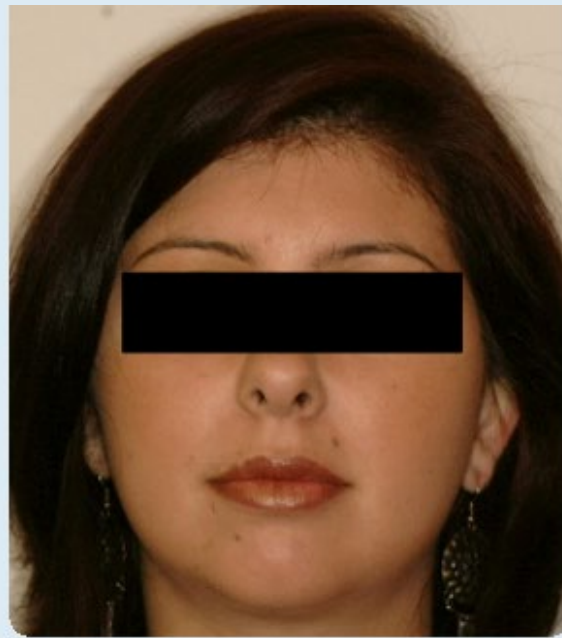

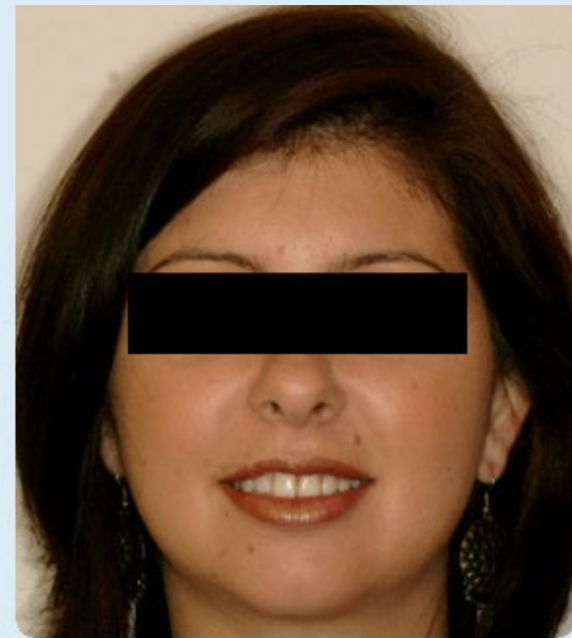

**Adult severe crowding Class I
treated with extractions**

2 years after treatment

