



Οrτοπόνοα

Case of anterior crossbite



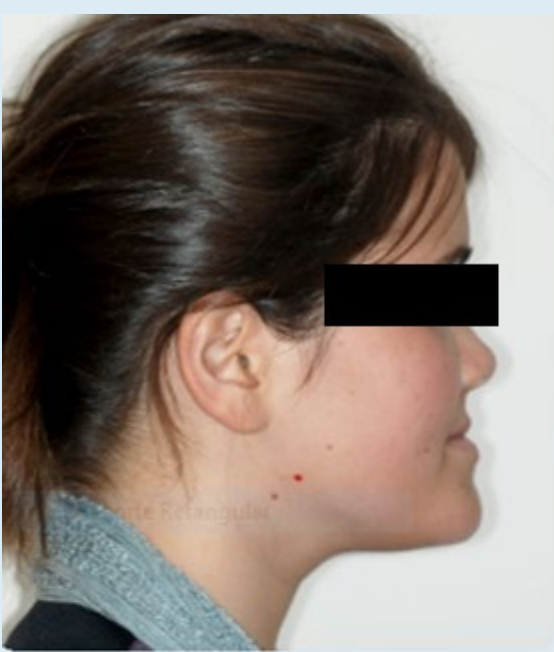

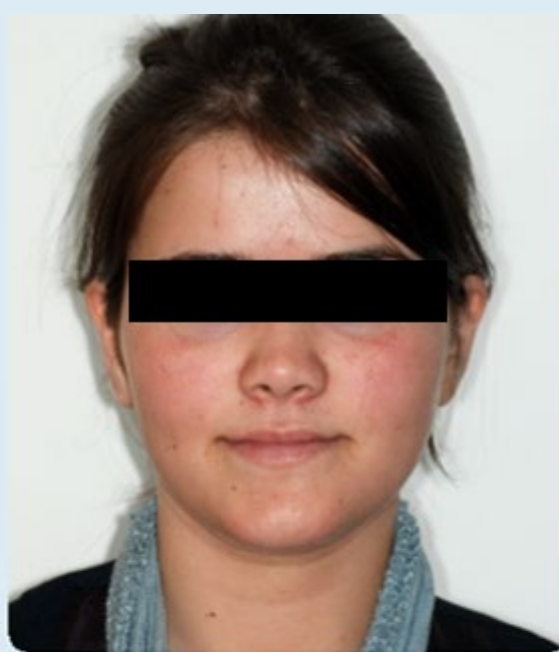

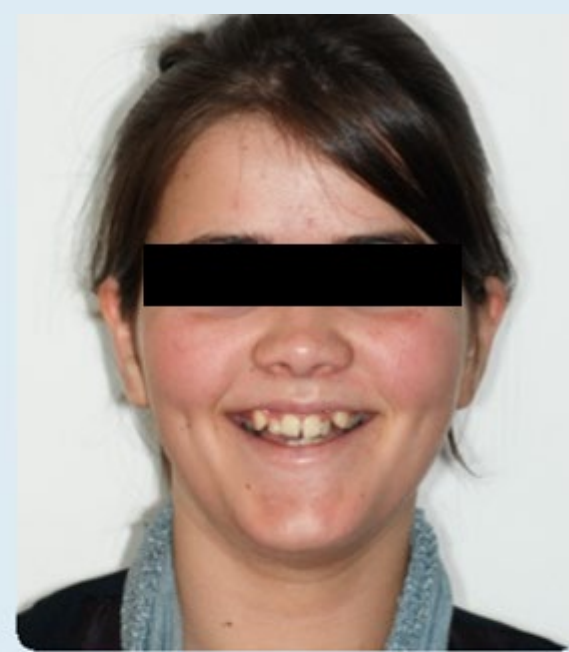

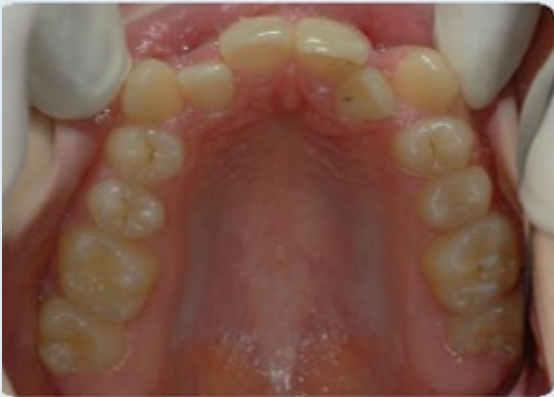

Anterior crossbite

Initial



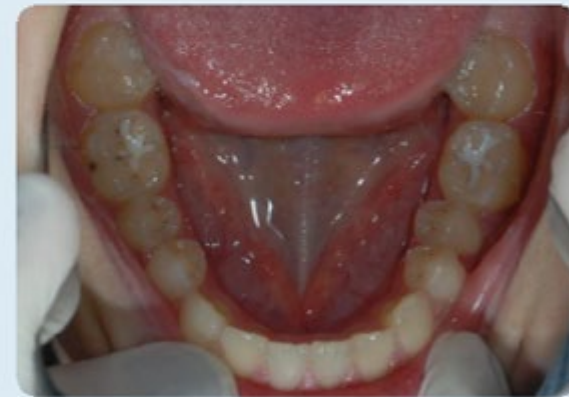

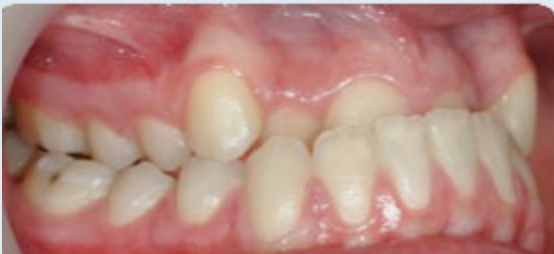

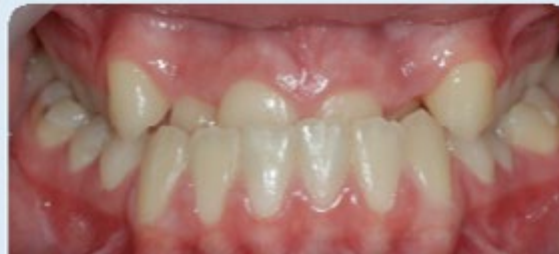

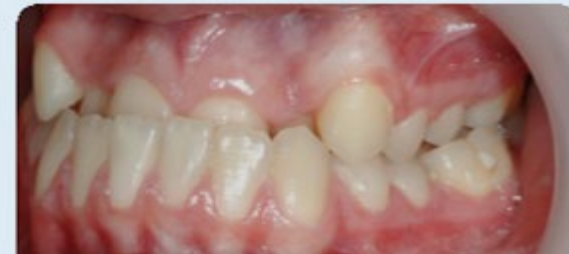

Anterior crossbite

Progress





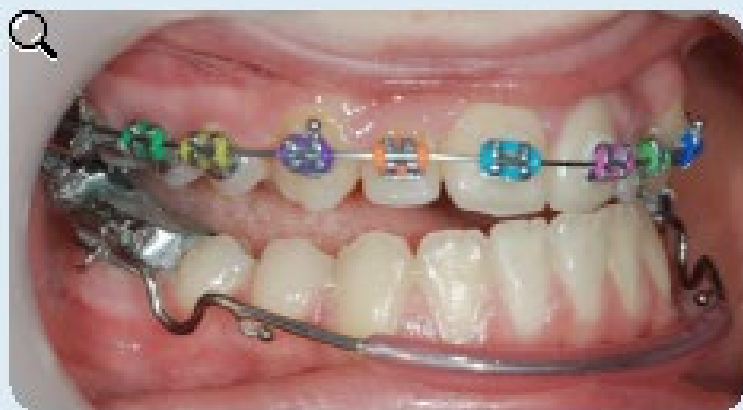

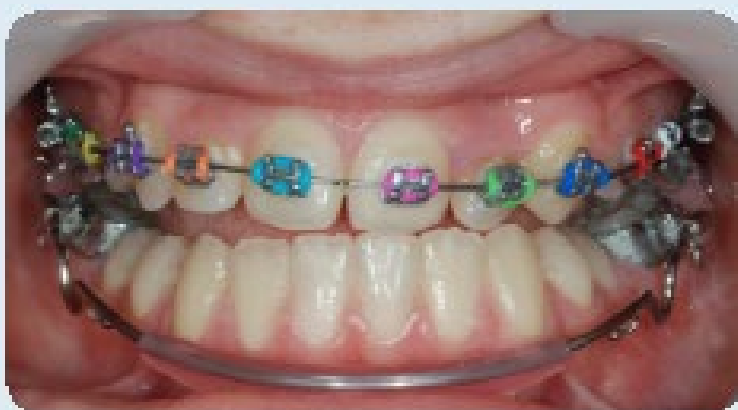

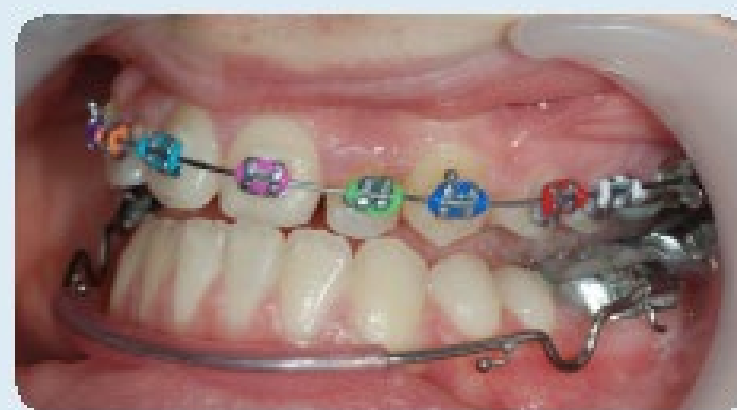

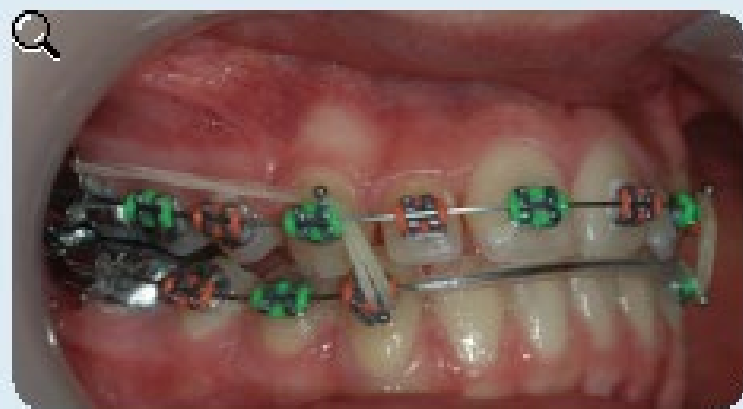

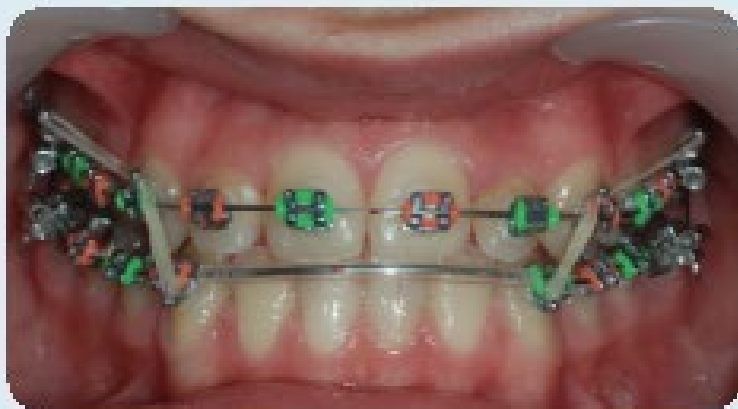

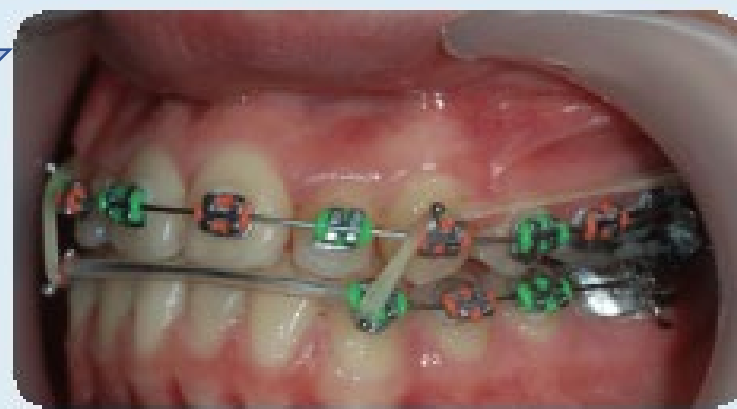

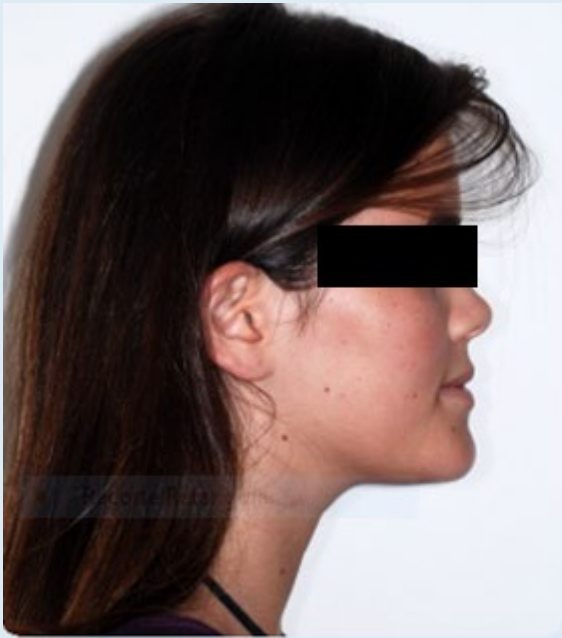

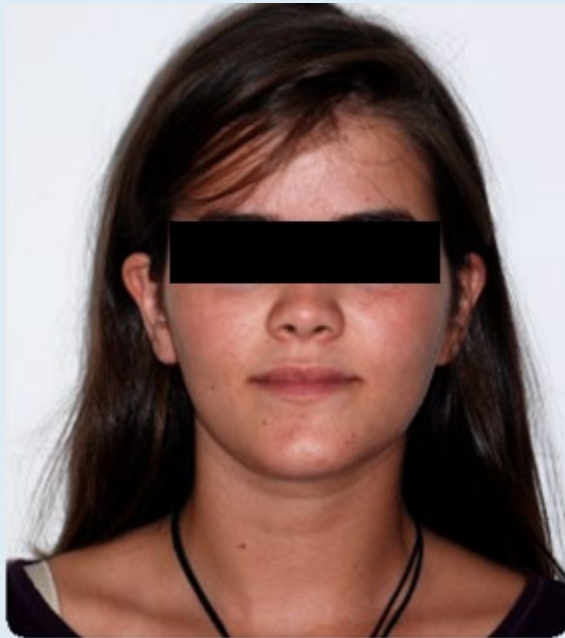

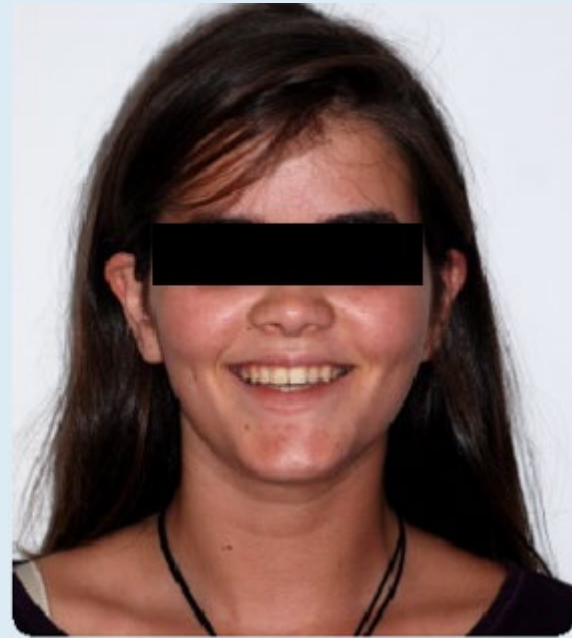

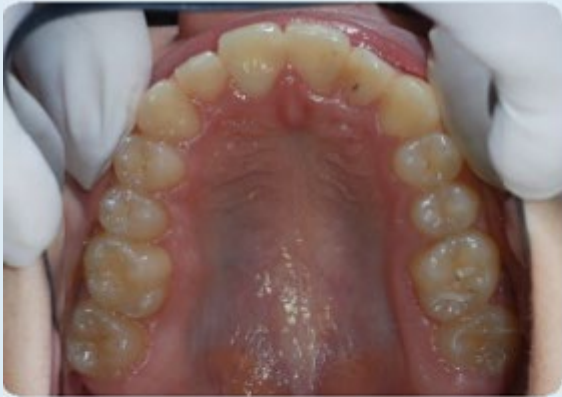

Anterior crossbite



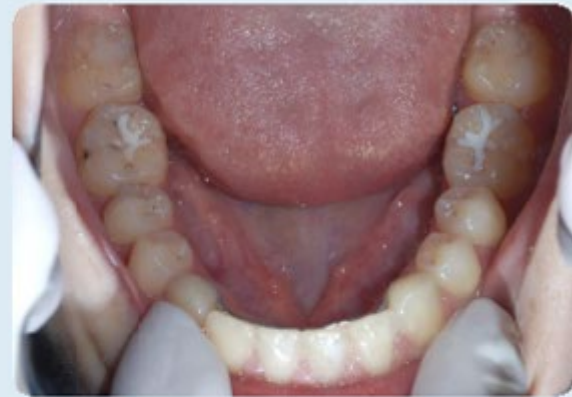

Final





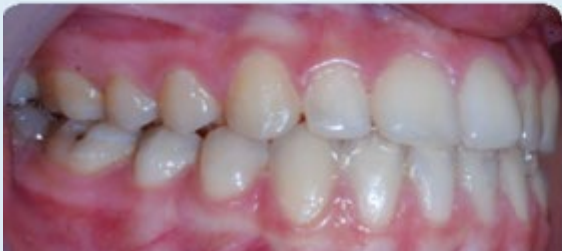

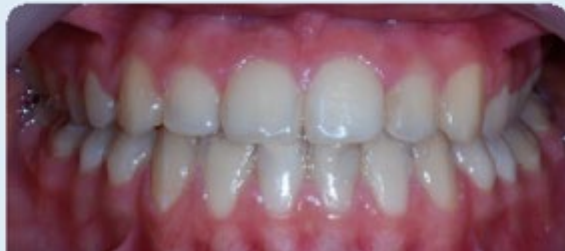

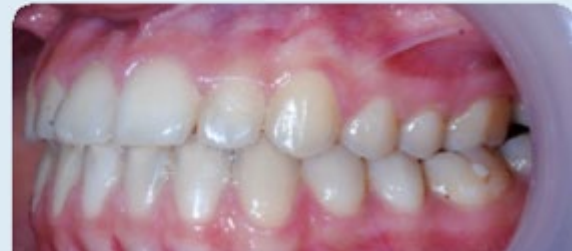

Anterior crossbite

2 years after treatment

