



Ortopóvoa

Case of deep-bite



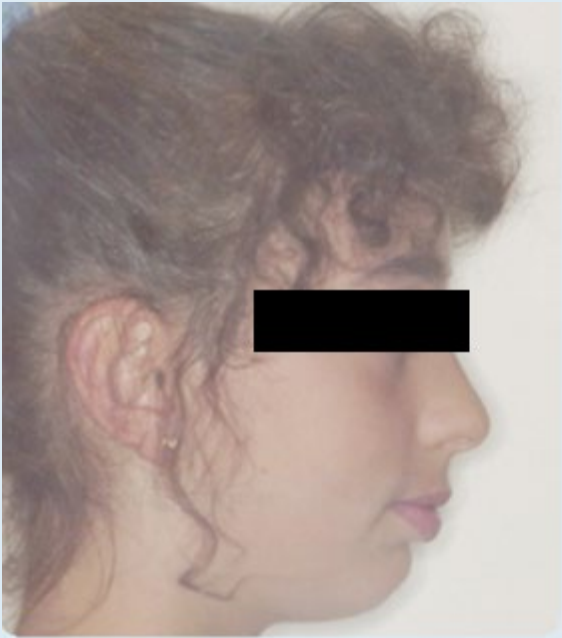

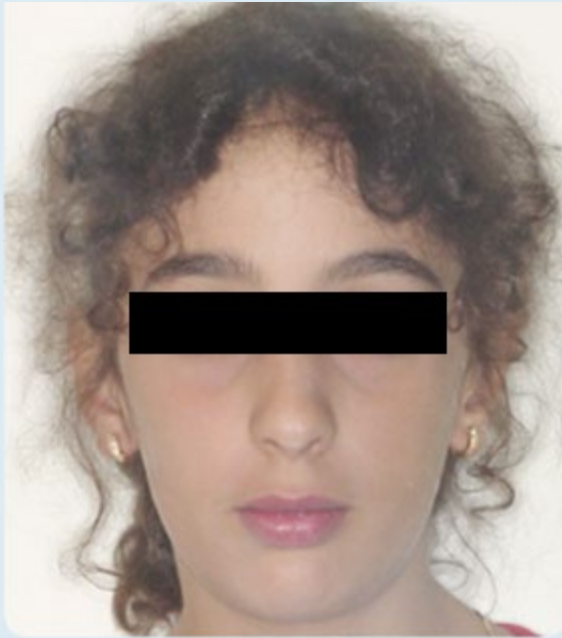

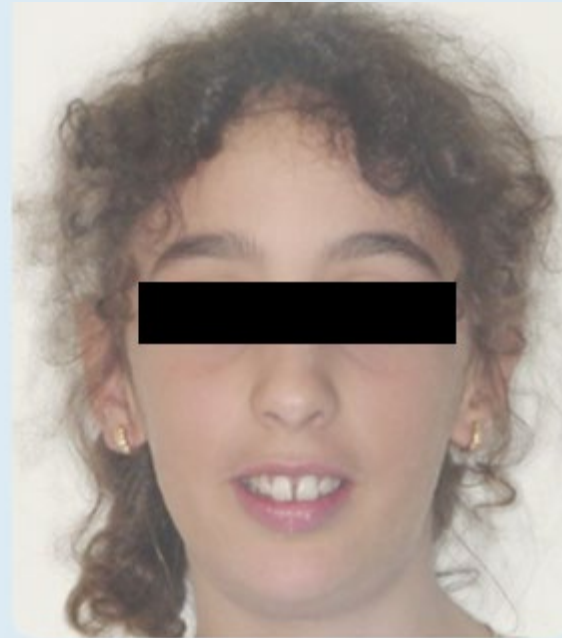

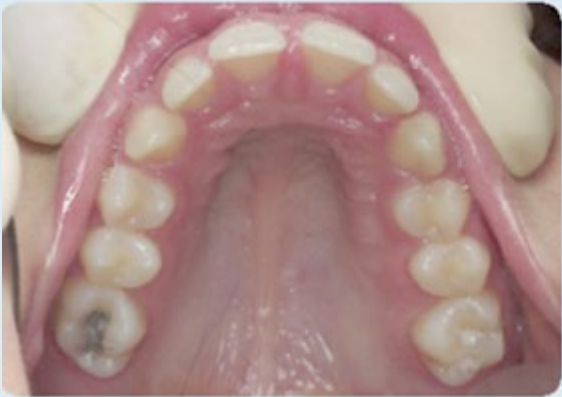

Deep-bite

Initial



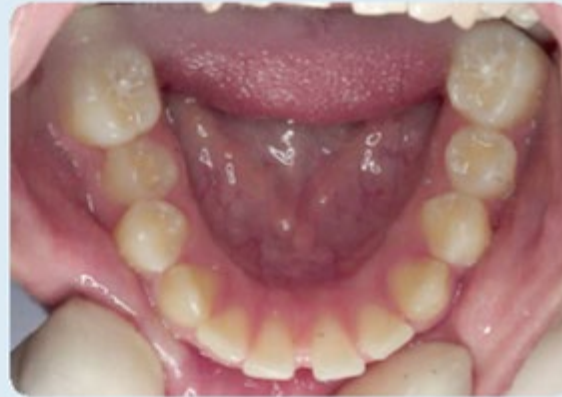

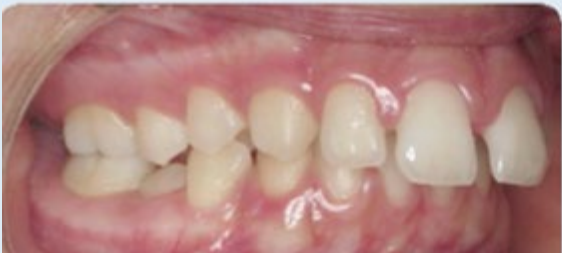

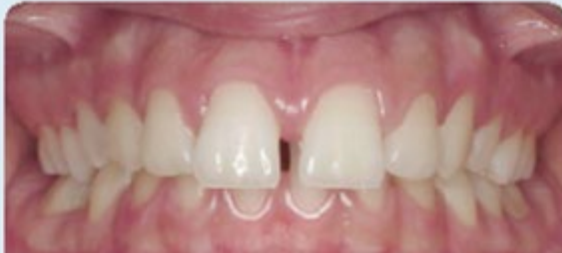

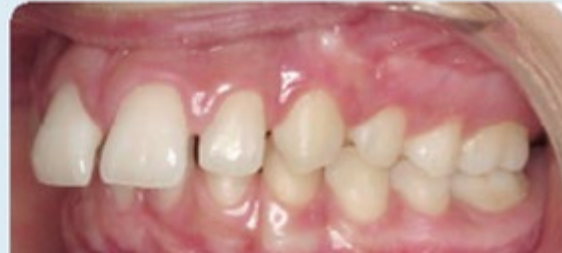

Deep-bite

Progress





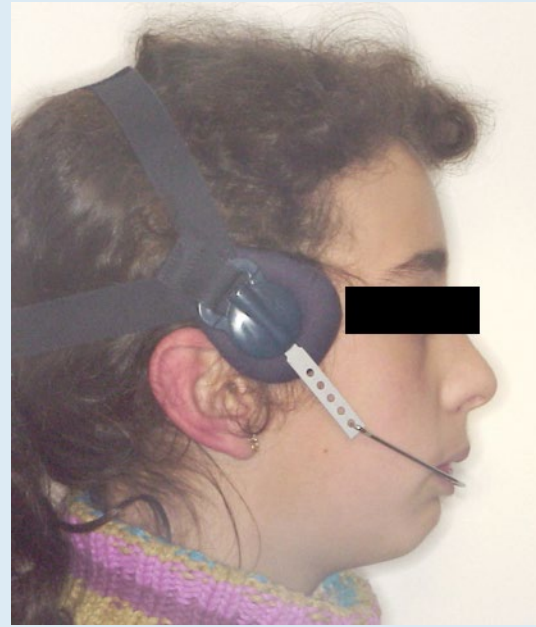

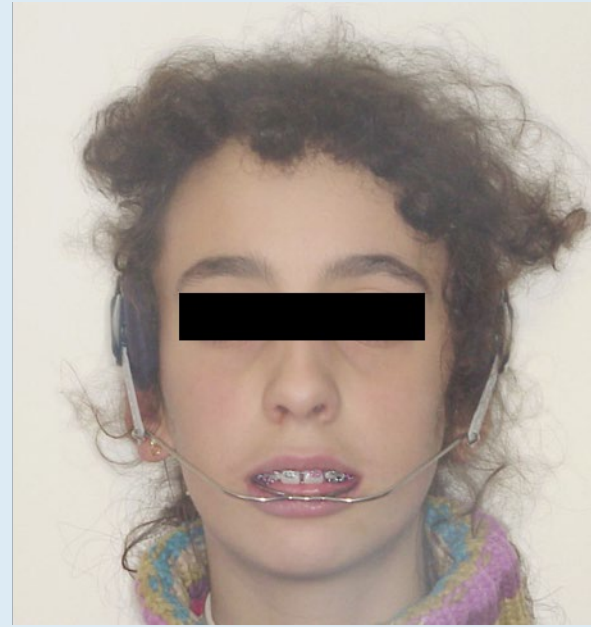

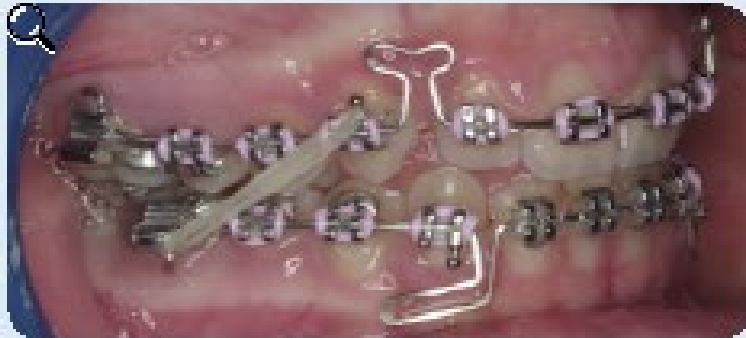

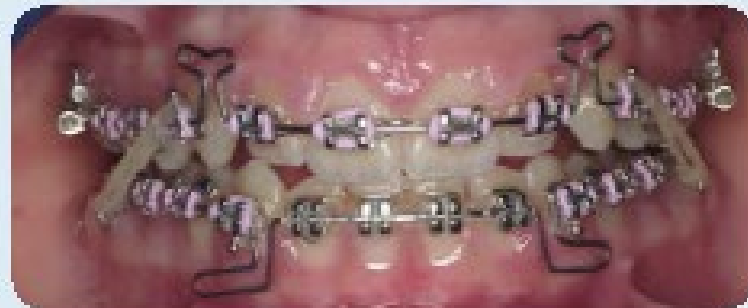

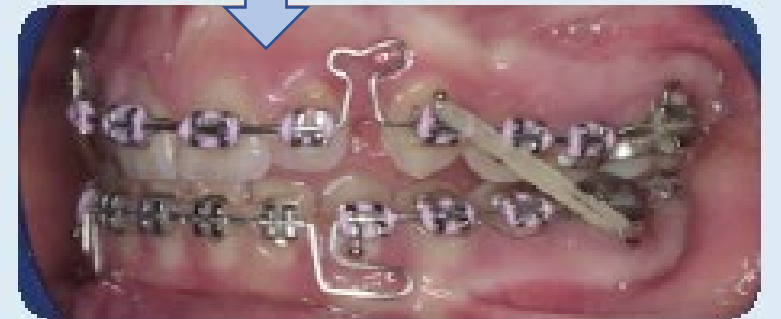

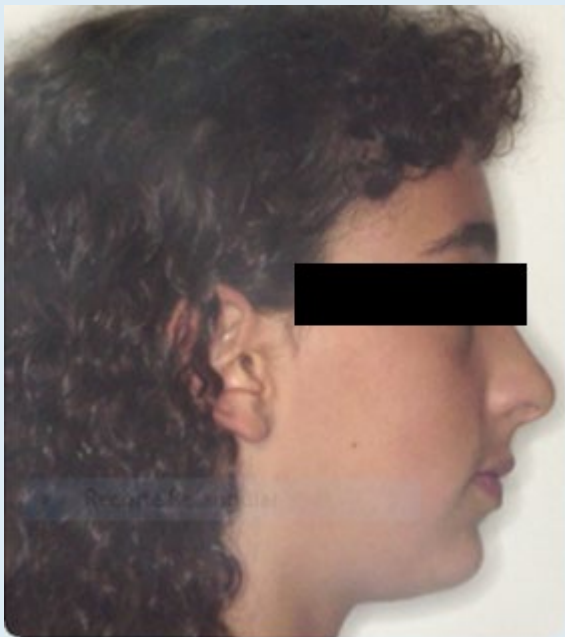

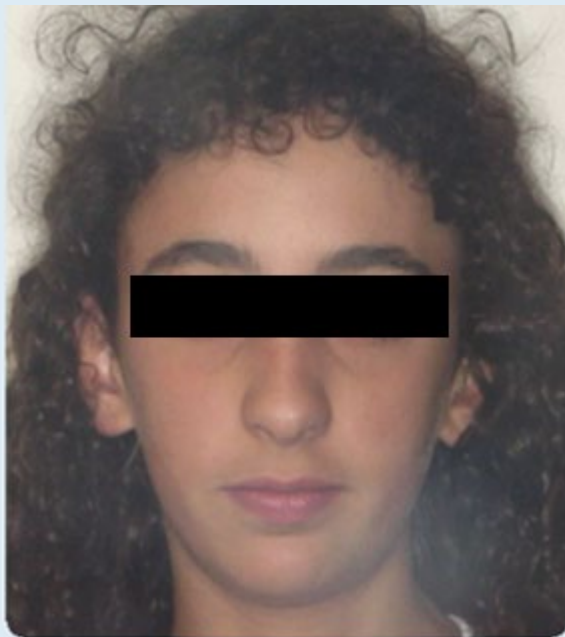

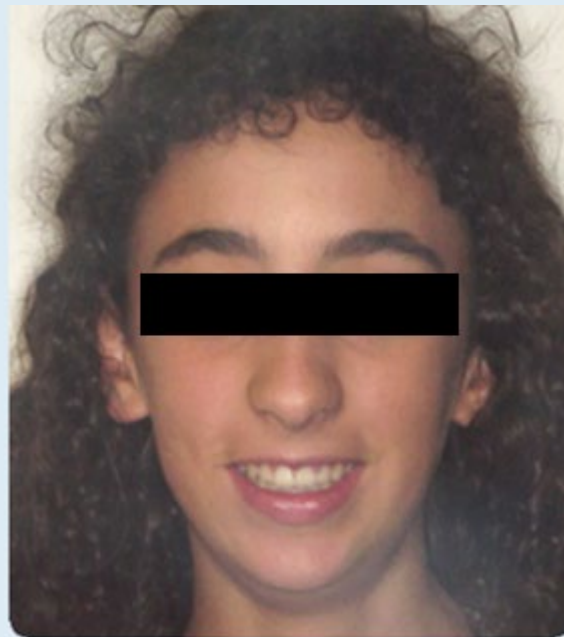

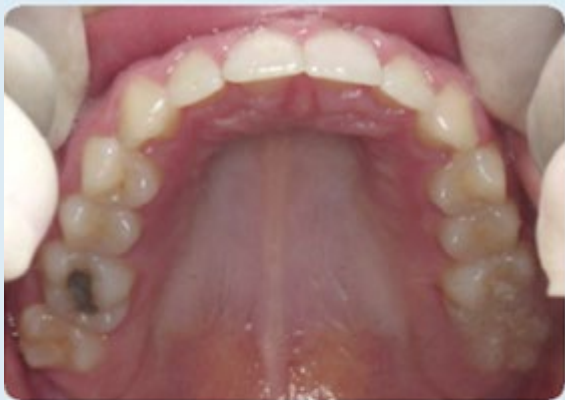

Deep-bite



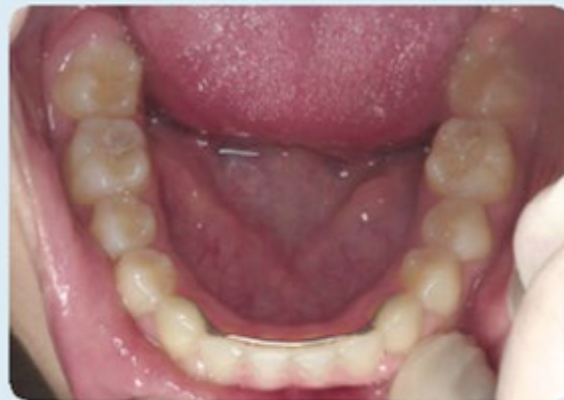

Final





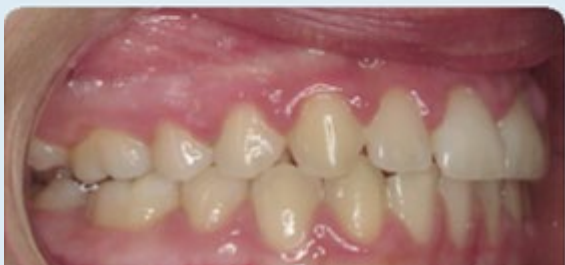

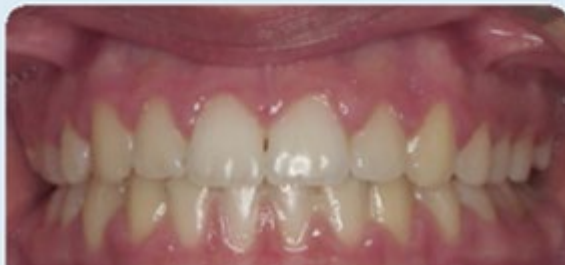

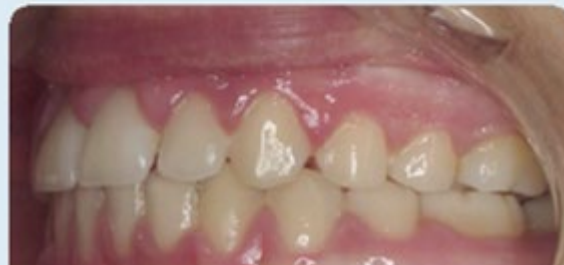

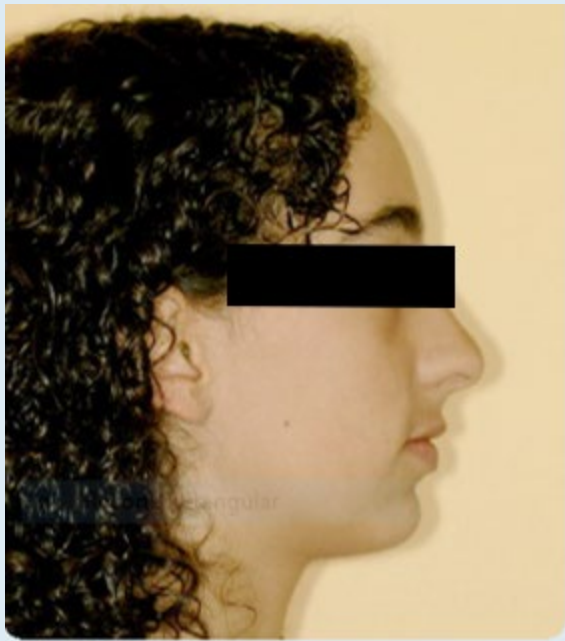

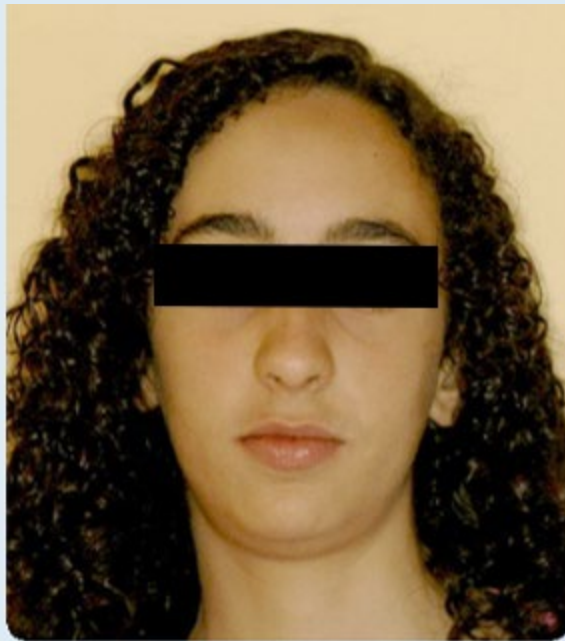

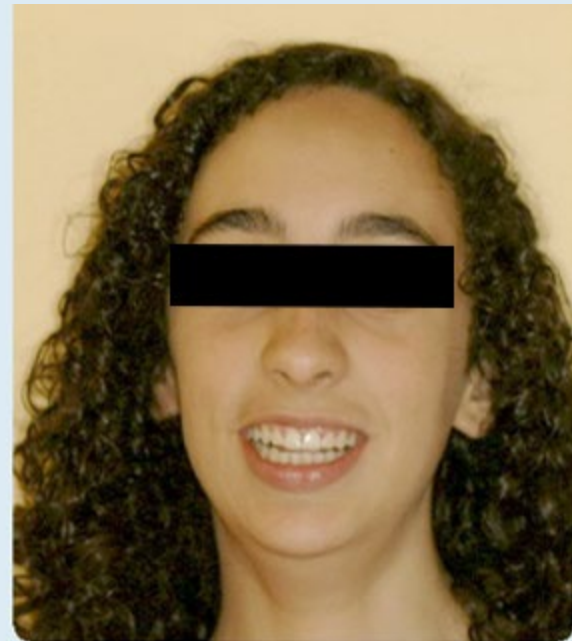

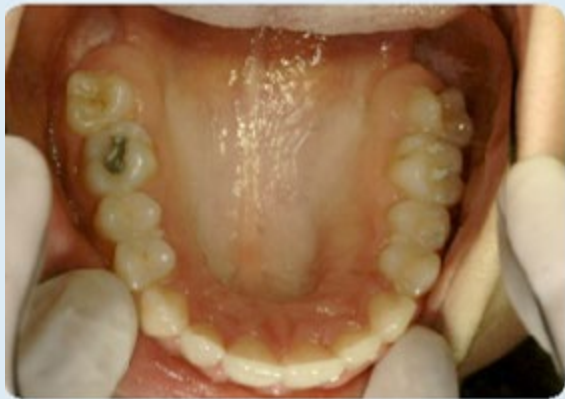

Deep-bite
2 years
after treatment

