



Ortopóvoa

Case of implants



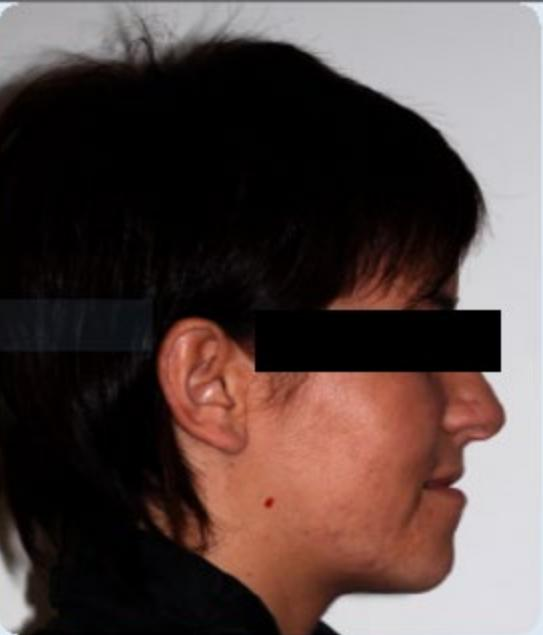

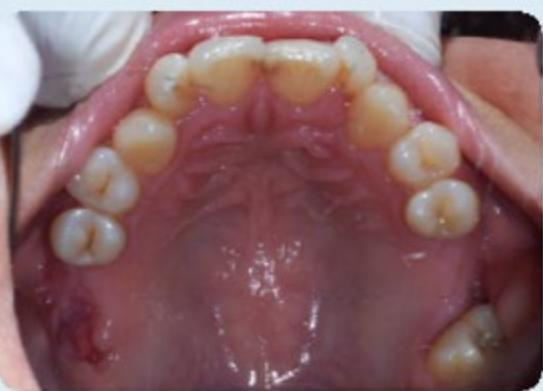

Interdisciplinary Case
Oral rehabilitation with
orthodontics to treat anterior
crossbite and placement of
implants to replace
missing teeth



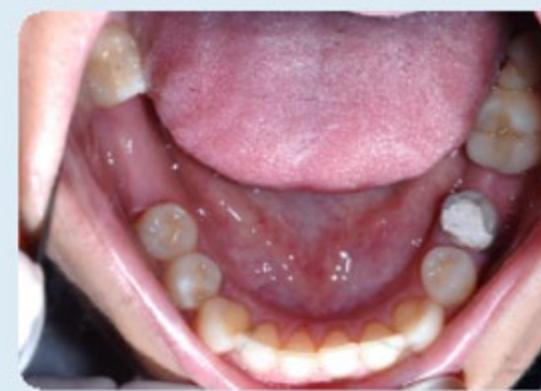

INITIAL



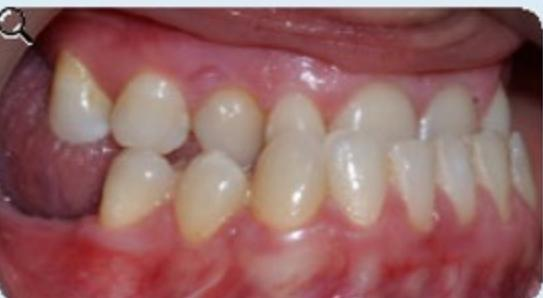

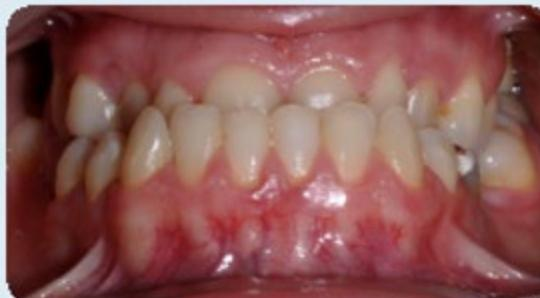

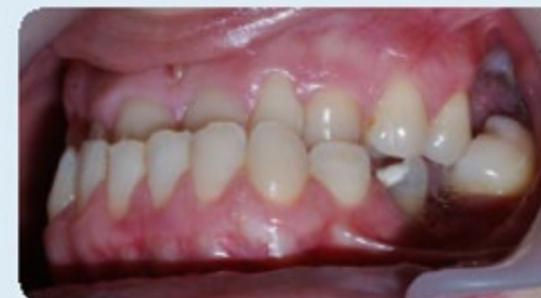

Panoramic x-ray
INITIAL





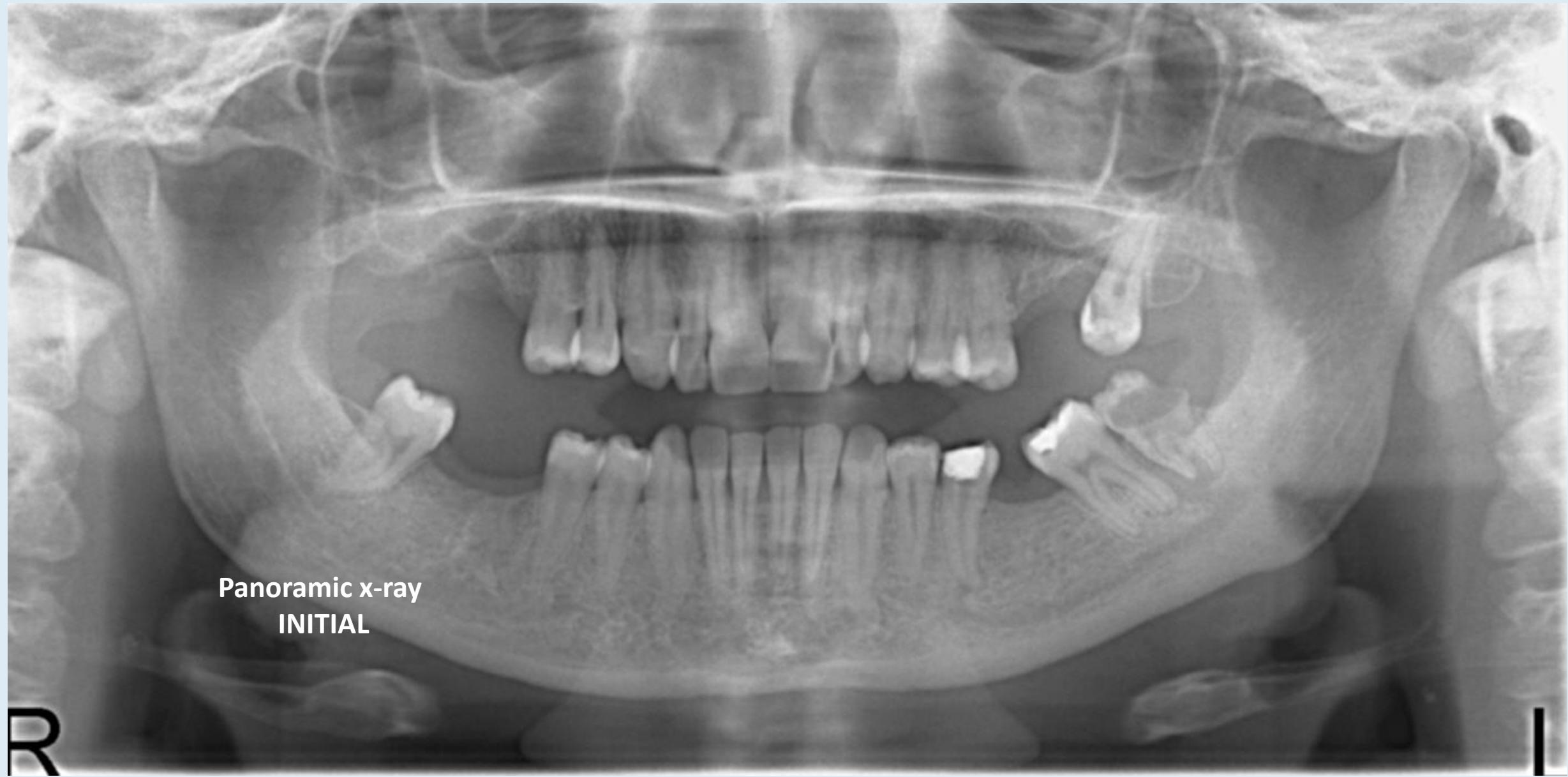

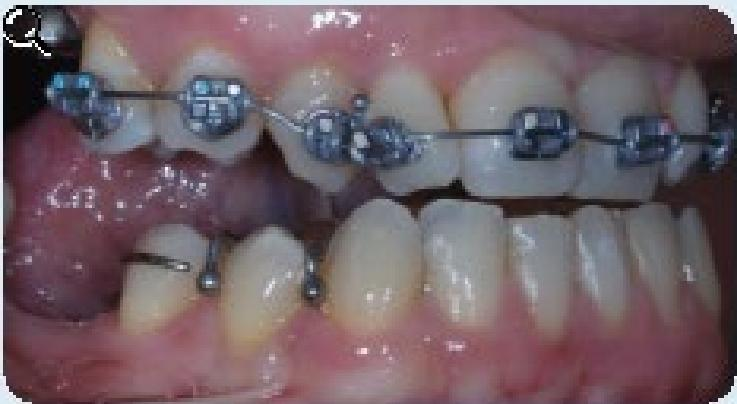

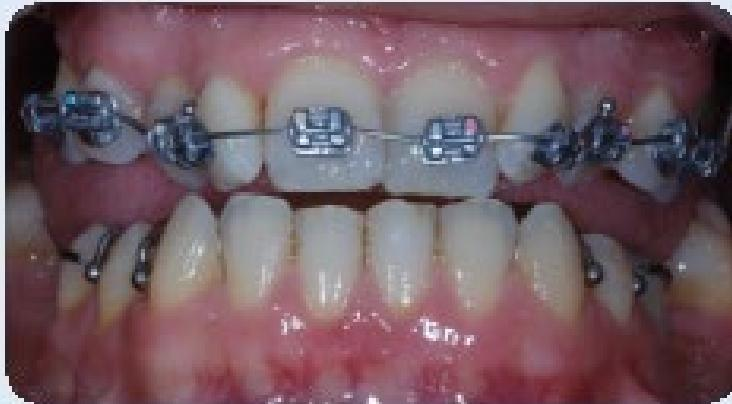

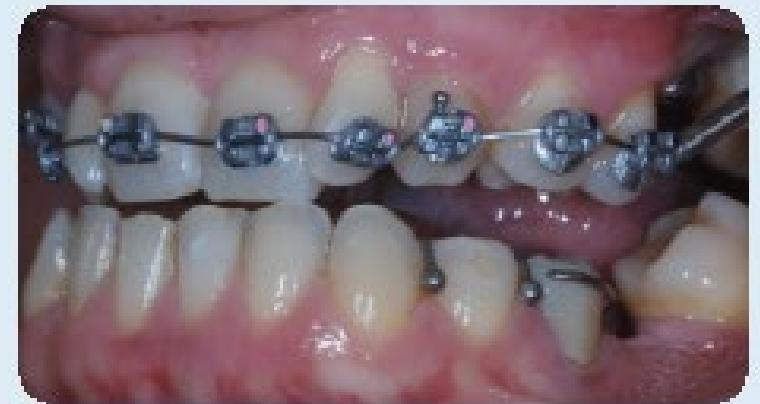

**Oral rehabilitation
interdisciplinary case
with orthodontics and implants**

PROGRESS 1





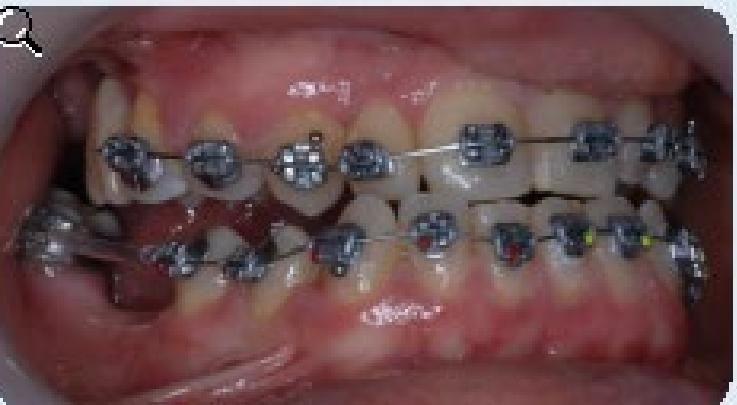

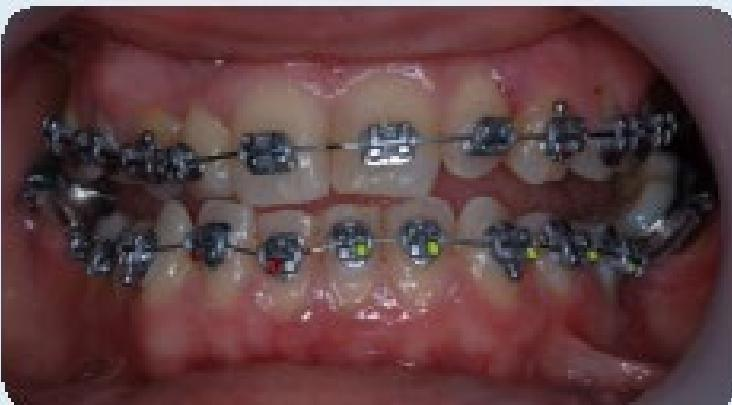

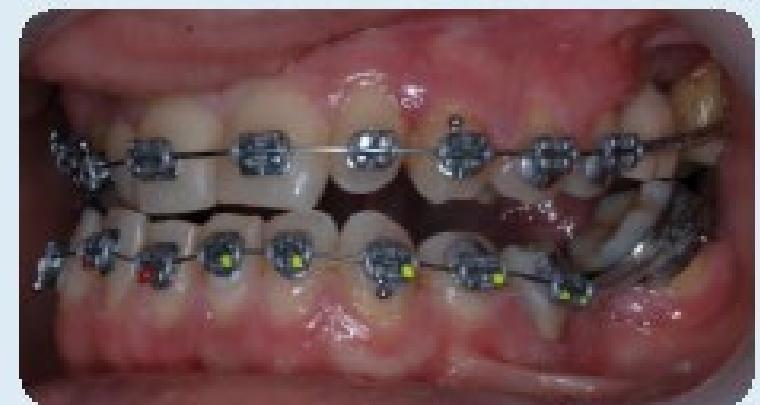

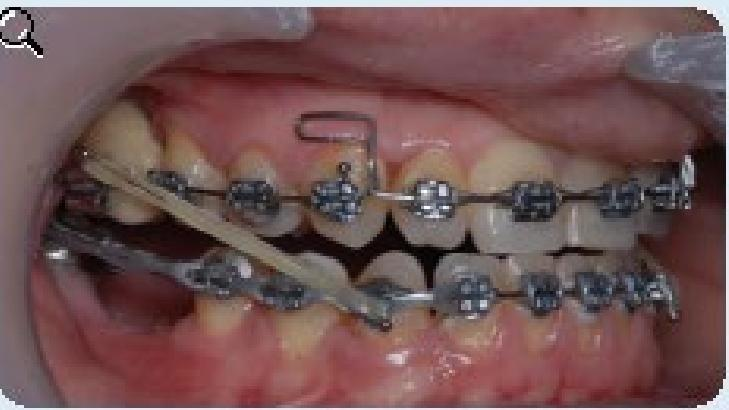

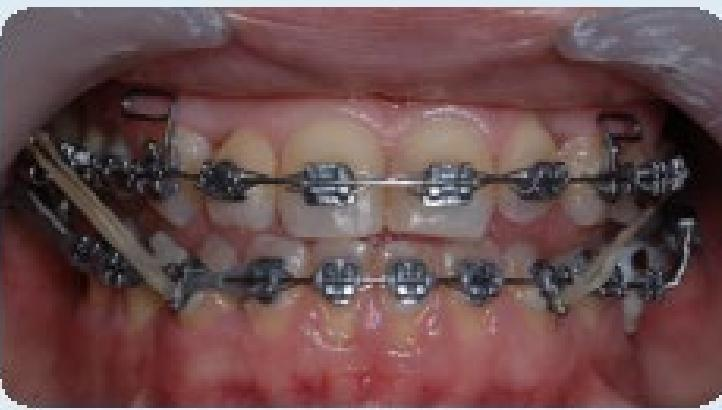

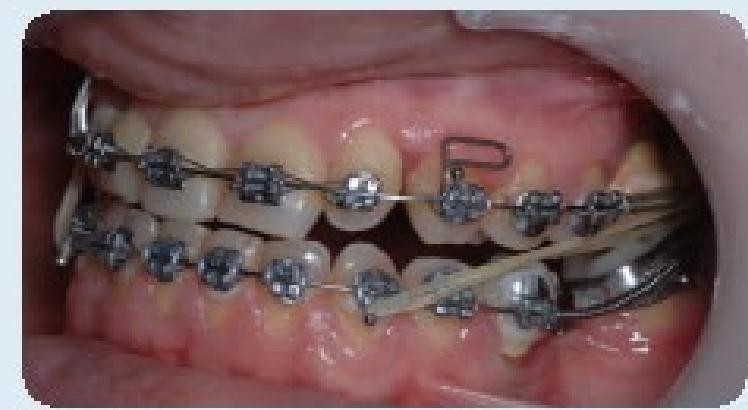

**Oral rehabilitation
interdisciplinary case
with orthodontics and implants**

PROGRESS 2



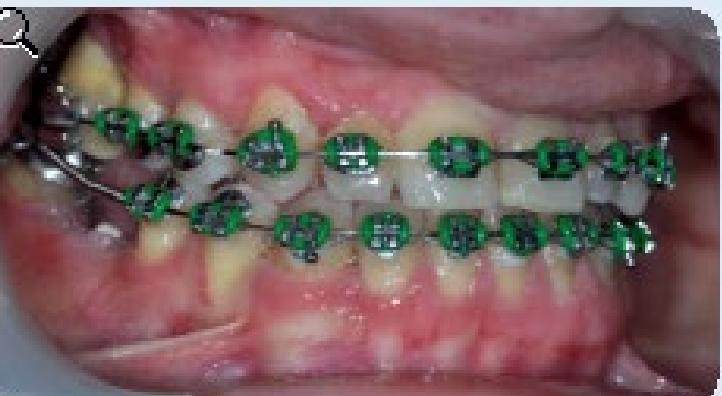

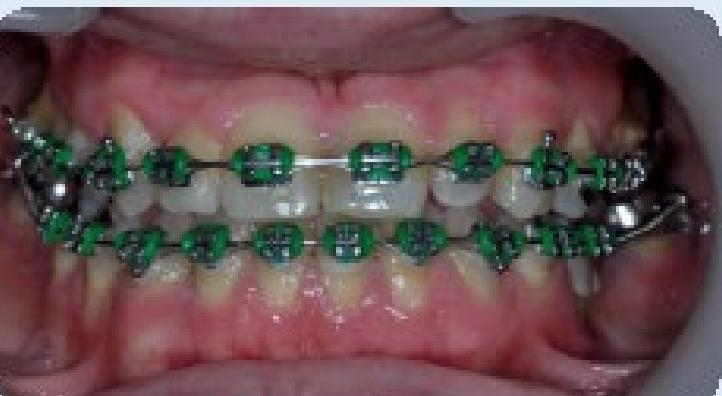

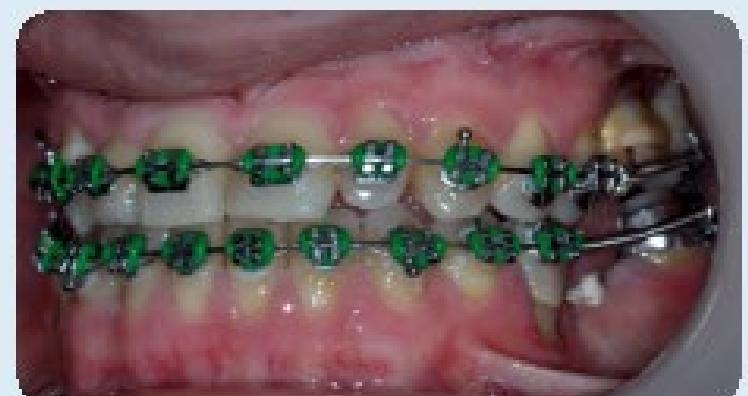

Final panoramic x-ray

R

L



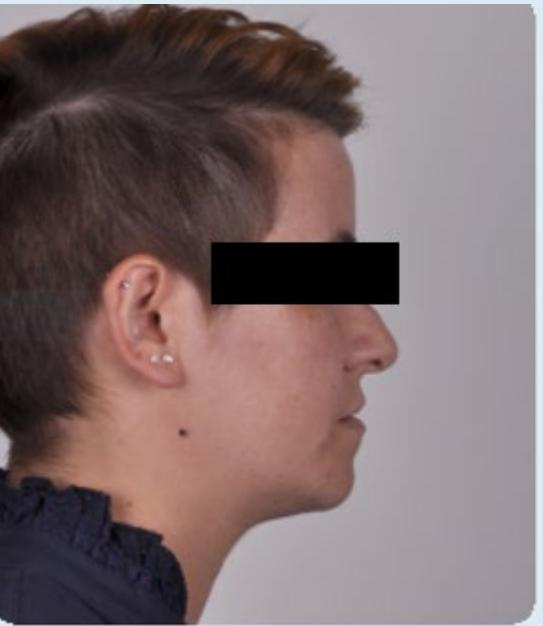

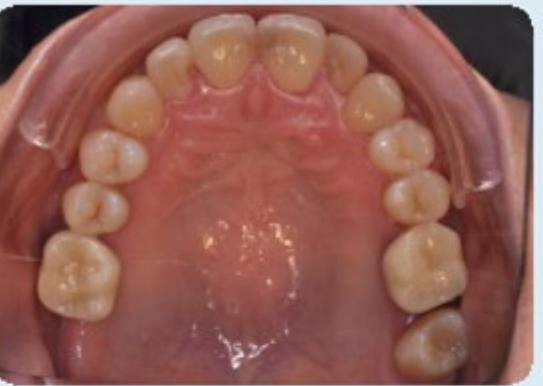

Interdisciplinary Case
Oral rehabilitation with
orthodontics to treat anterior
crossbite and placement of
implants to replace
missing teeth



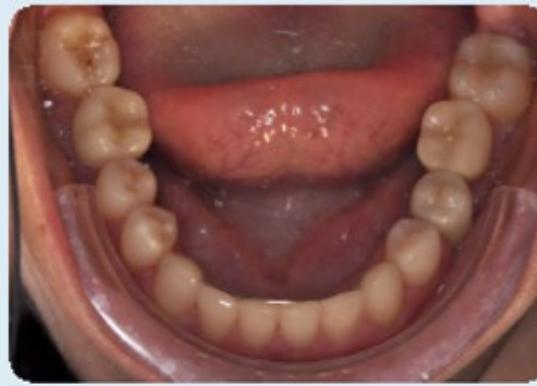

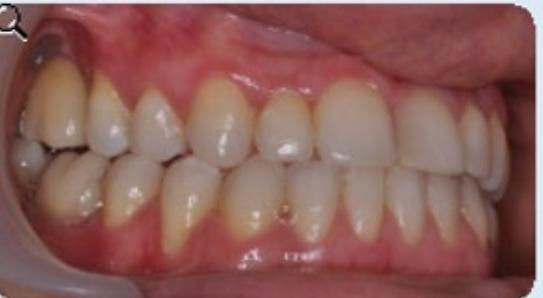

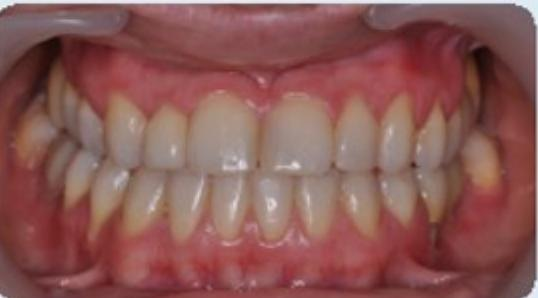

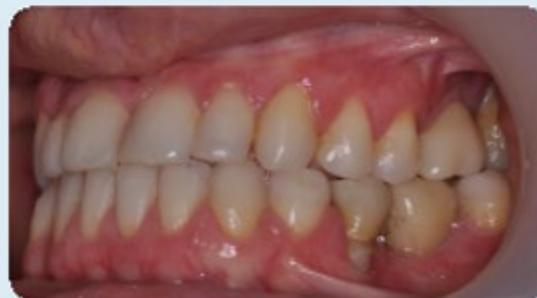

FINAL



3 years after treatment

