



Ortopόνοα

Case of open-bite



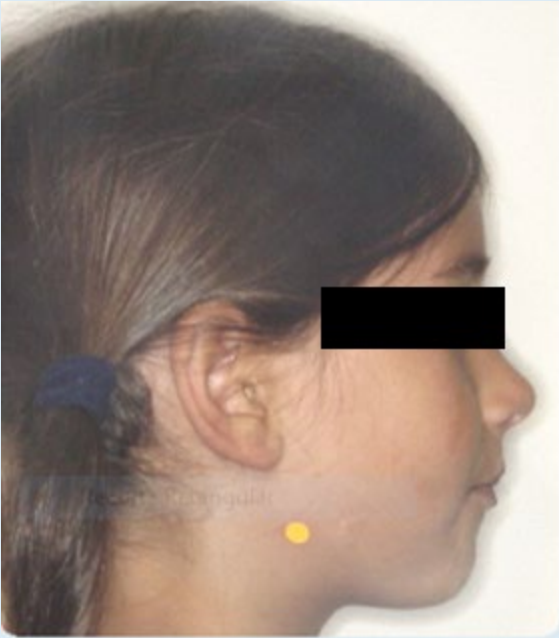

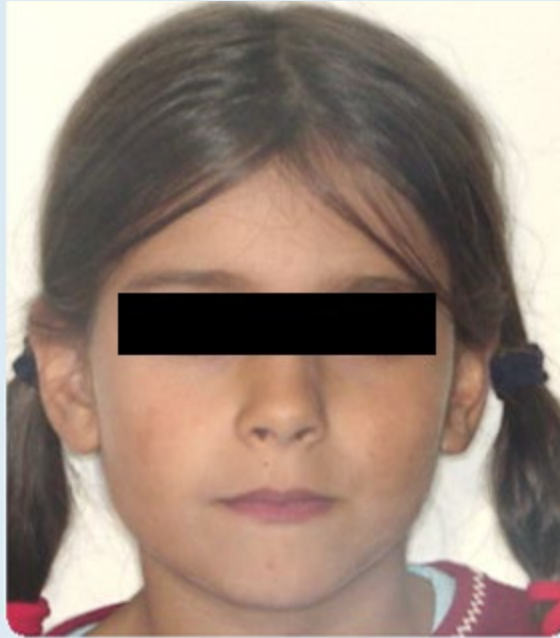

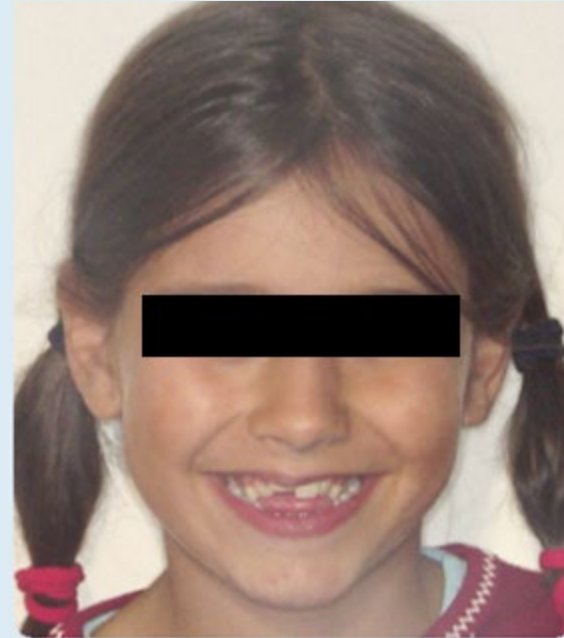

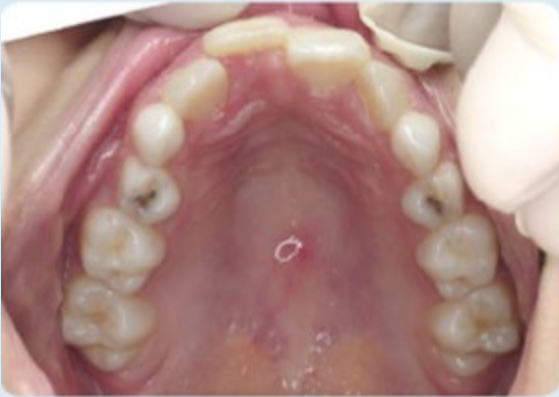

Open-bite

Initial



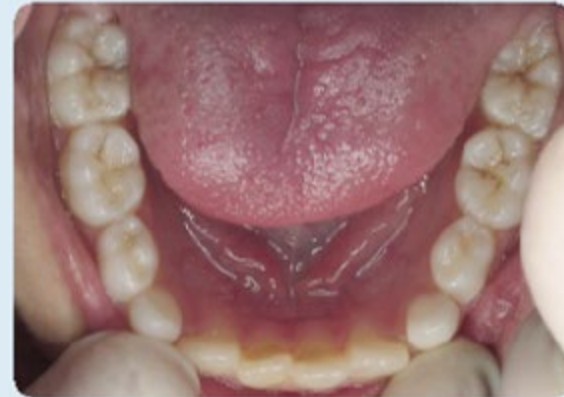

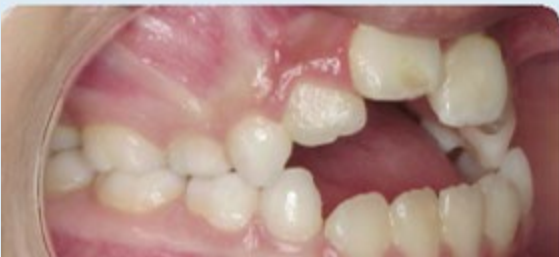

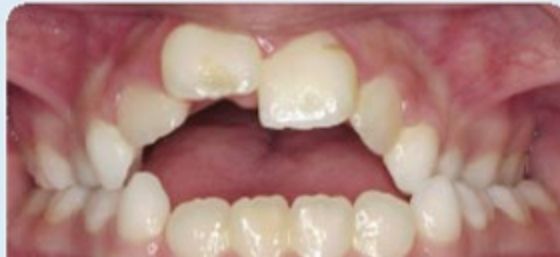

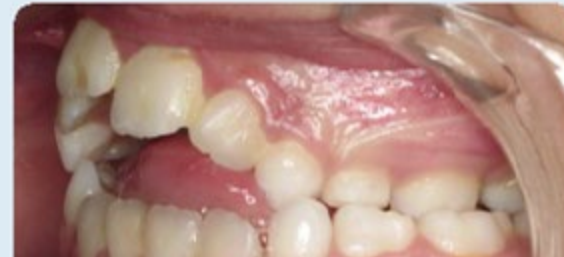

Open-bite

Progress





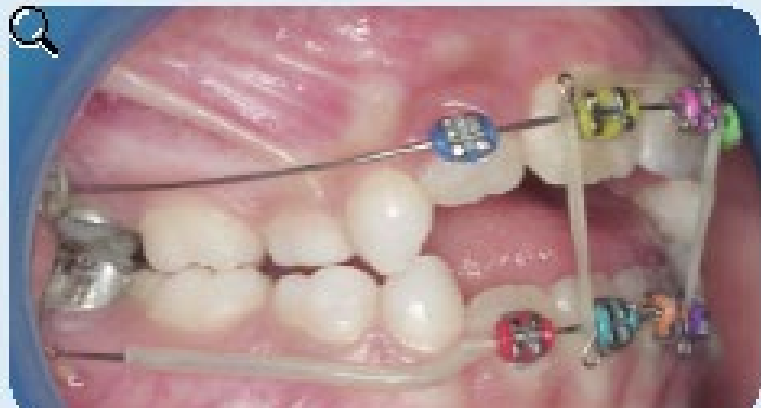

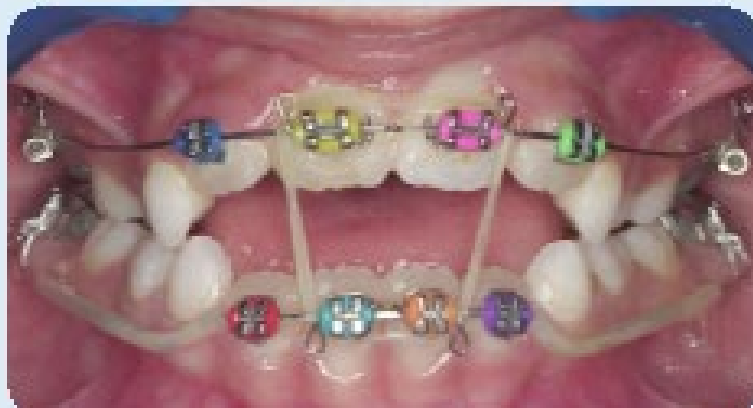

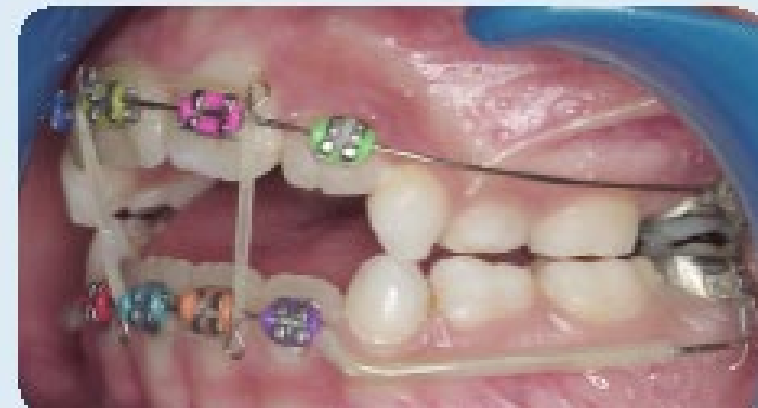

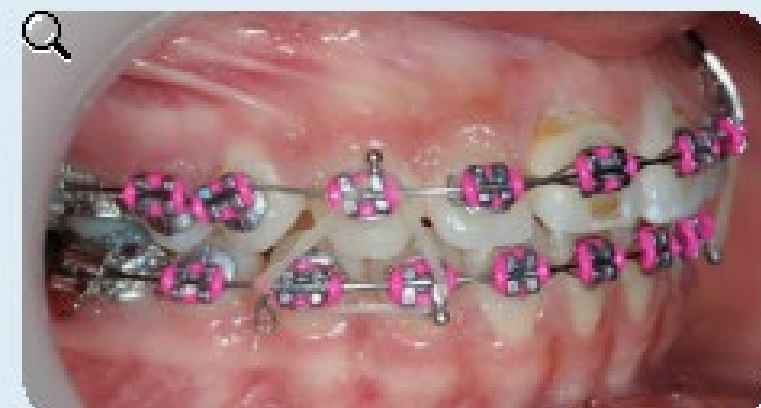

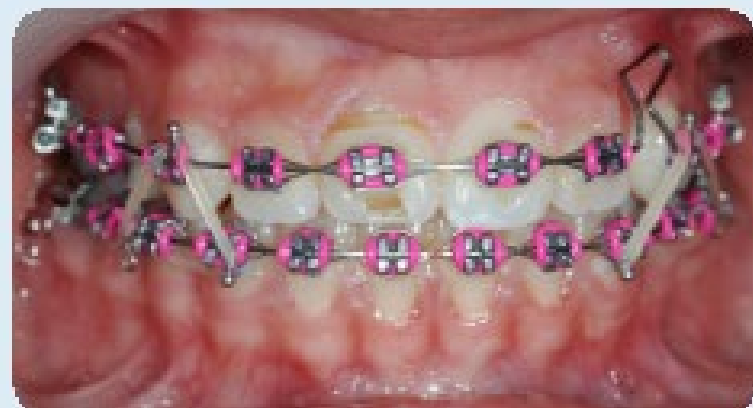

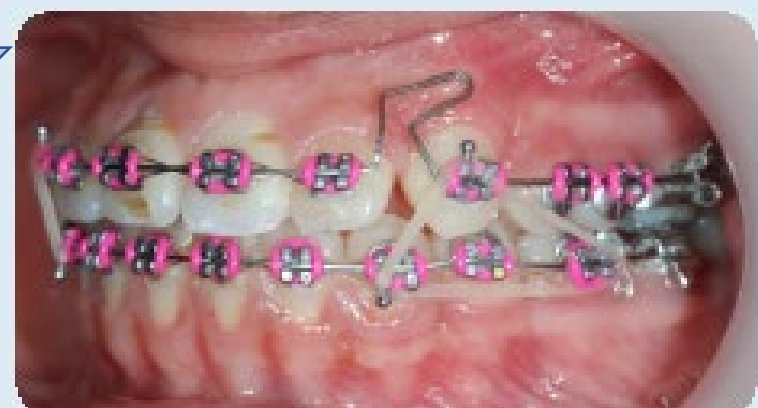

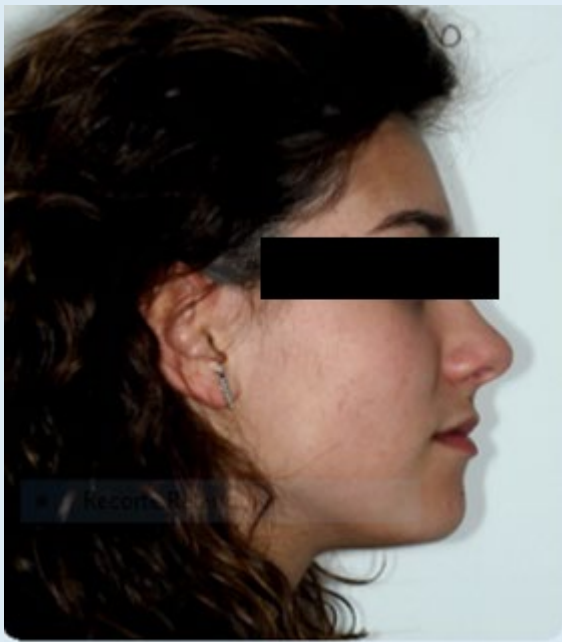

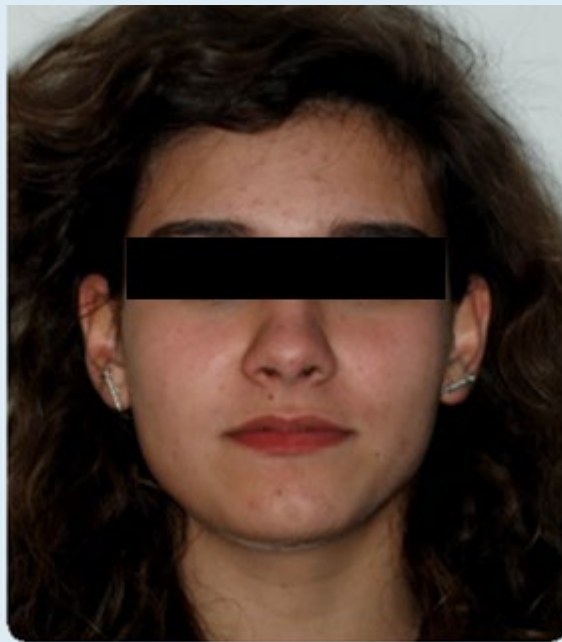

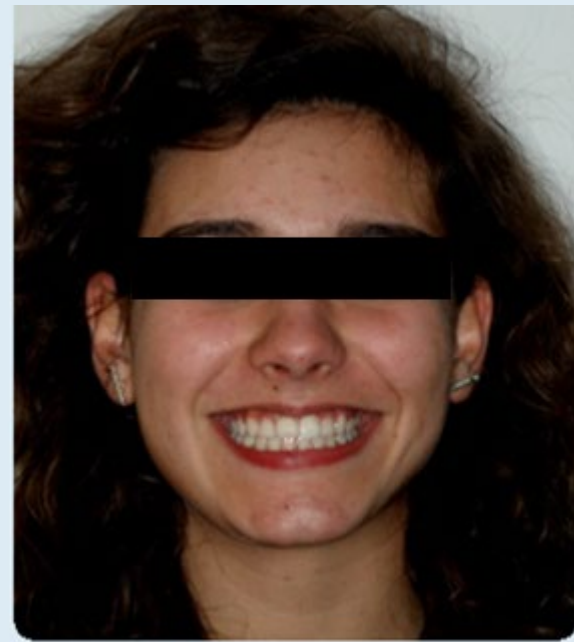

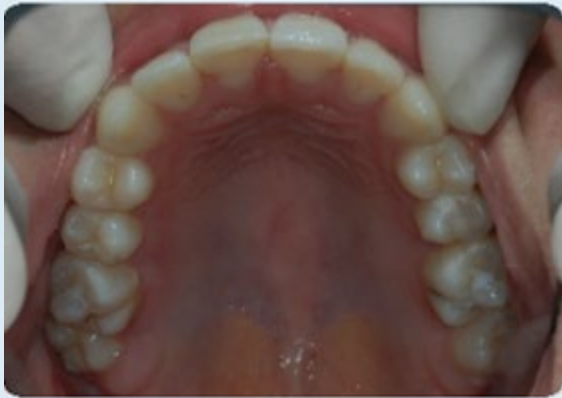

Open-bite



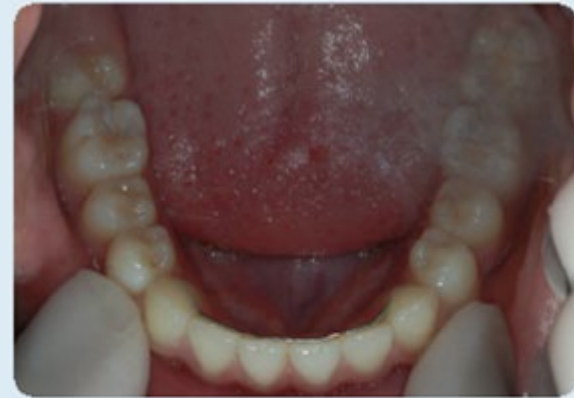

Final







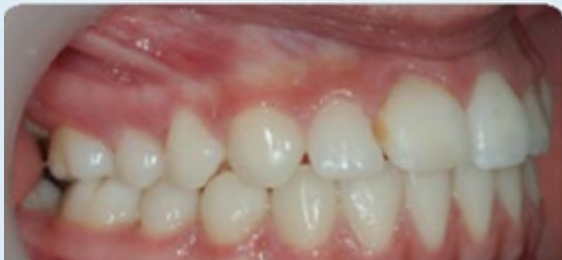

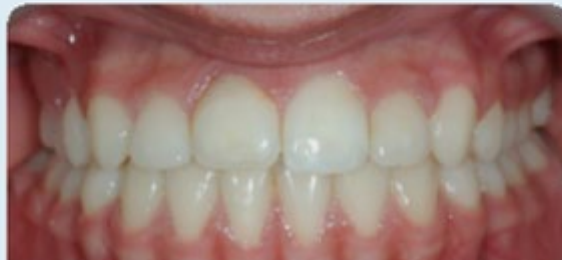

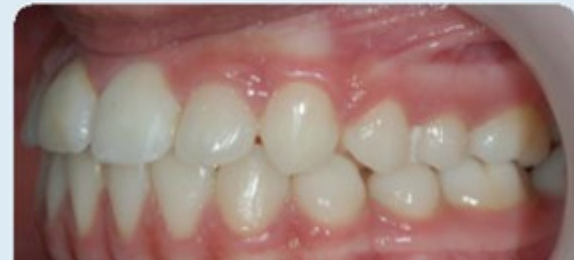

Open-bite

2 years after treatment

