



Ortopóvoa

Case of
periodontal disease



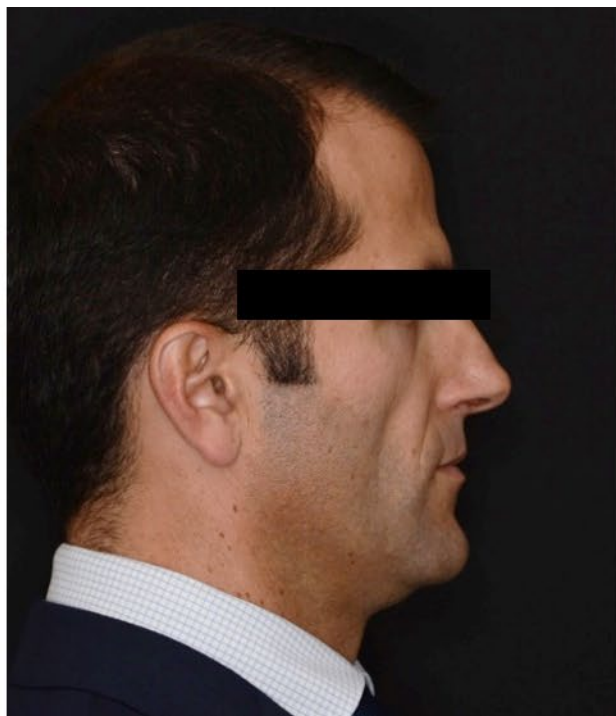

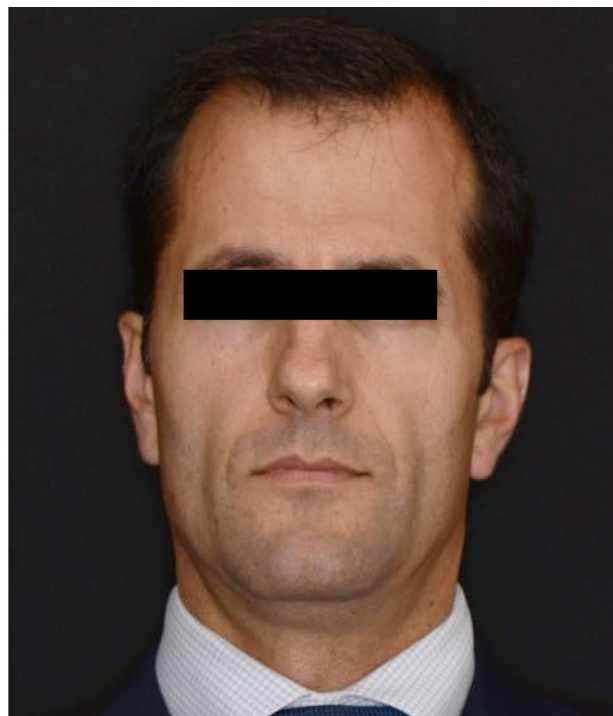

INITIAL CLINICAL SITUATION

EXTRA-ORAL



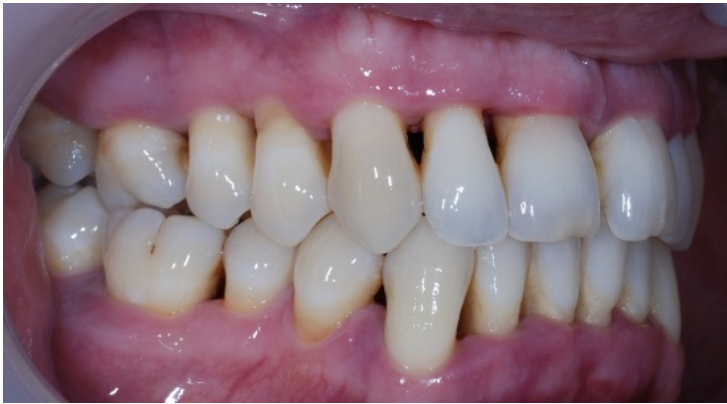

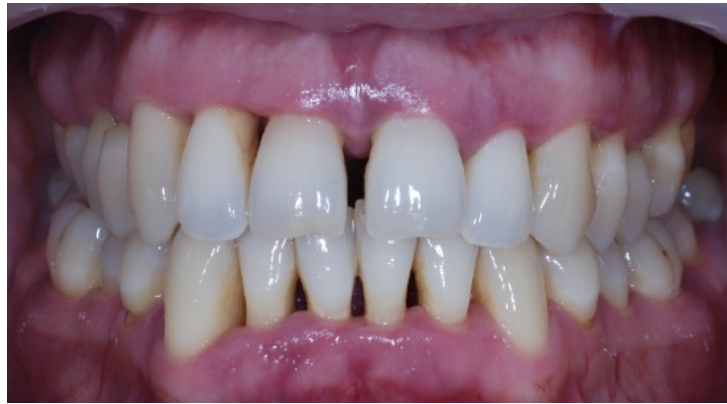

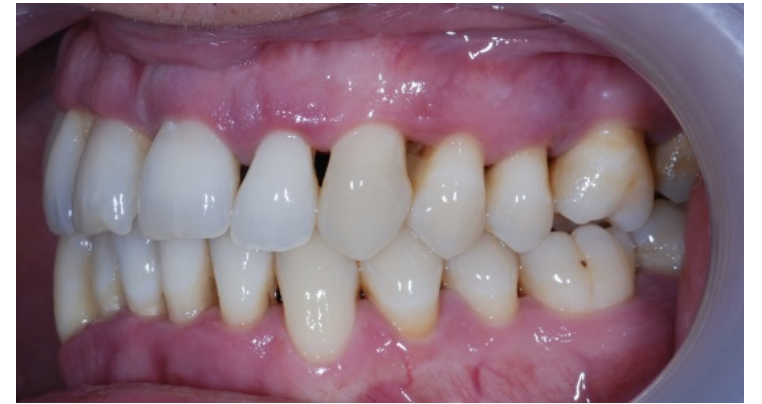

INITIAL CLINICAL SITUATION

INTRA-ORAL

Gingival color change, marginal edema, gingival bleeding while touching, gingival recessions



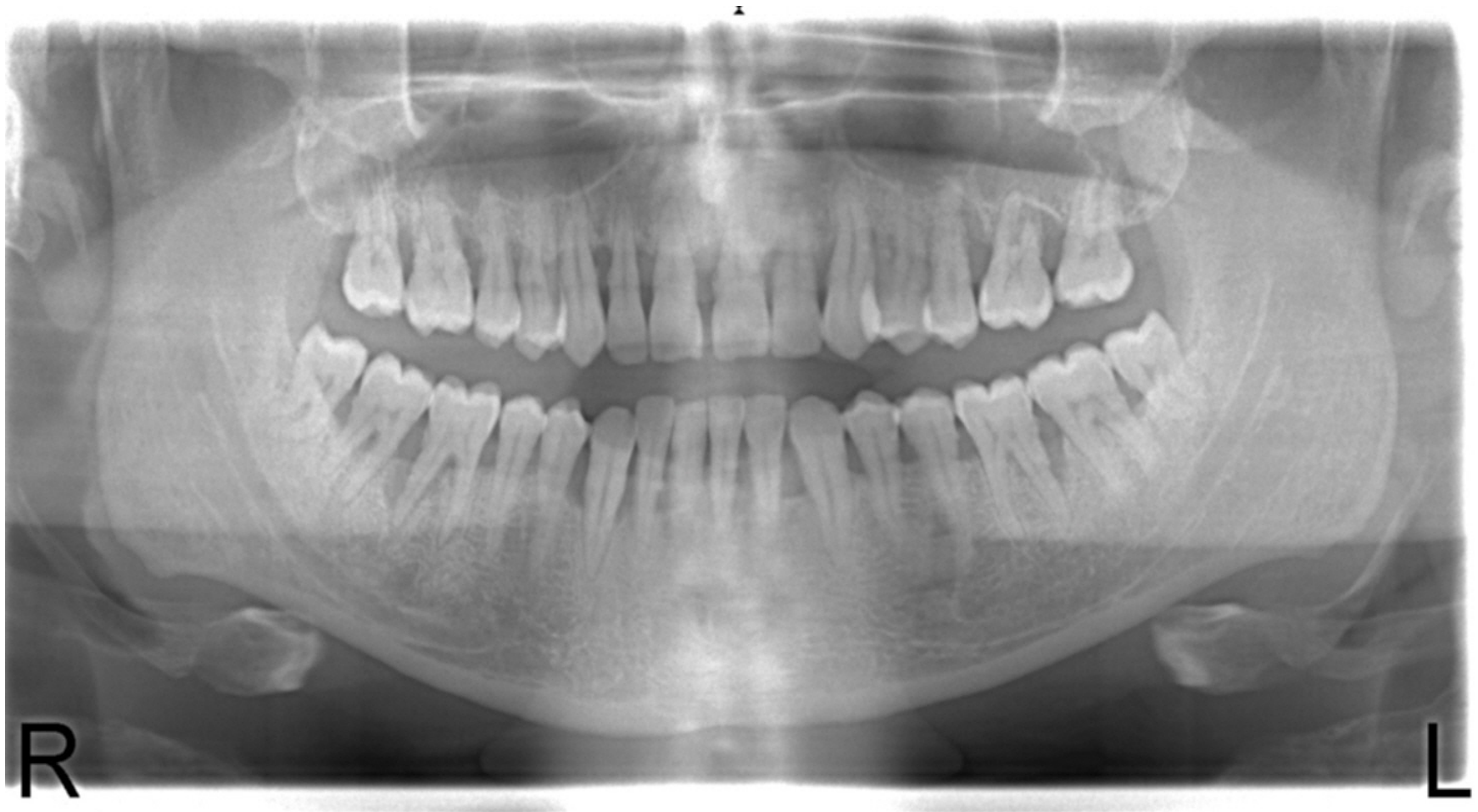

Initial panoramic x-ray with overall bone loss



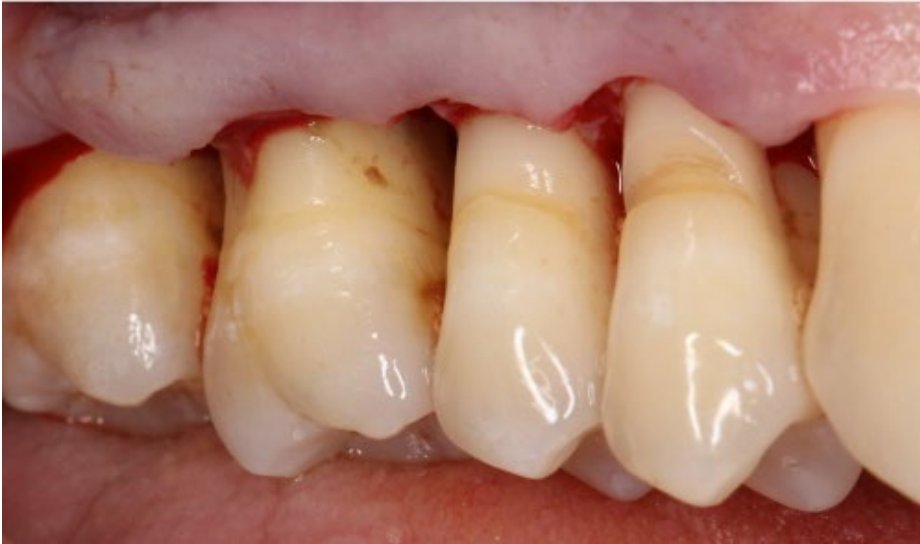

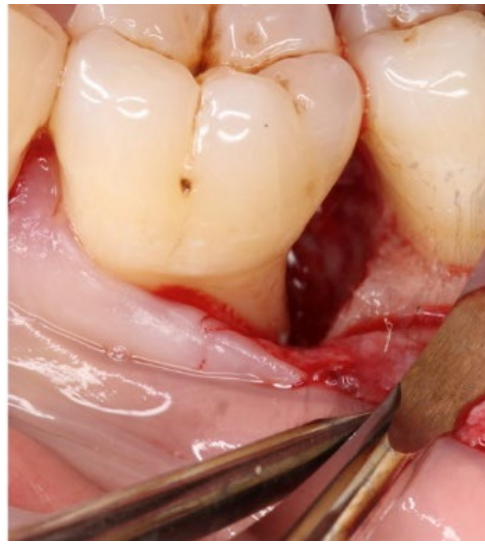

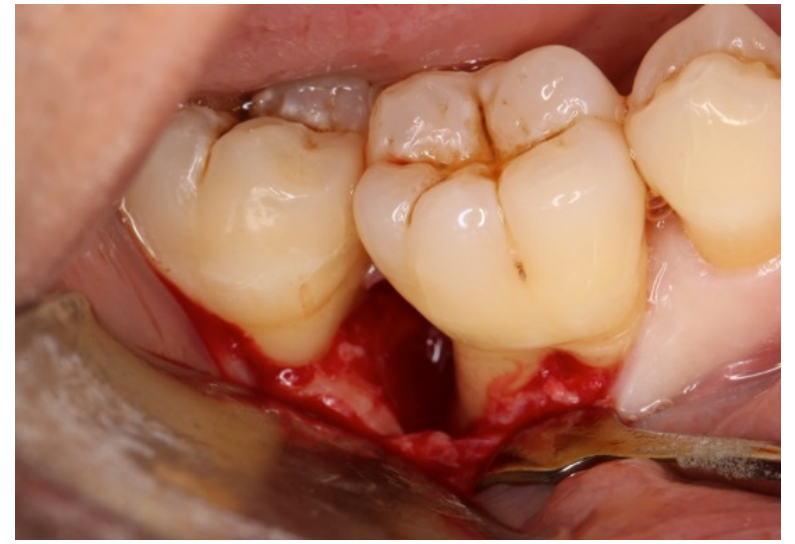

PERIODONTAL SURGICAL TREATMENT



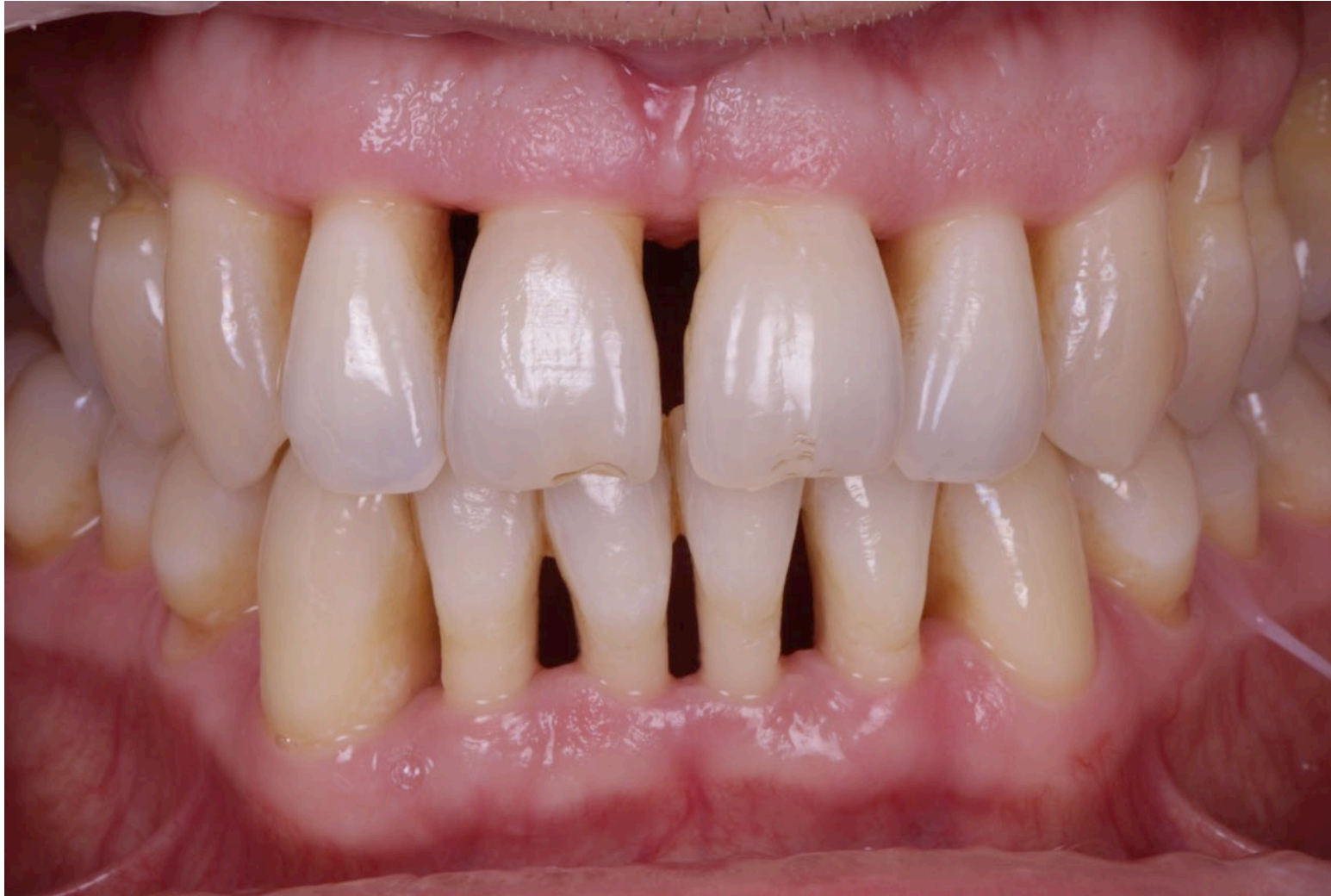

PERIODONTAL SUPPORT TREATMENT

Absence of inflammatory signs, periodontal health



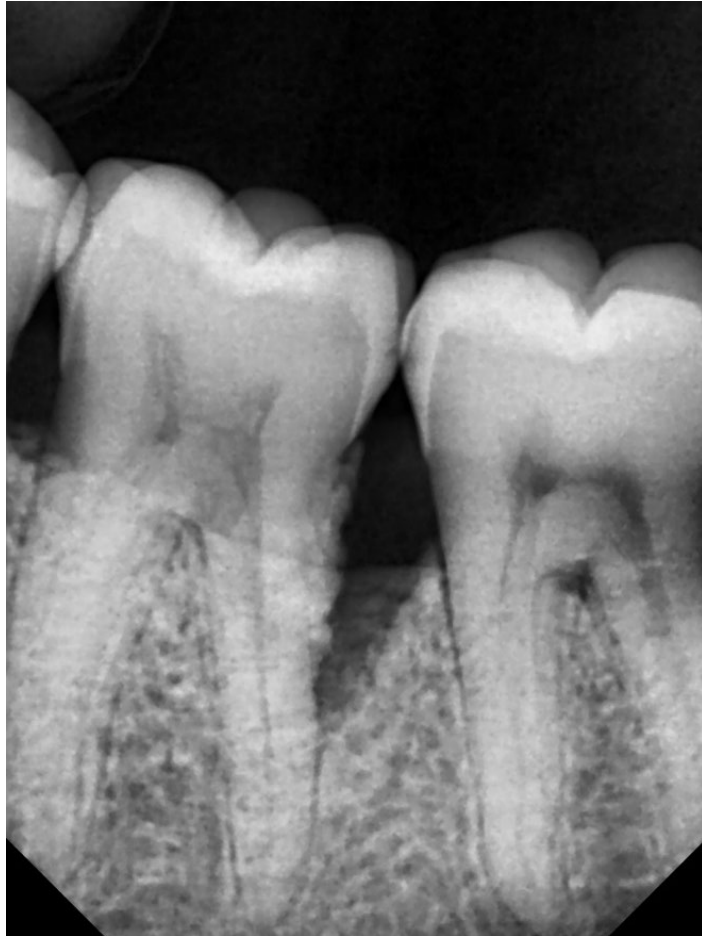

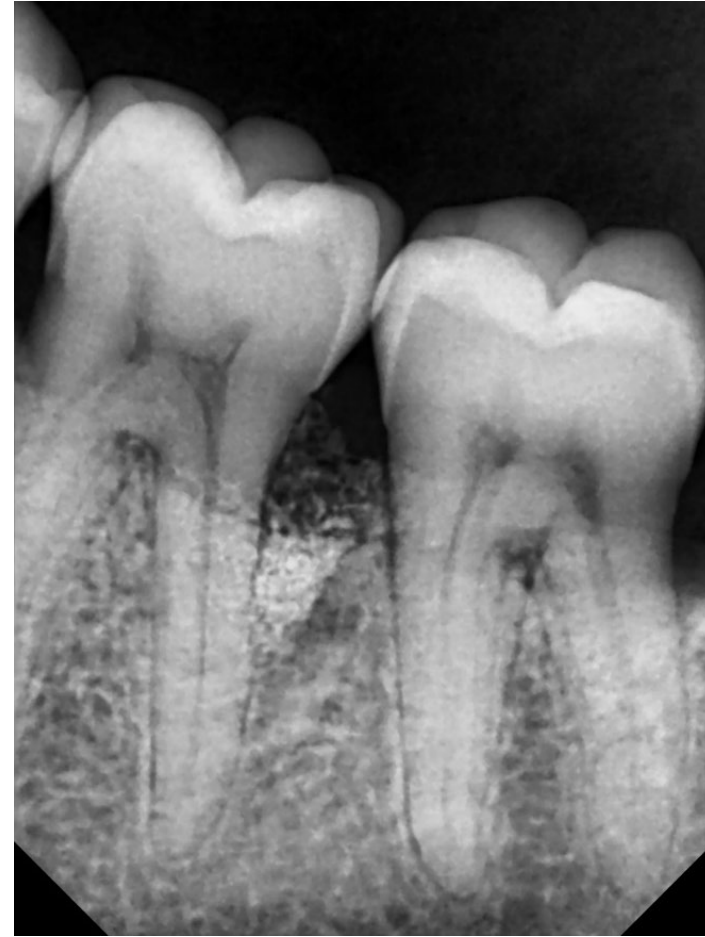

PERIODONTAL REGENERATION

Recovery of lost periodontal support



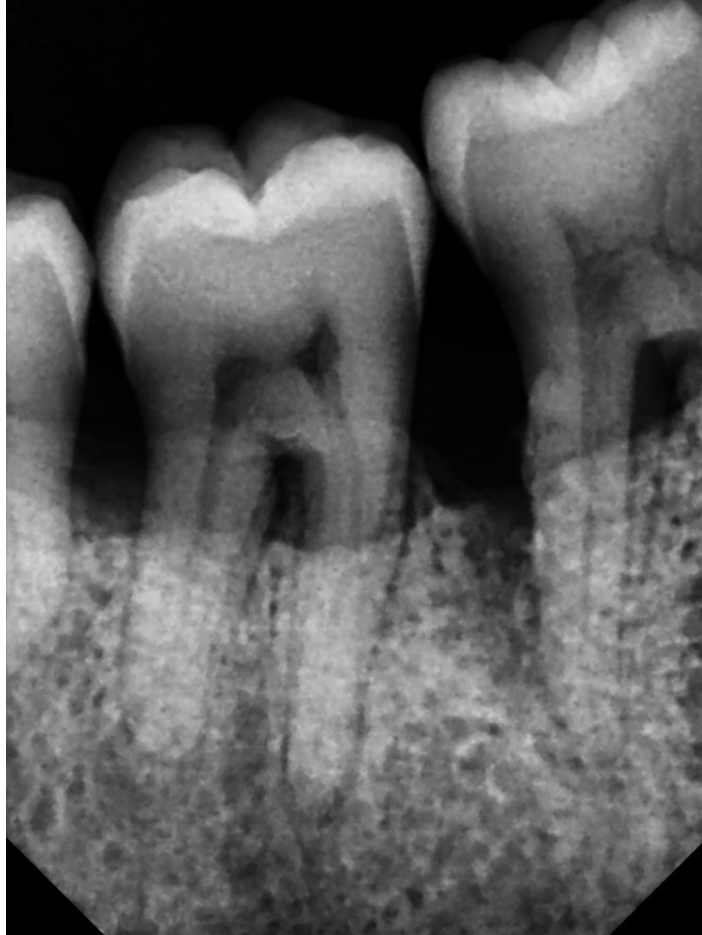

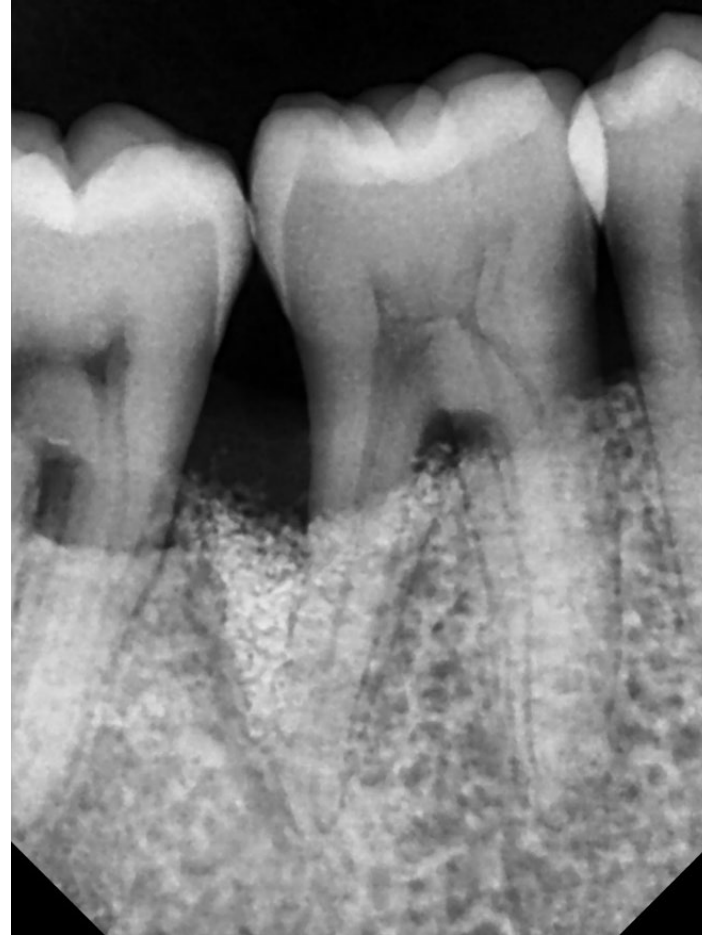

PERIODONTAL REGENERATION

Recovery of lost periodontal support



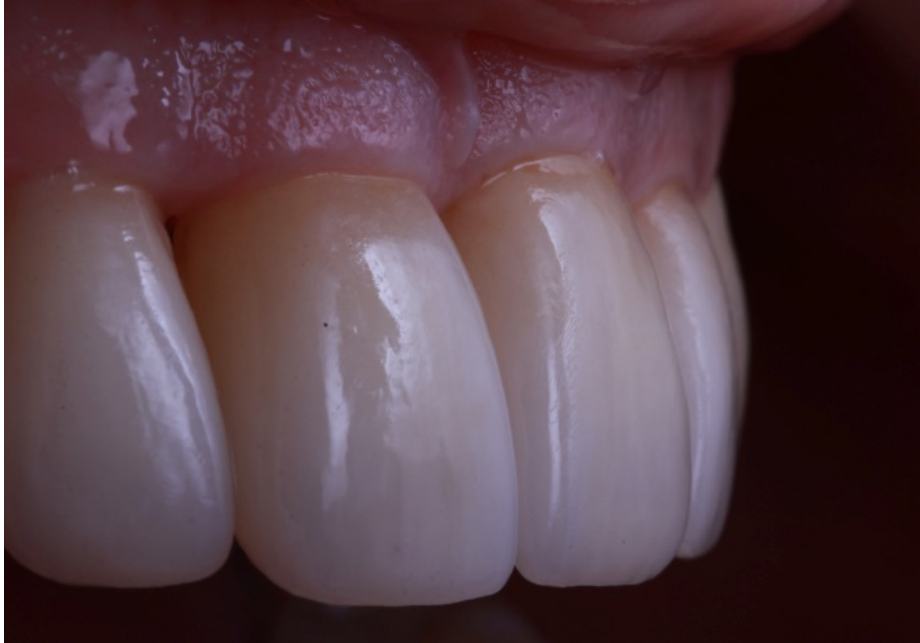

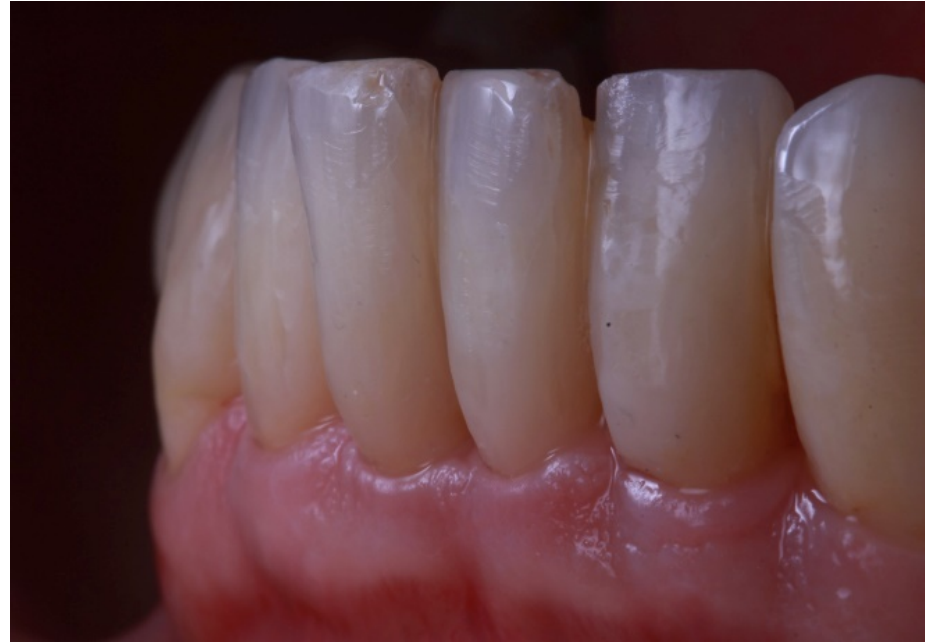

AESTHETIC REHABILITATION

Maxilla and mandible



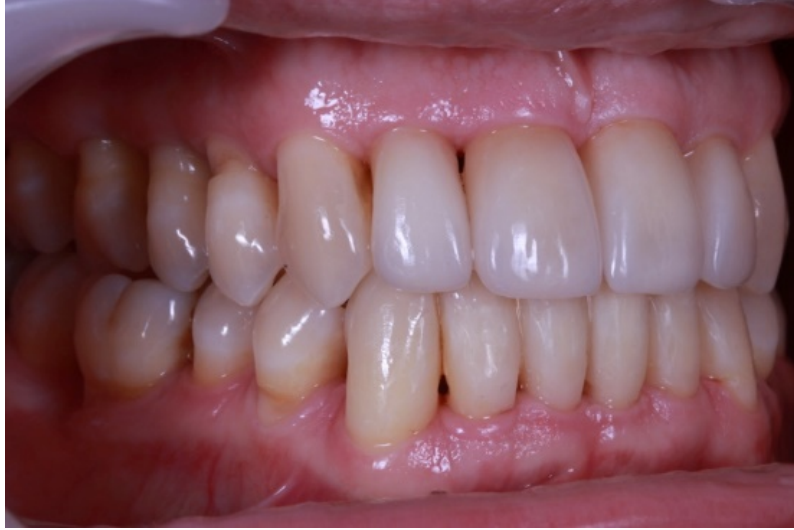

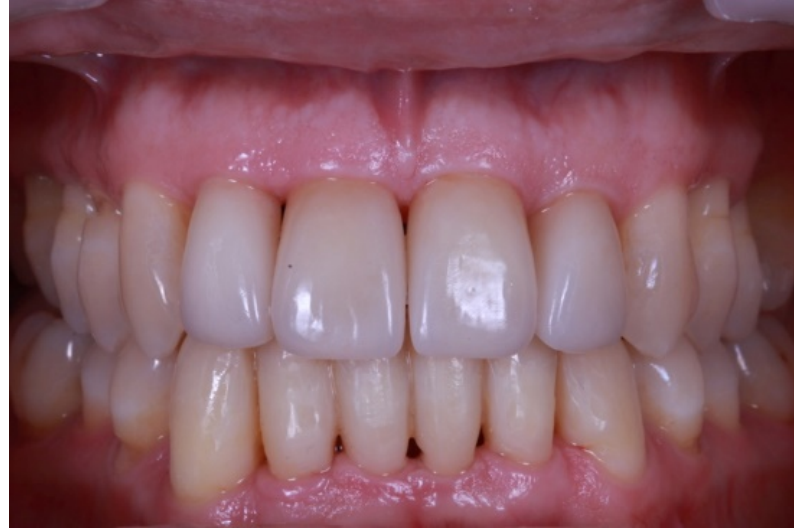

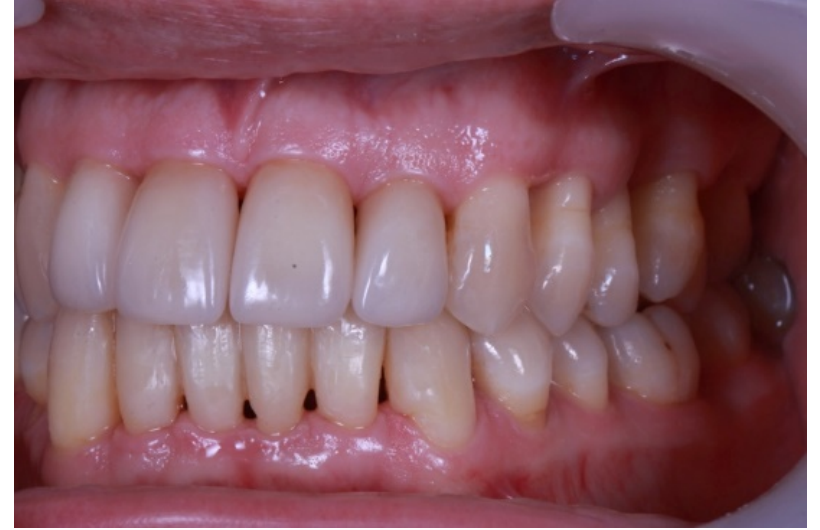

FINAL CLINICAL SITUATION

INTRA-ORAL



FINAL CLINICAL SITUATION

EXTRA-ORAL