



Ortopóvoa

Case of posterior crossbite



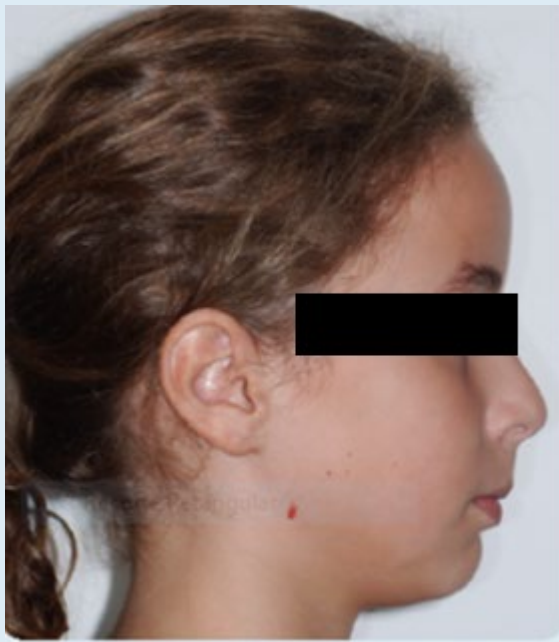

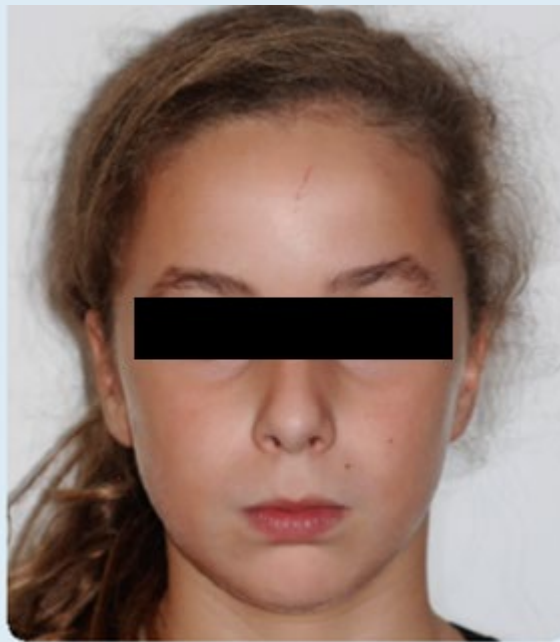

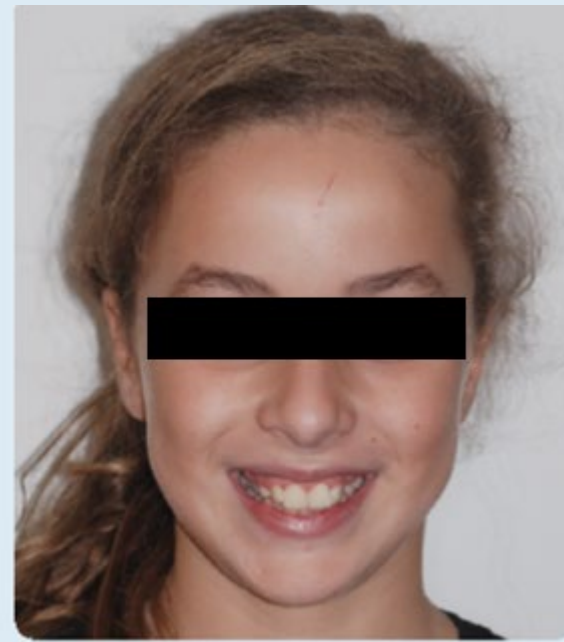

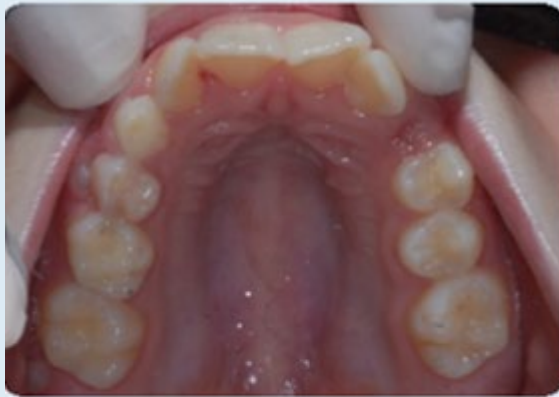

Posterior crossbite

Initial



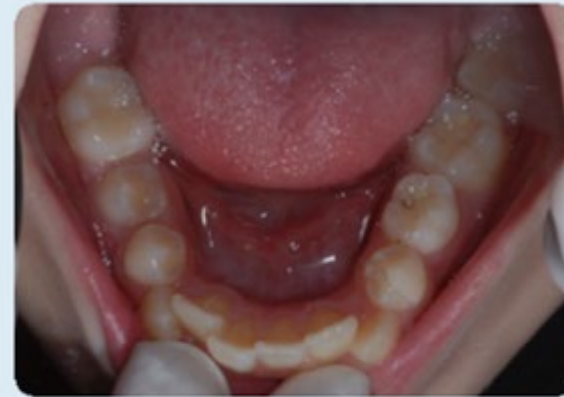

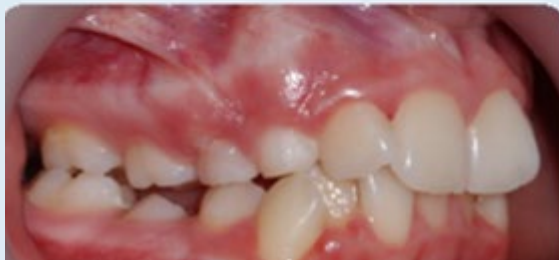

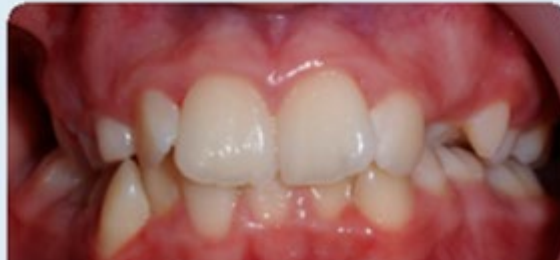

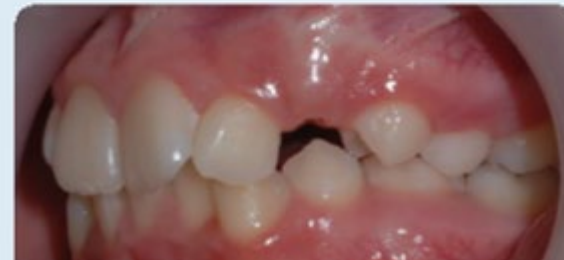

Posterior crossbite

Progress





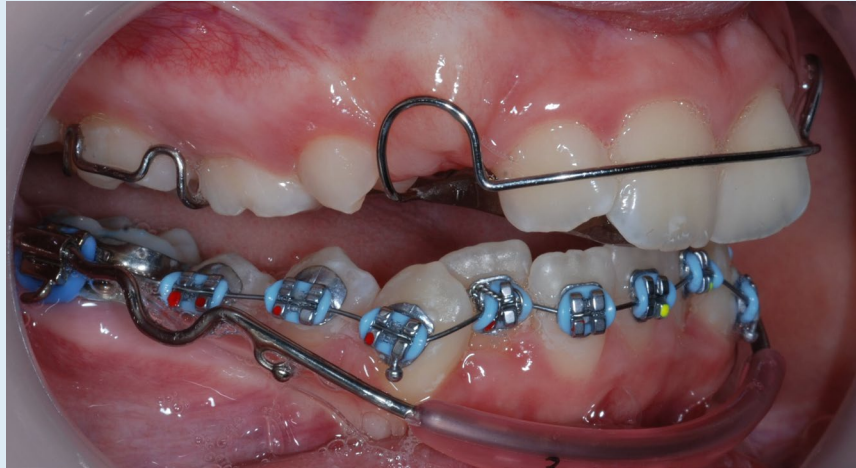

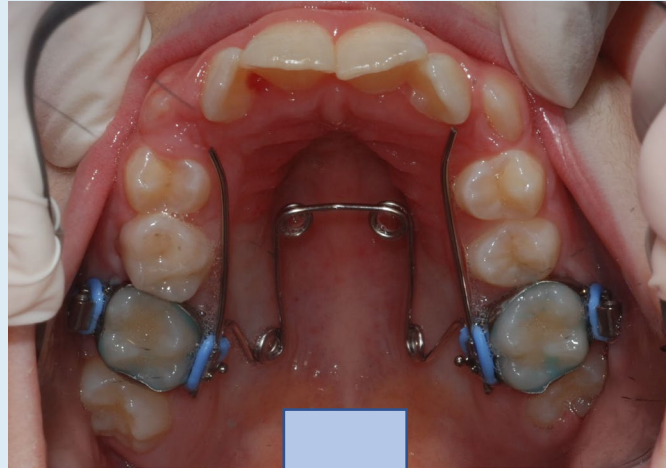

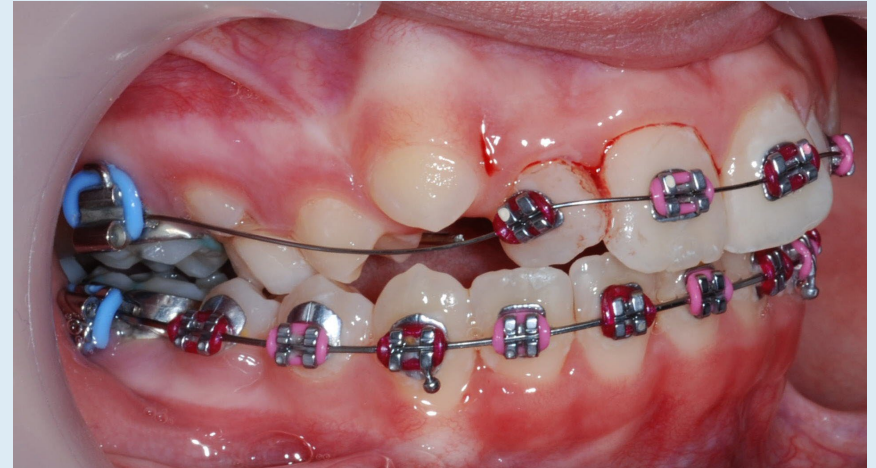

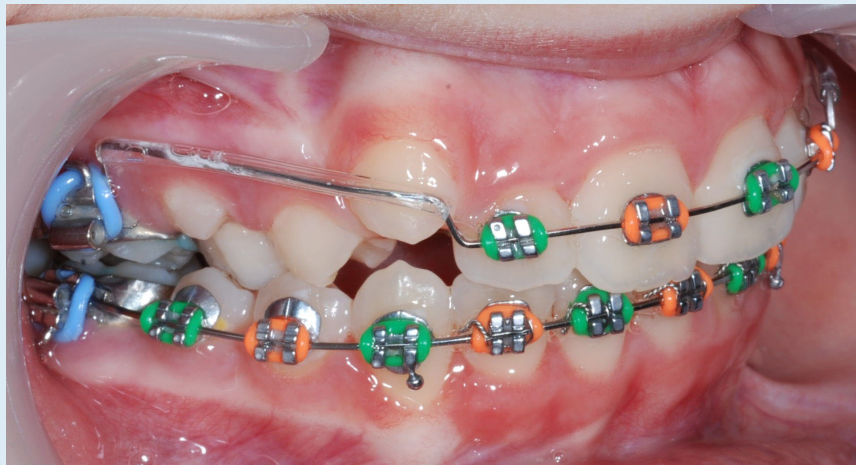

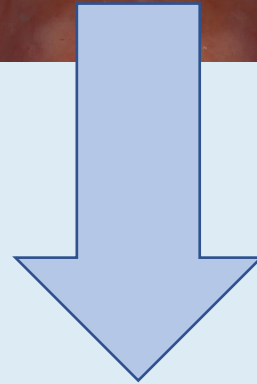

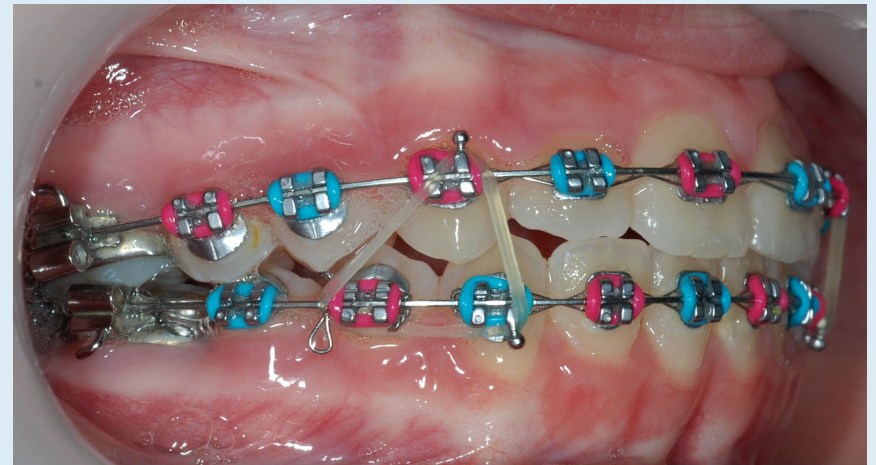

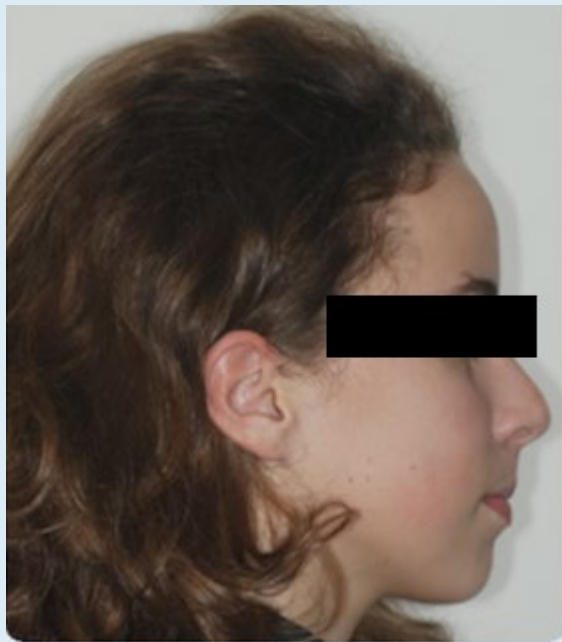

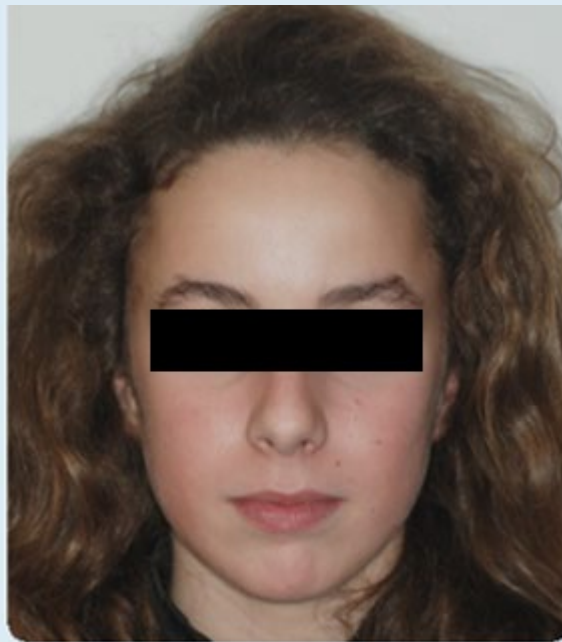

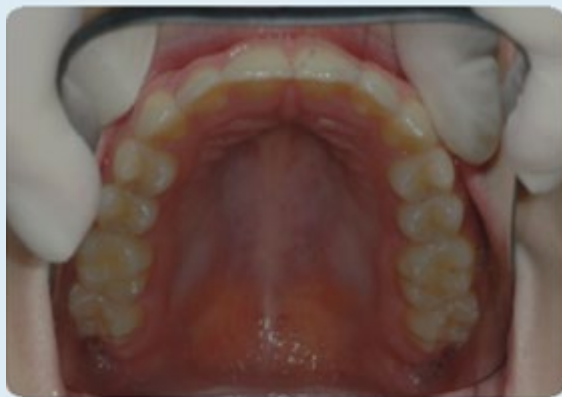

Posterior crossbite

Final





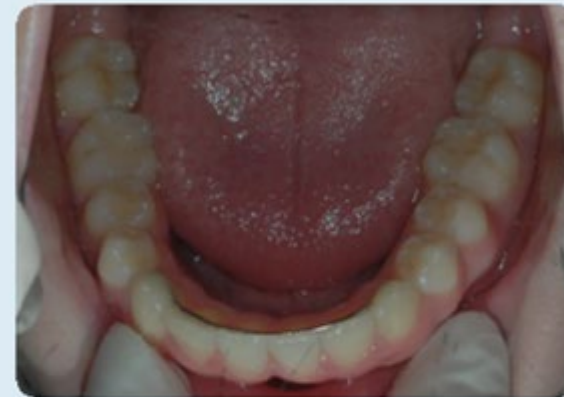

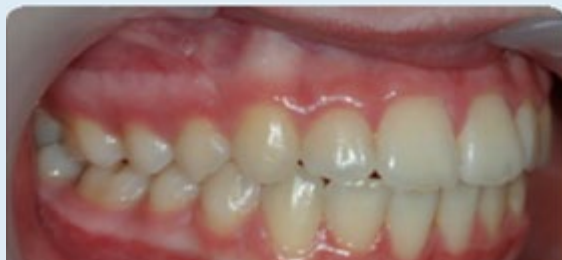

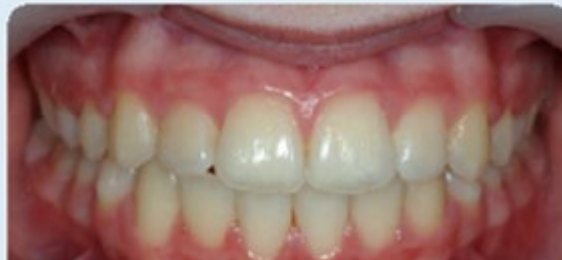

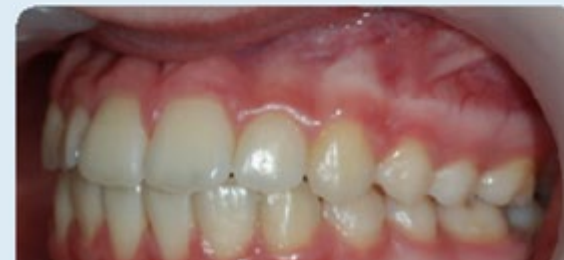

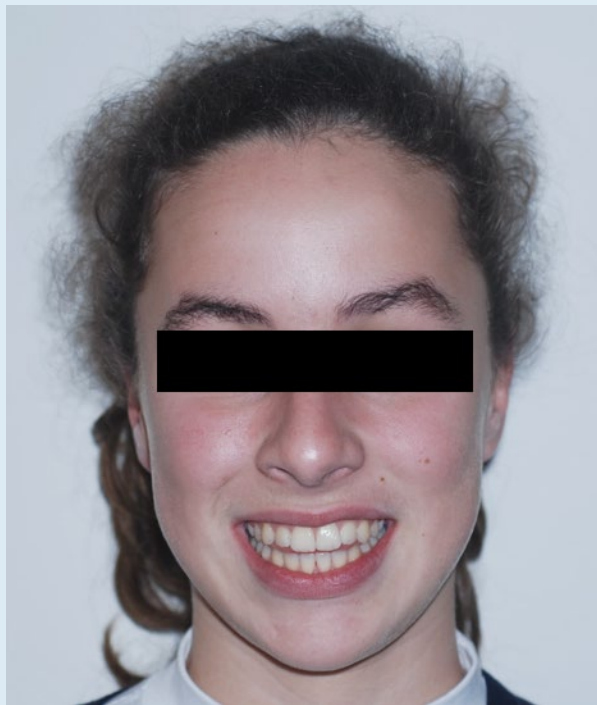

Posterior crossbite

2 years after treatment

