



Ortopóvoa

Class I non extraction case



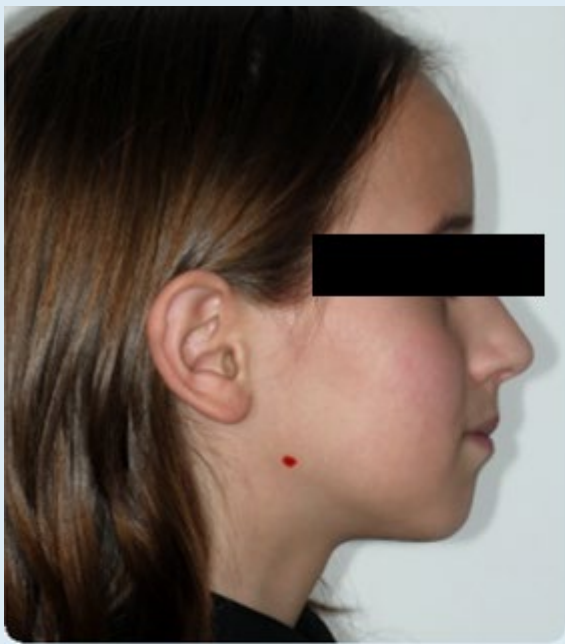

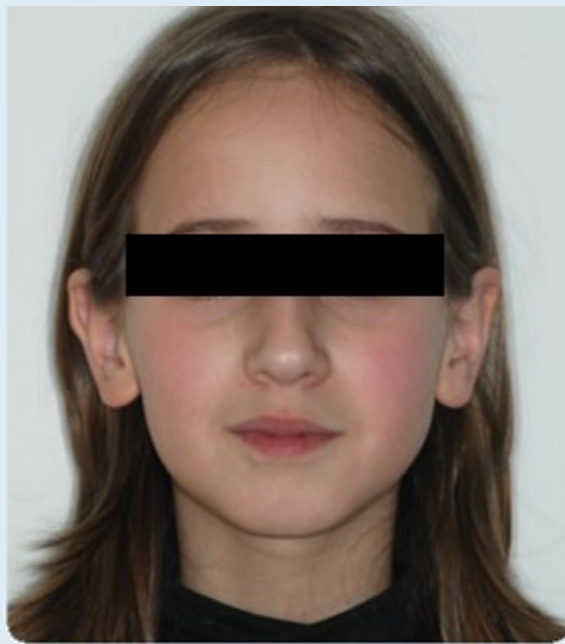

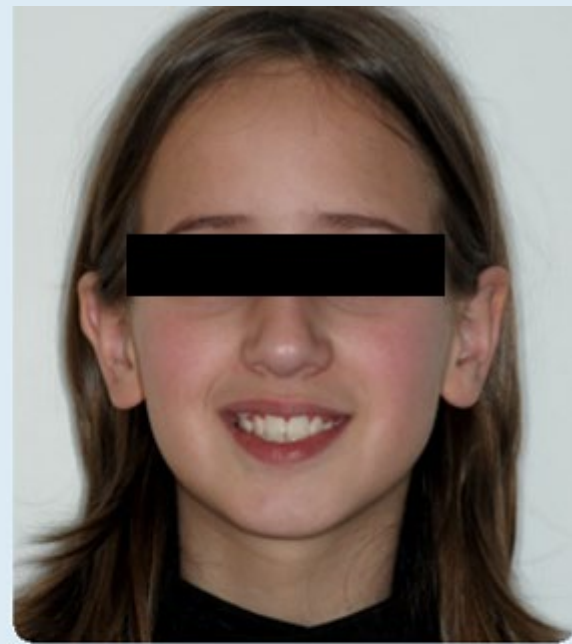

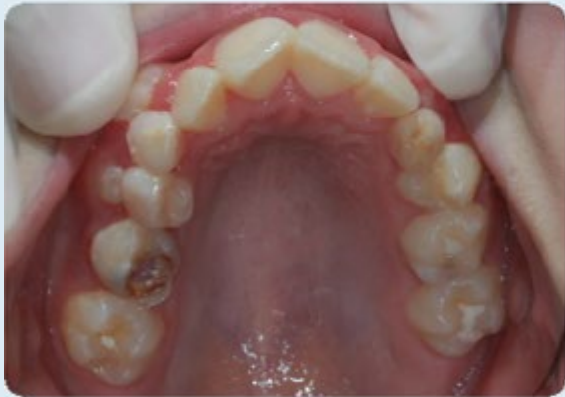

**Dental crowding case
treated without extractions**

Initial



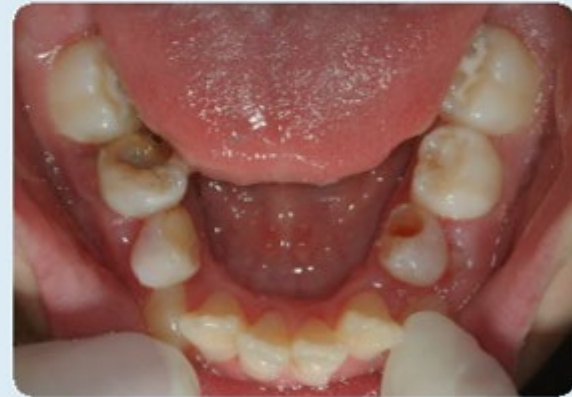

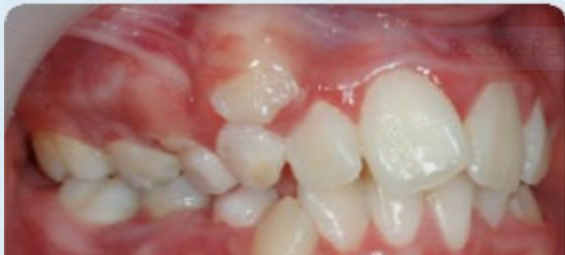

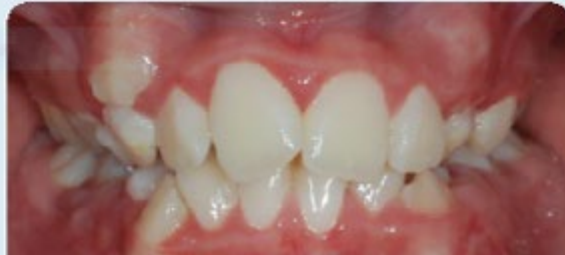

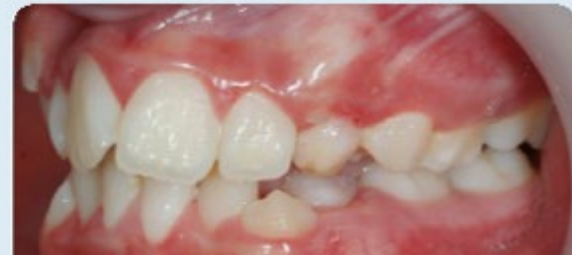

Dental crowding case
treated without extractions

Progress





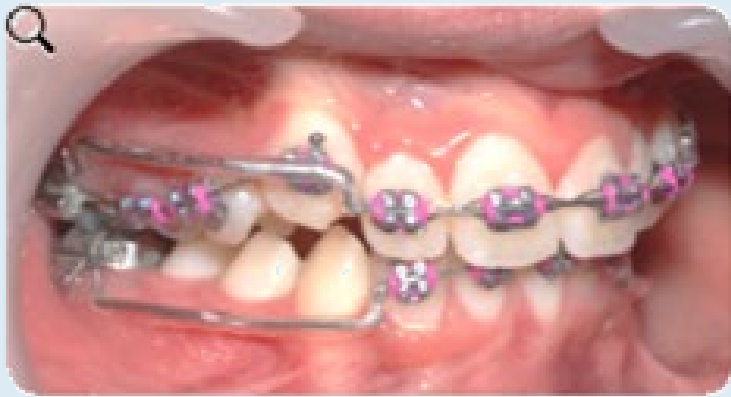

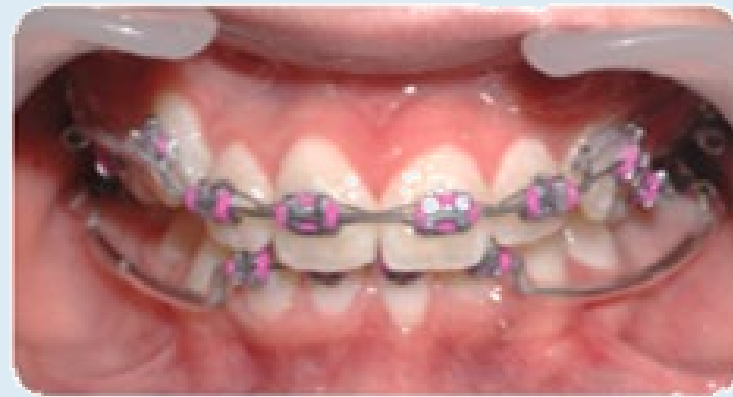

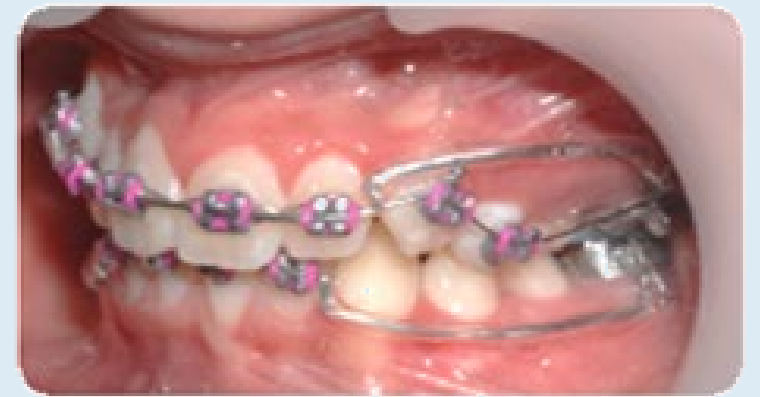

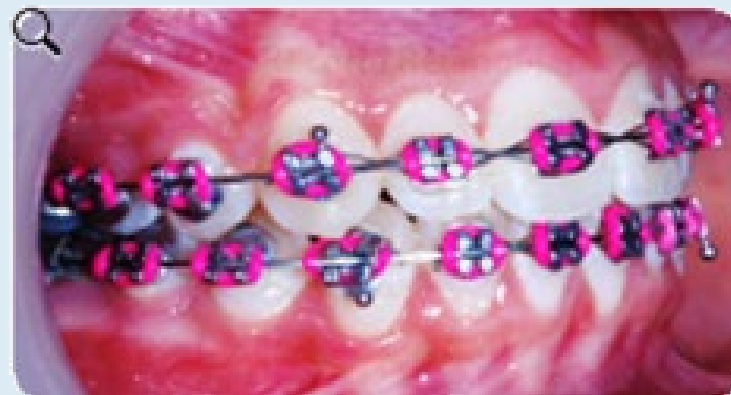

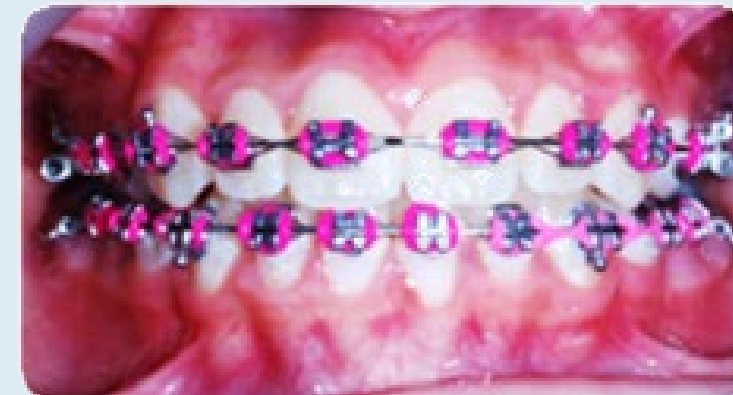

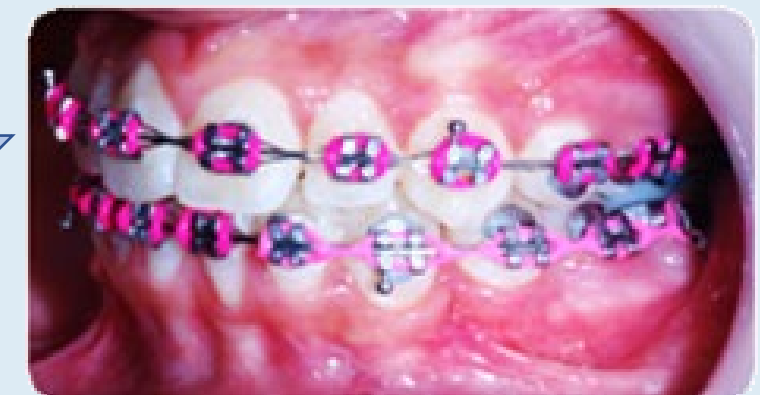

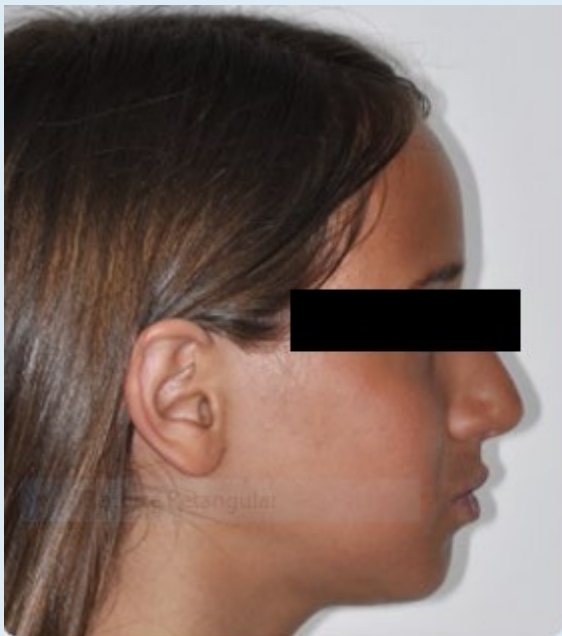

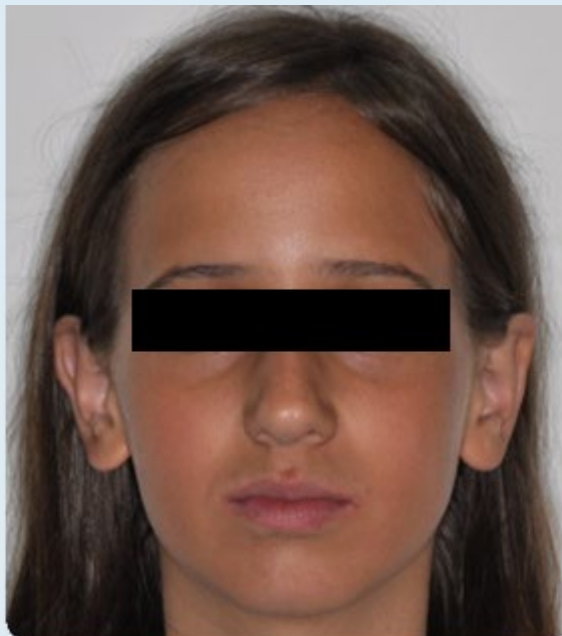

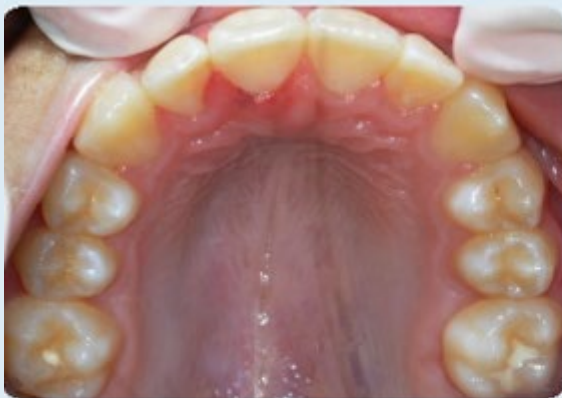

**Dental crowding case
treated without extractions**

Final



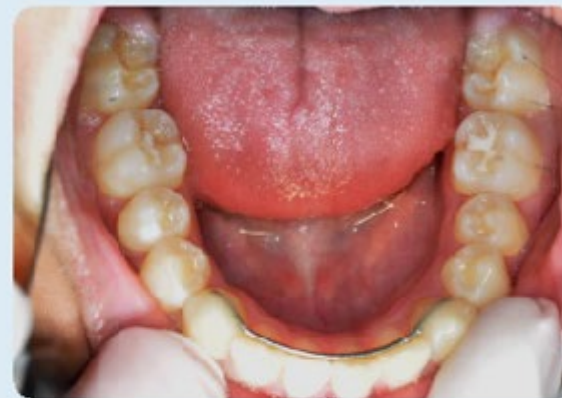

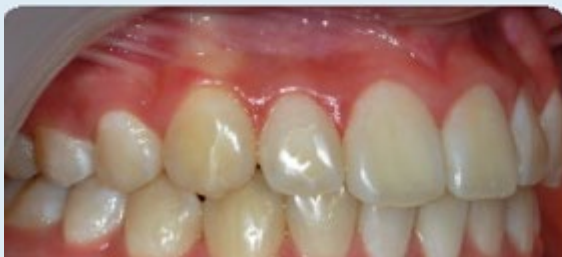

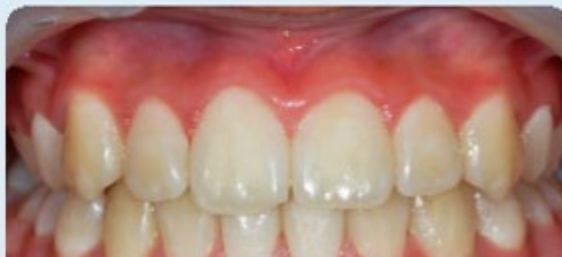

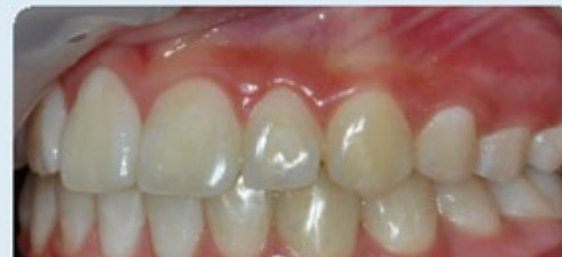

Recorte Retangular



**Dental crowding case
treated without extractions**

2 years after treatment

