



Ortopóvoa

Dentofacial deformity
Class III skeletal



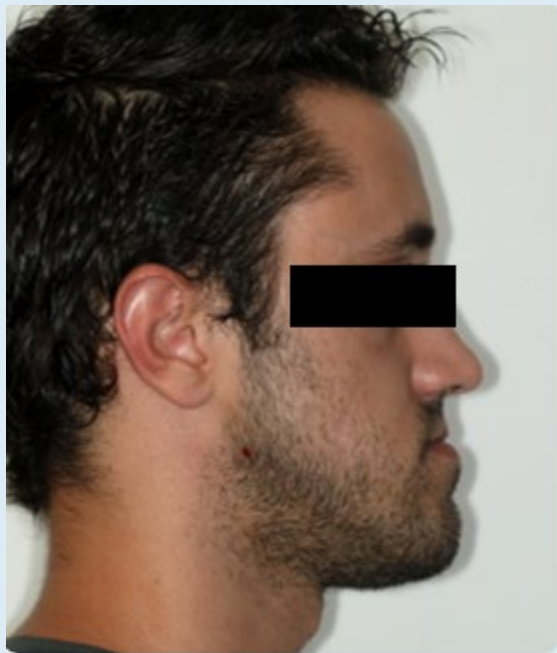

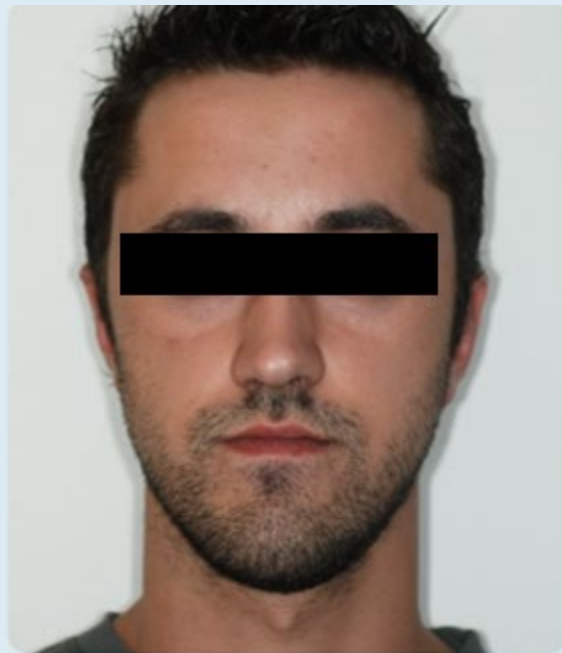

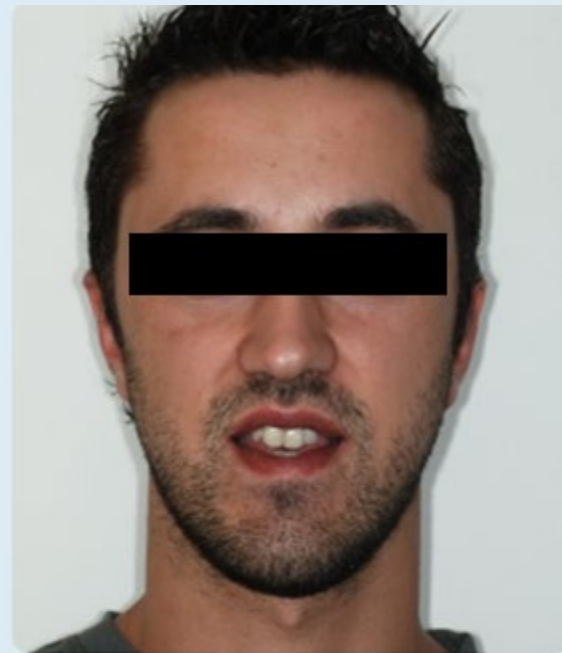

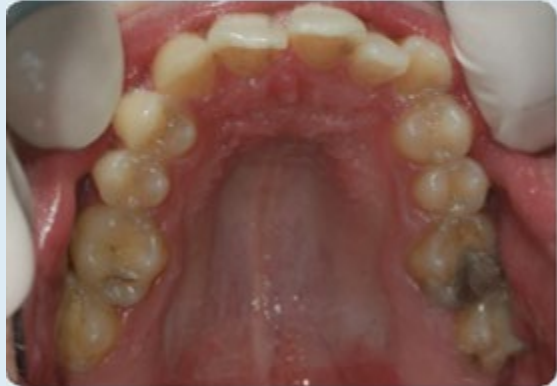

Class III skeletal
Orthodontic-surgical case

Initial





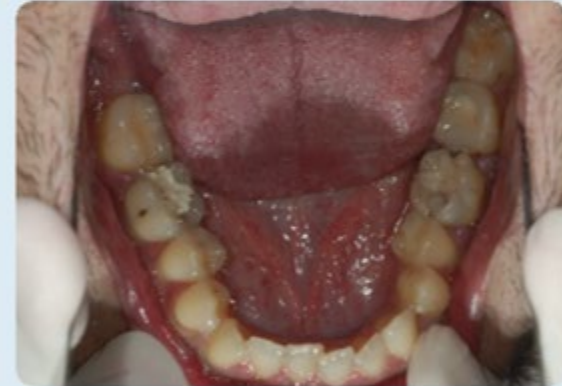

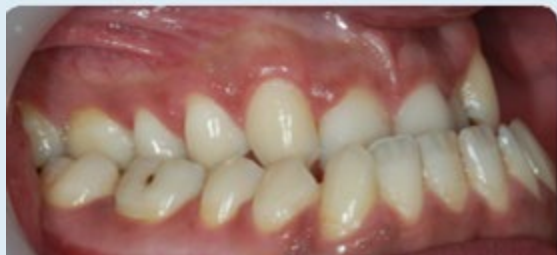

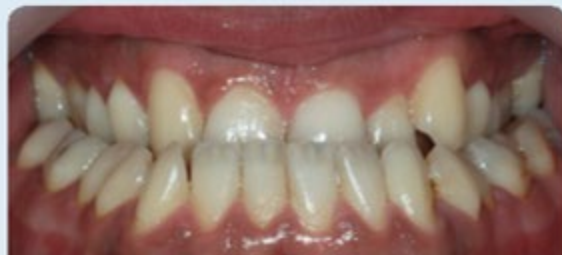

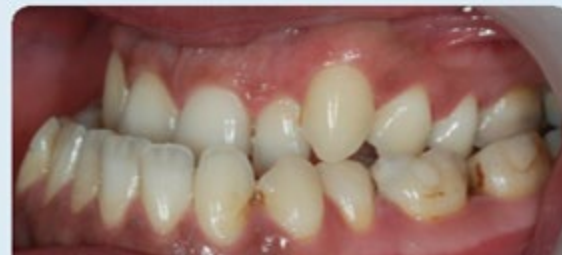

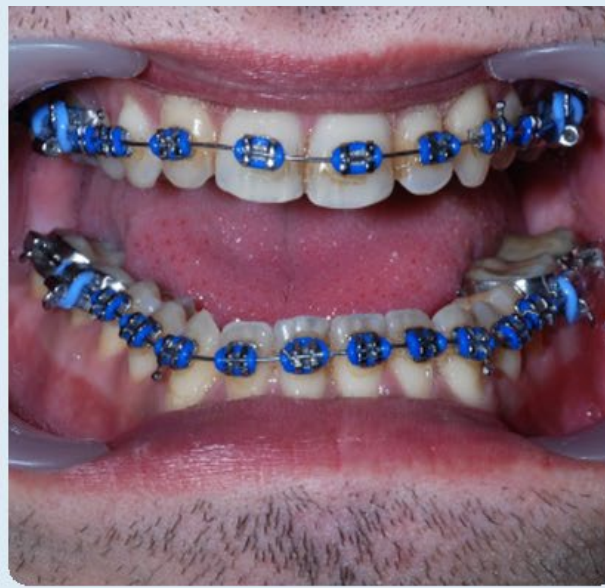

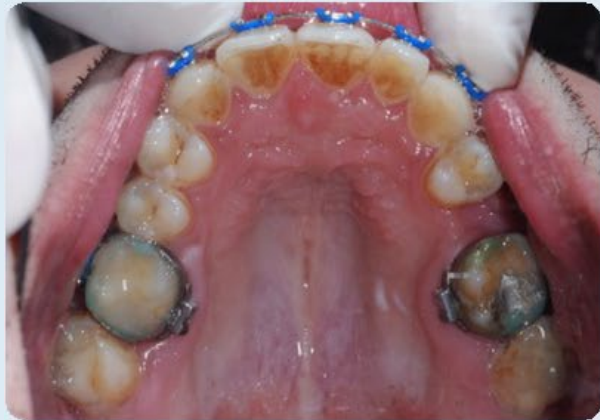

Class III skeletal
Orthodontic-surgical case

Progress





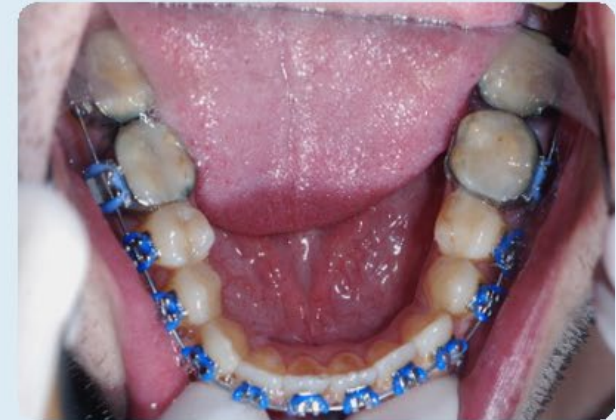

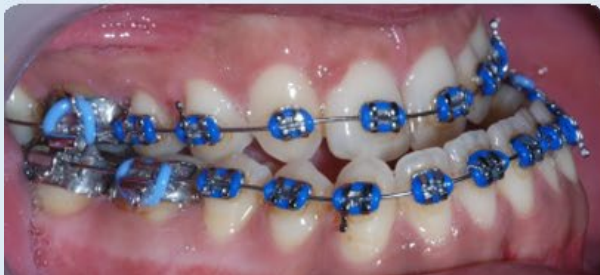

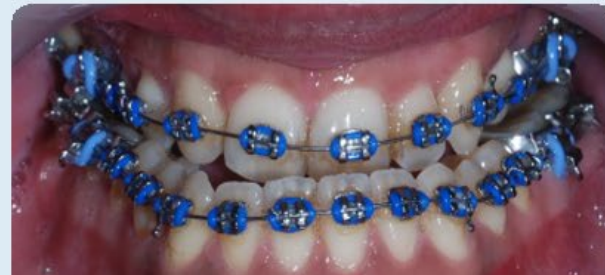

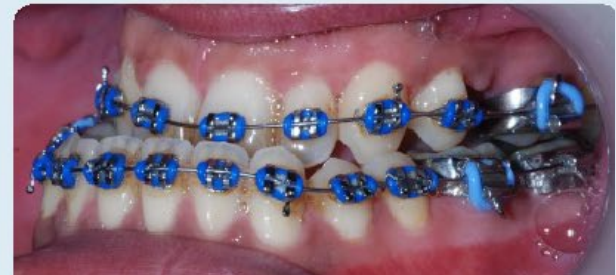

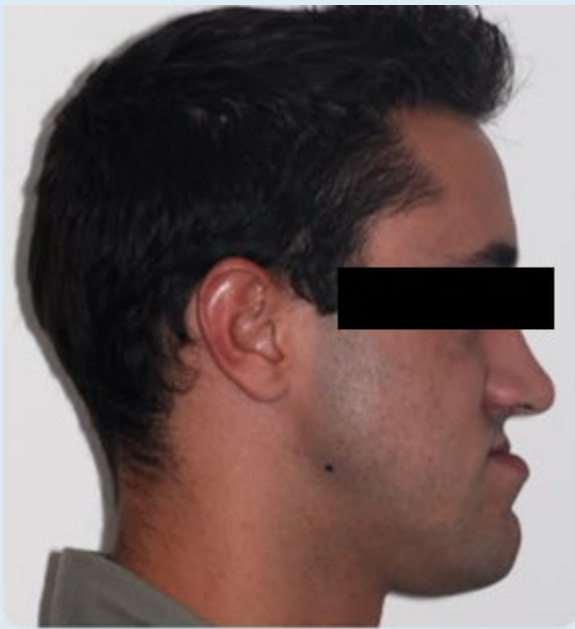

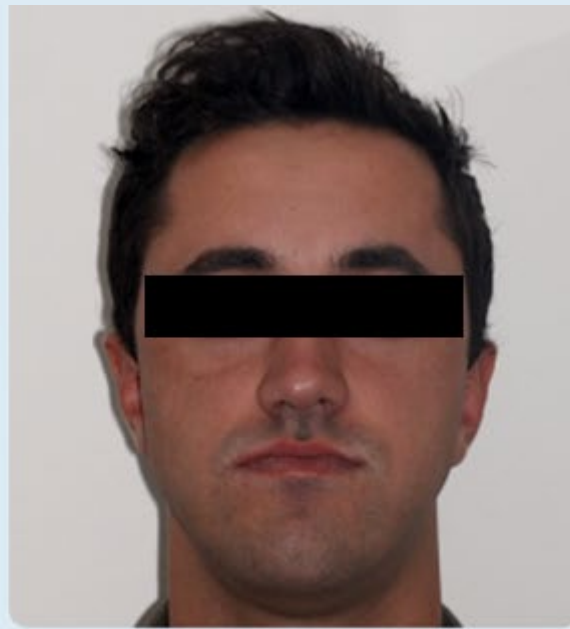

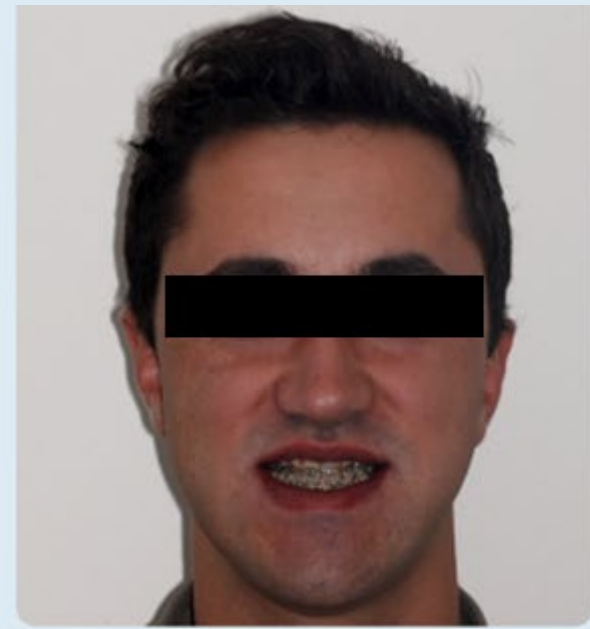

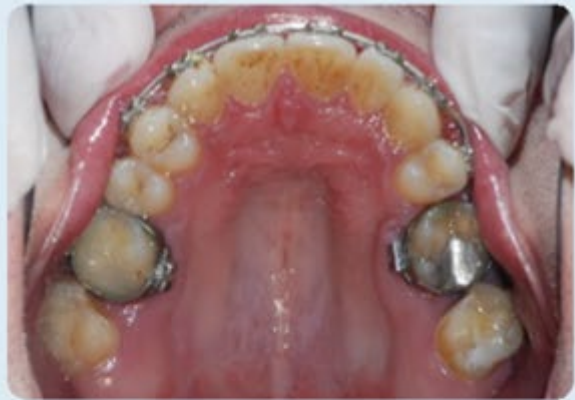

Class III skeletal
Orthodontic-surgical case
Pre-surgical





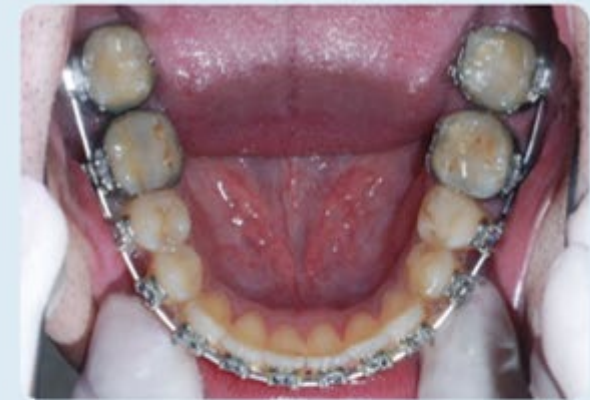

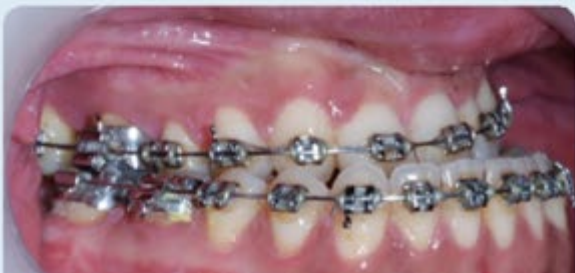

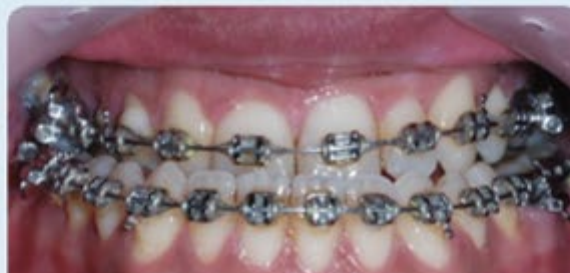

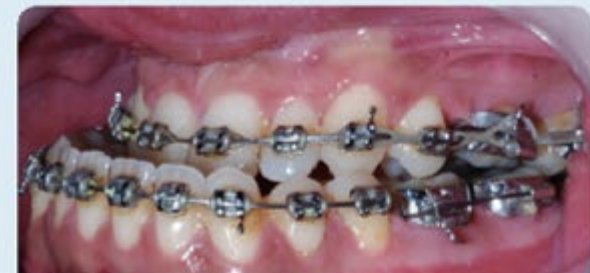

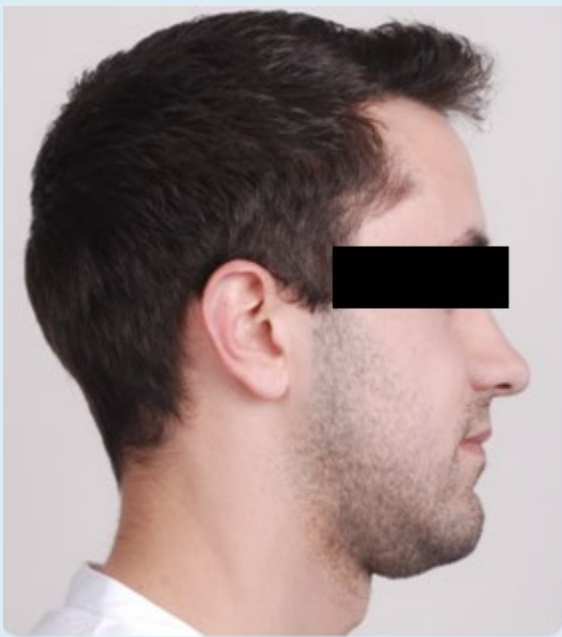

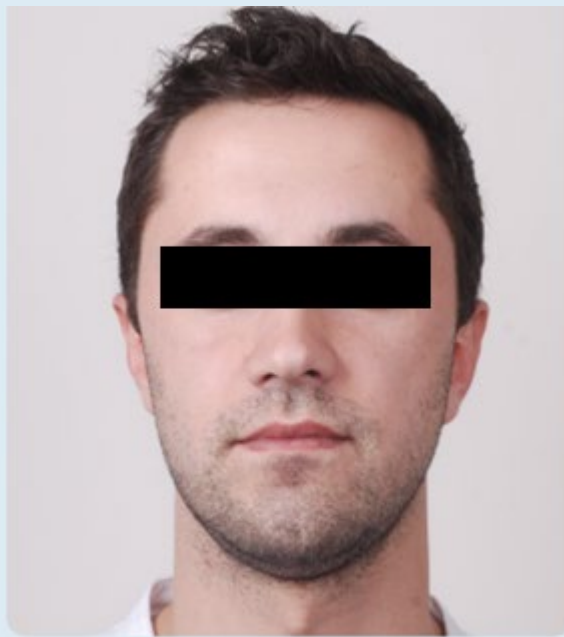

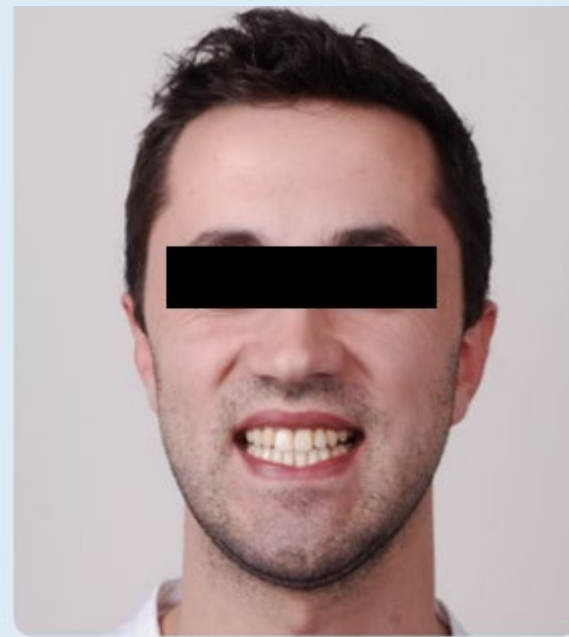

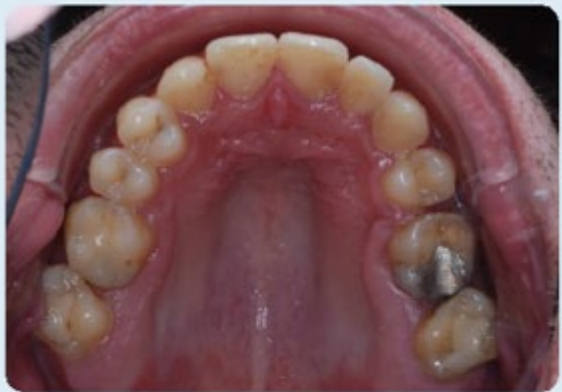

Class III skeletal
Orthodontic-surgical case

Final

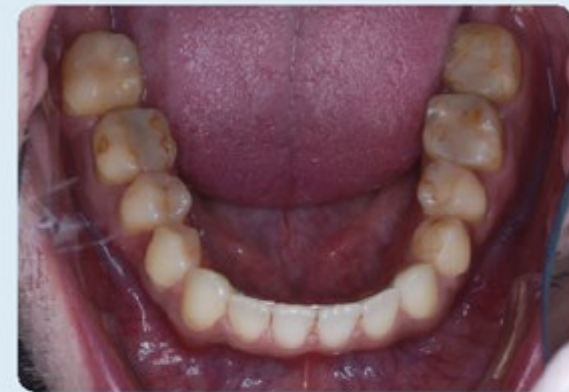

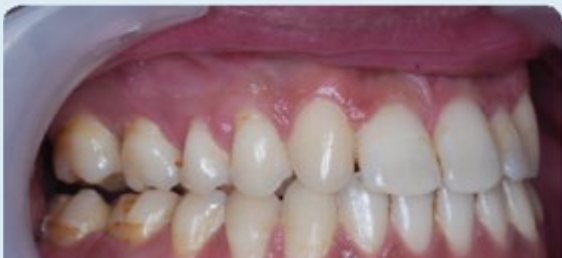

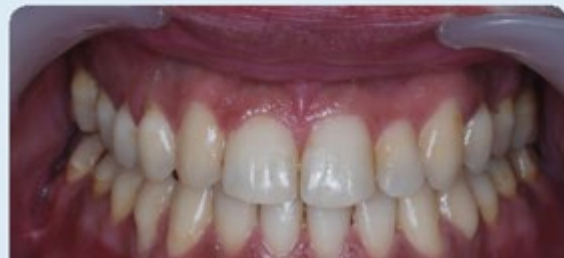

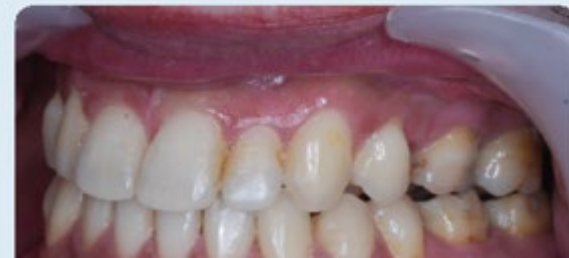

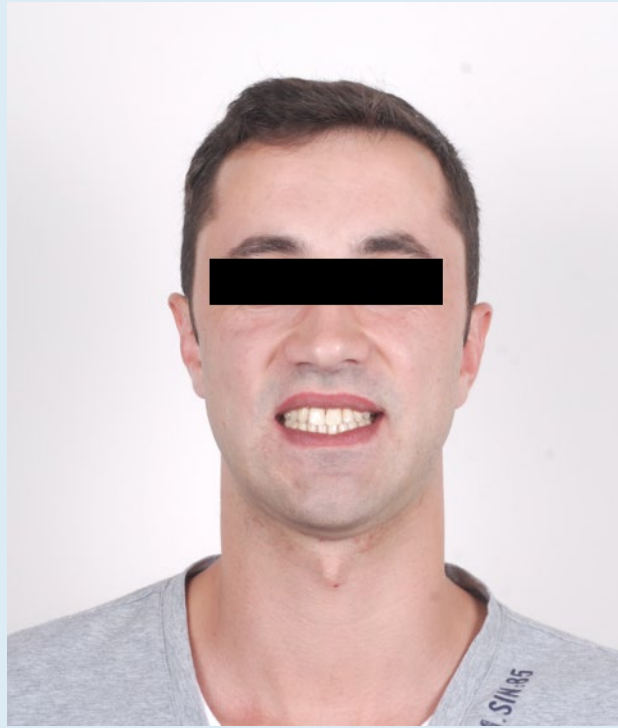

Classe III skeletal

2 years after treatment





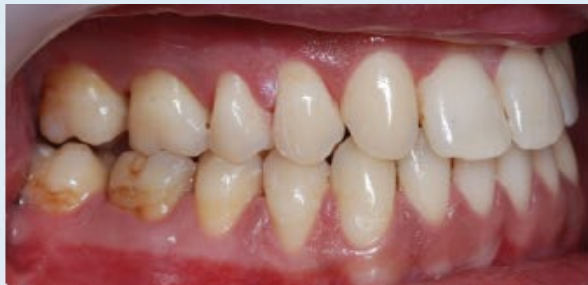

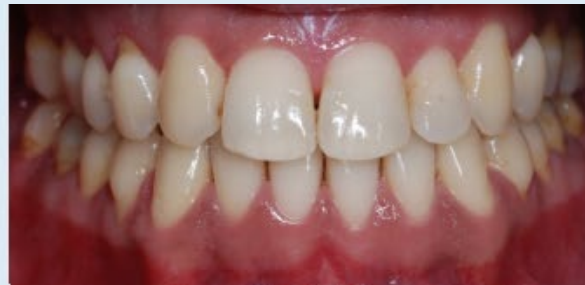

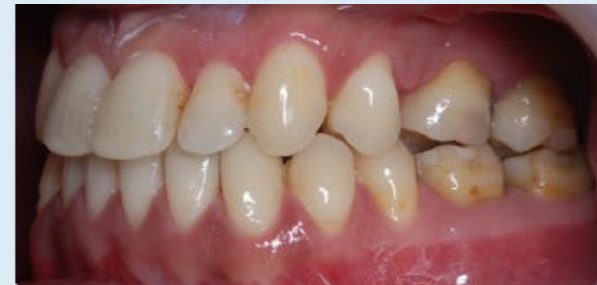

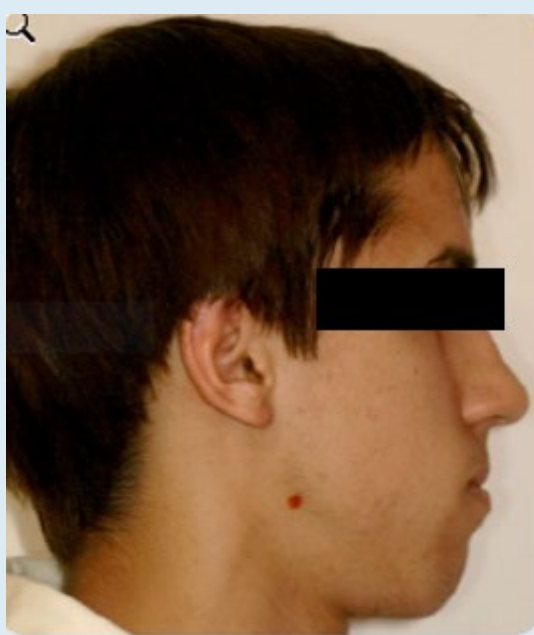

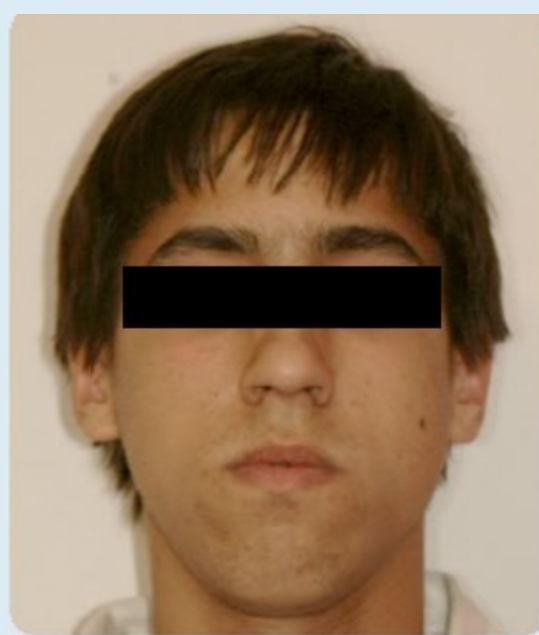

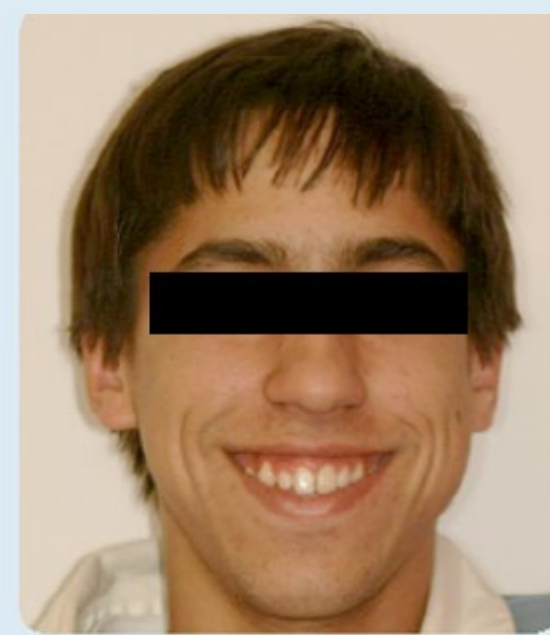

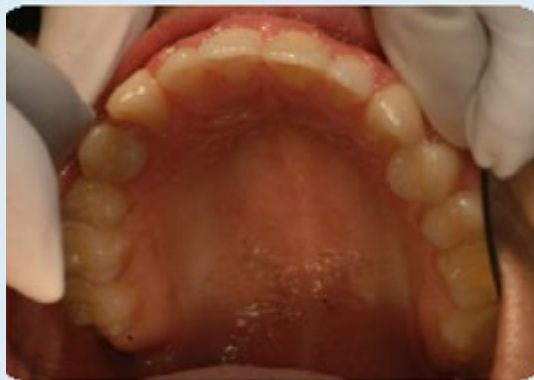

Class III skeletal
Orthodontic-surgical case

Initial





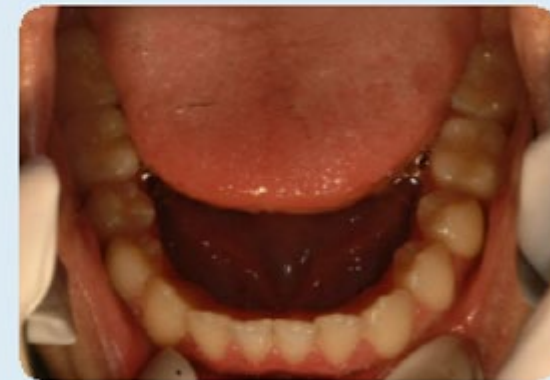

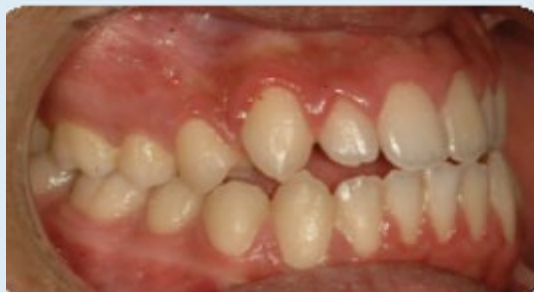

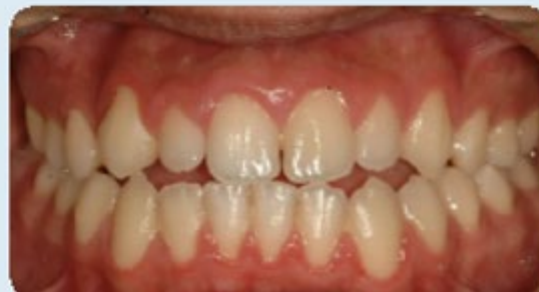

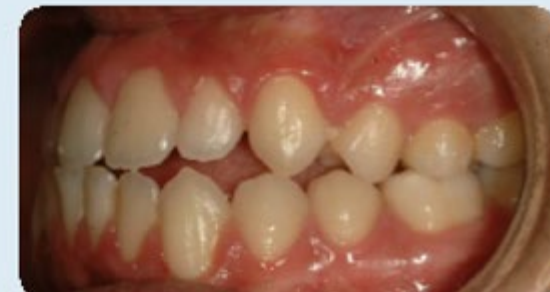

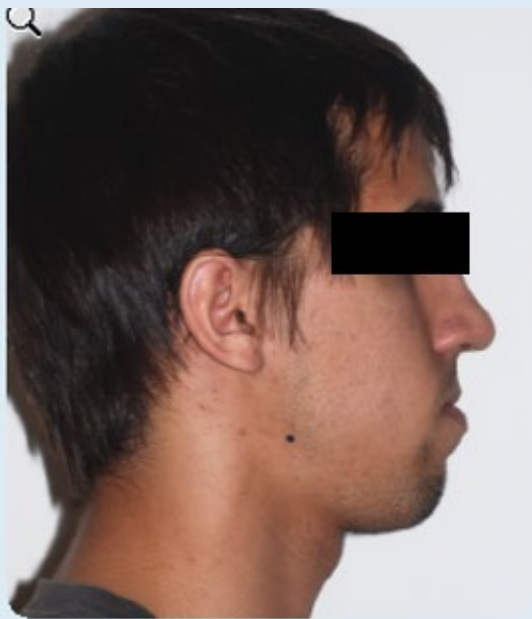

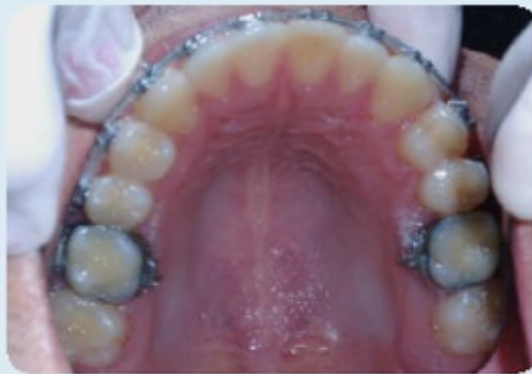

Class III skeletal
Orthodontic-surgical case
Pre-surgical





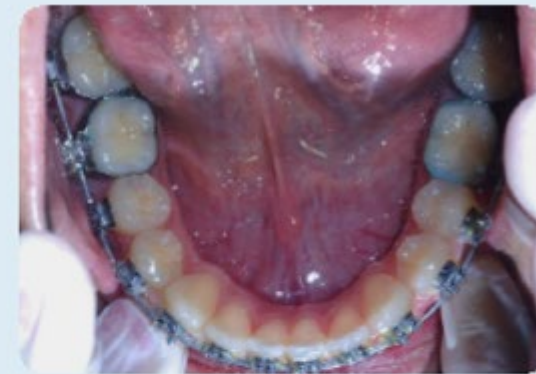

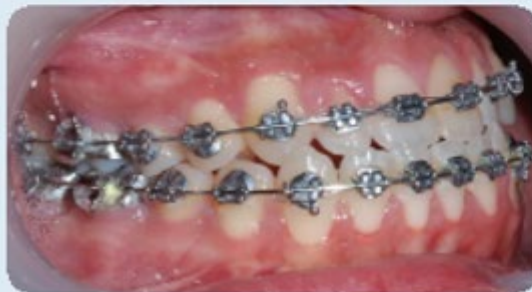

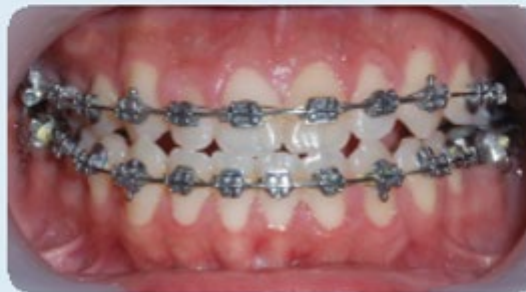

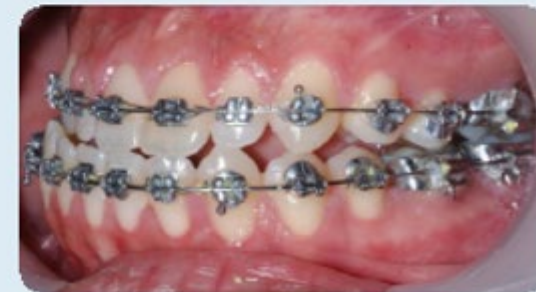

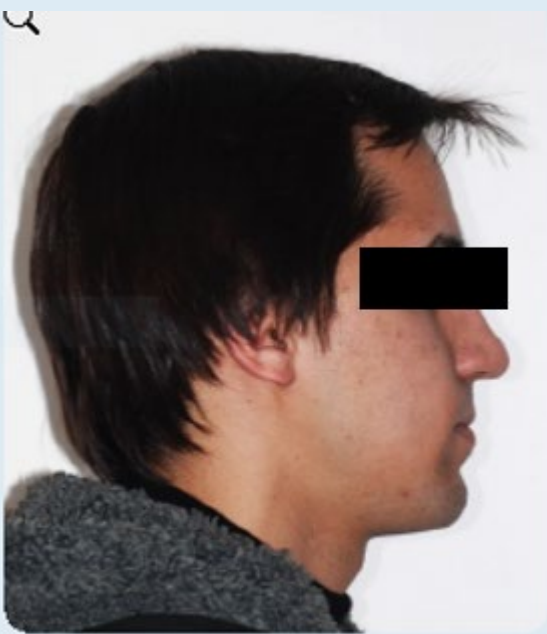

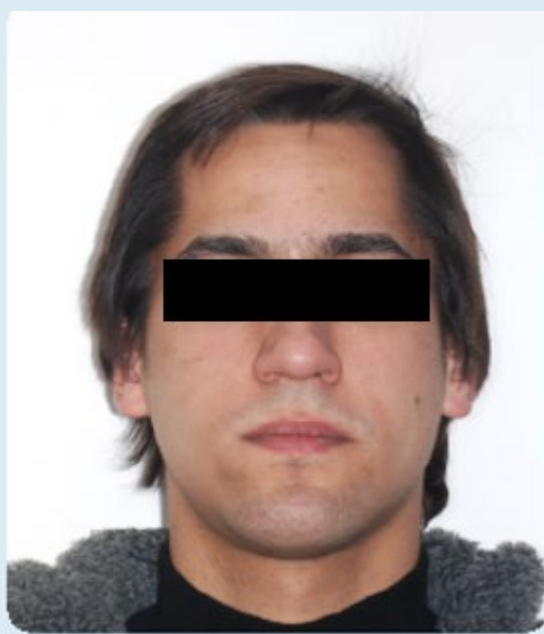

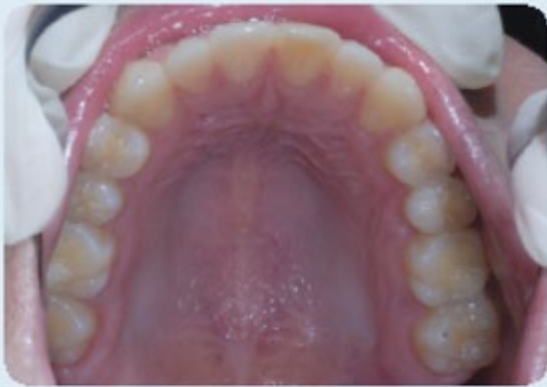

Class III skeletal
Orthodontic-surgical case

Final





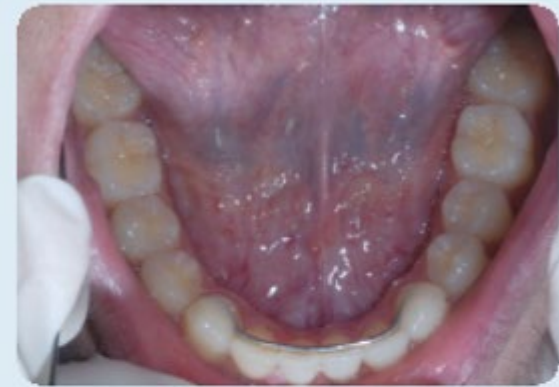

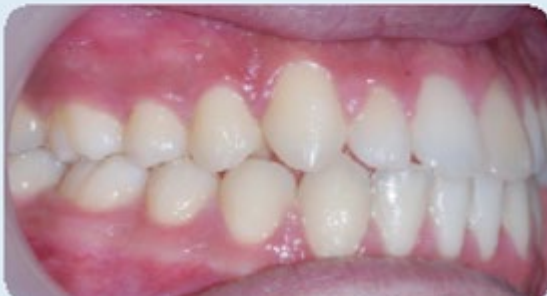

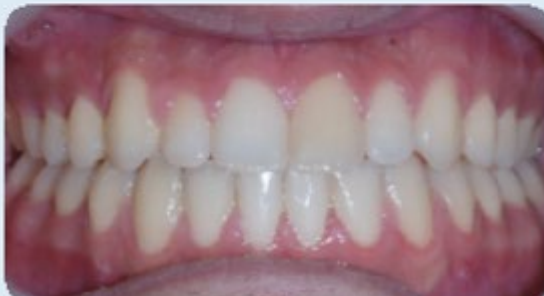

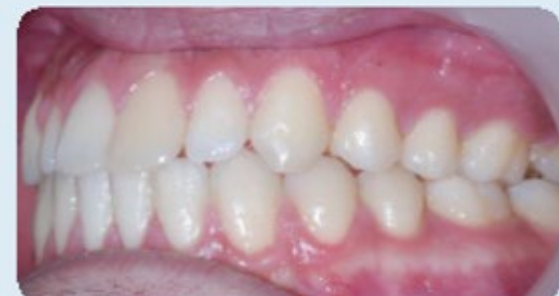

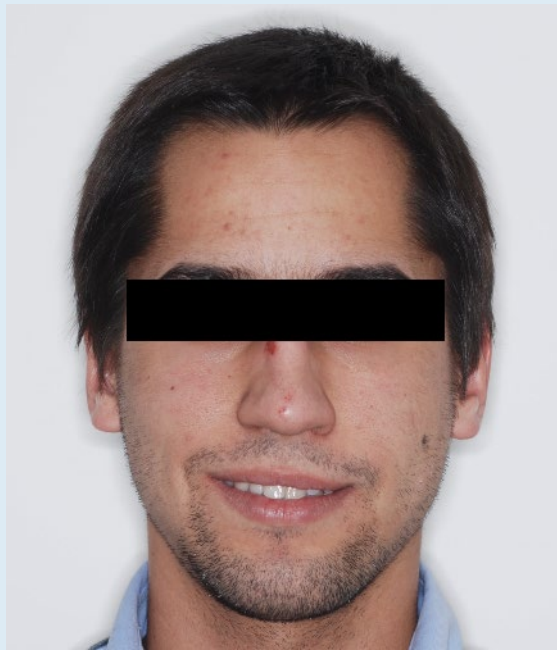

Class III skeletal

2 years after treatment

