Dentofacial deformity facial asymmetry



















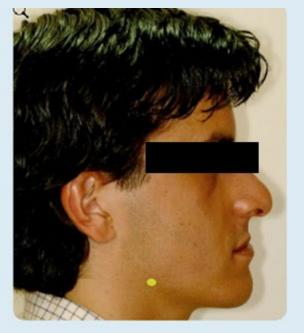

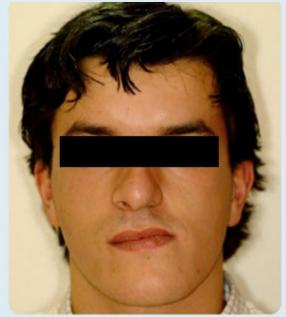

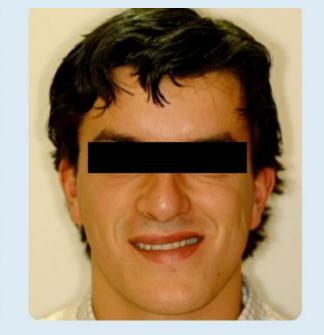

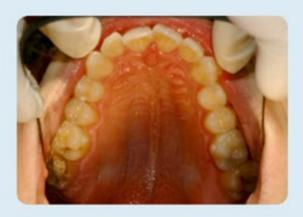

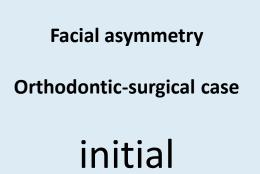

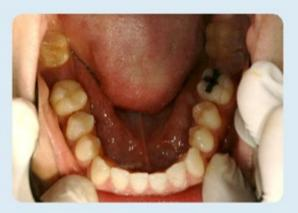

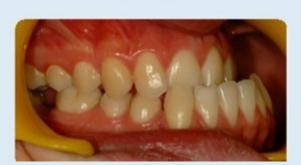

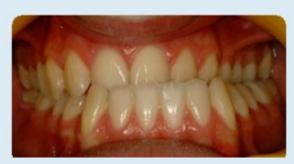

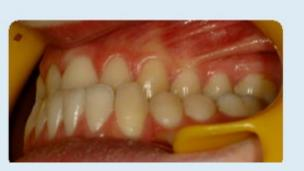

Facial asymmetry

Orthodontic-surgical case

progress

































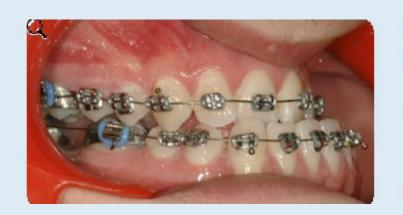

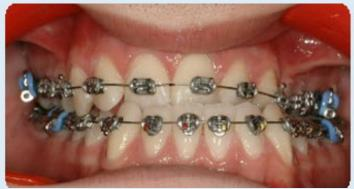

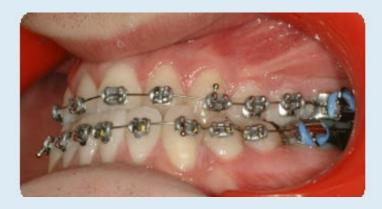

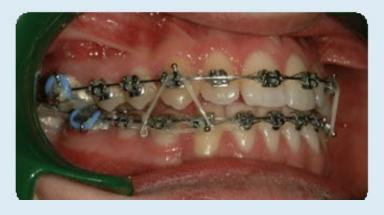

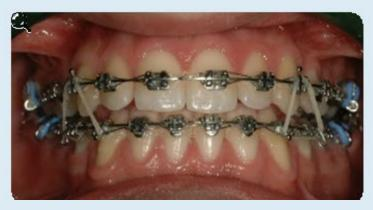

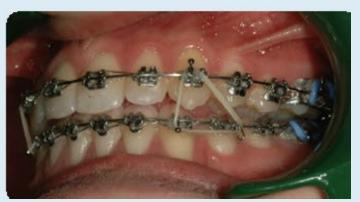

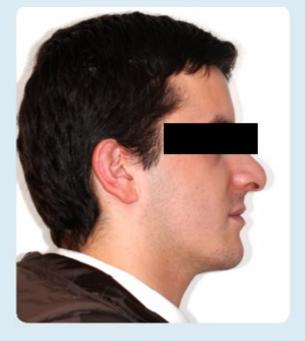

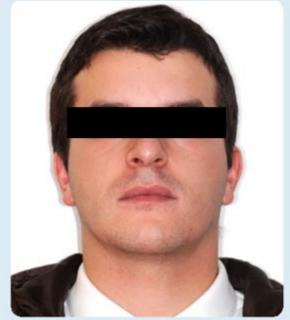

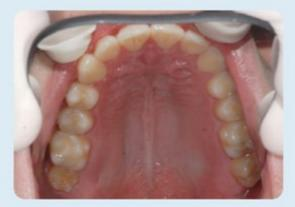

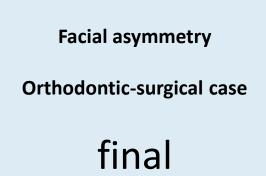

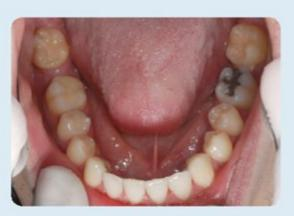

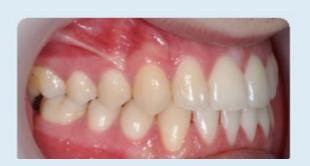

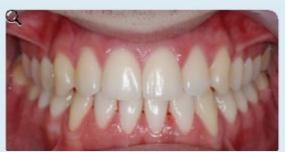

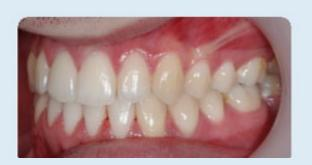

Facial asymmetry

2 years after treatment





