



Ortopóvoa

Protrusion case
treated with extractions



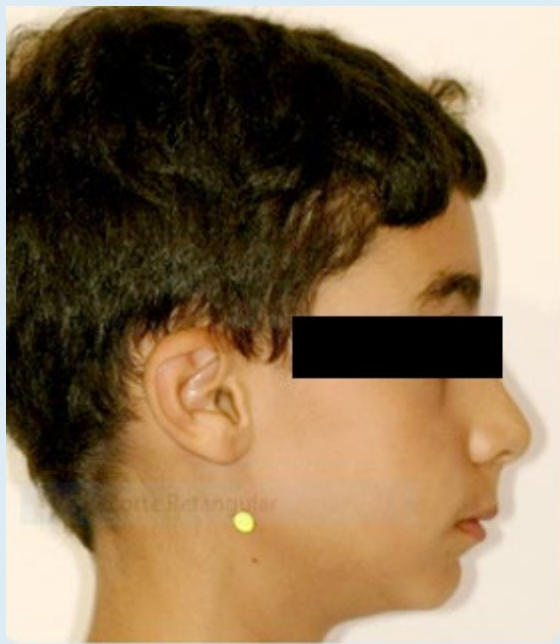

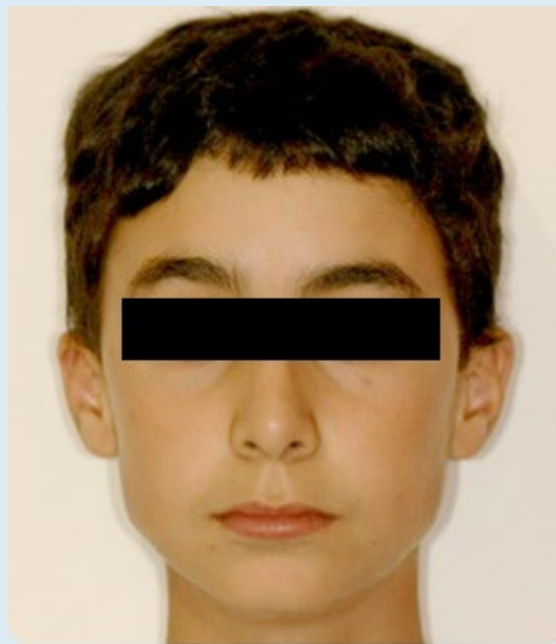

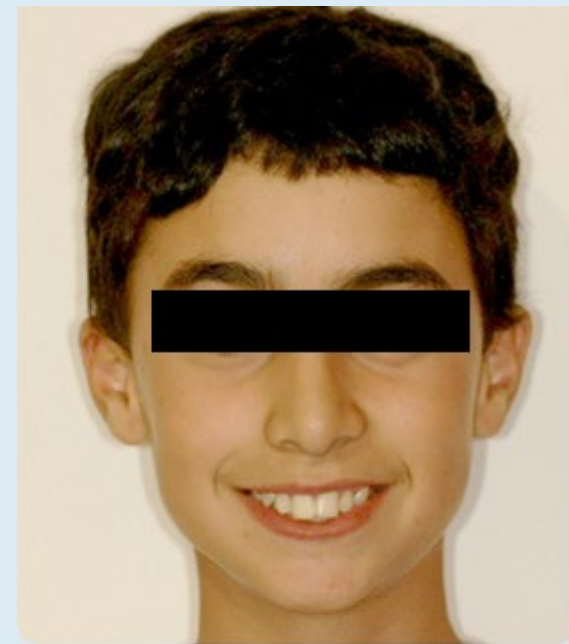

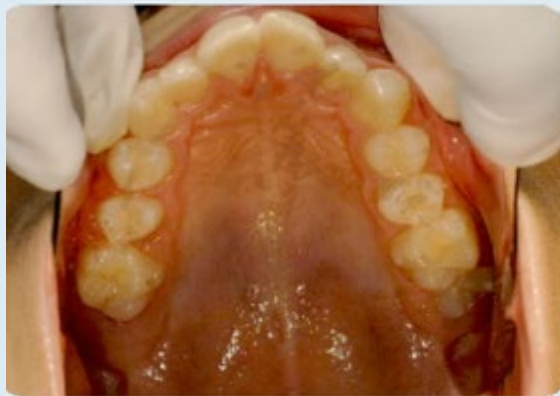

**Protrusion
treated with extractions**

Initial



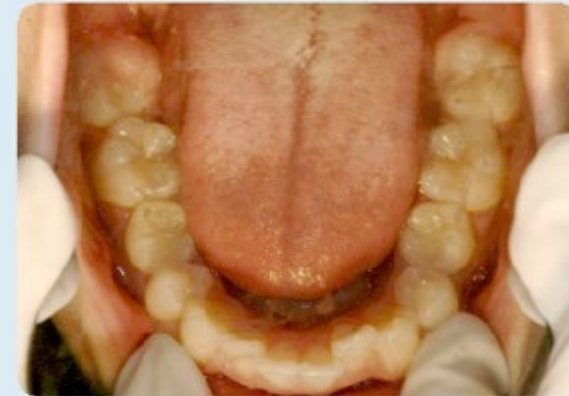

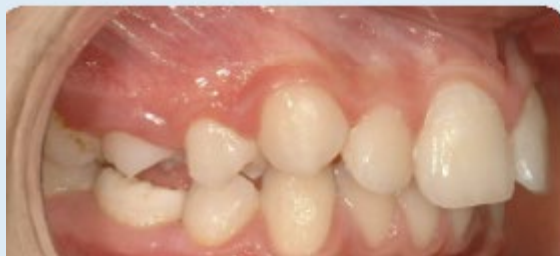

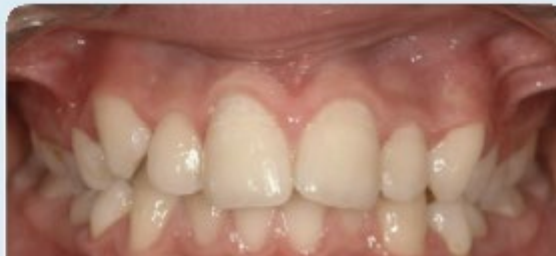

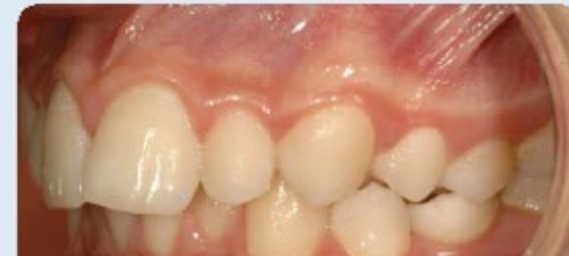

Protrusion
treated with extractions

Progress





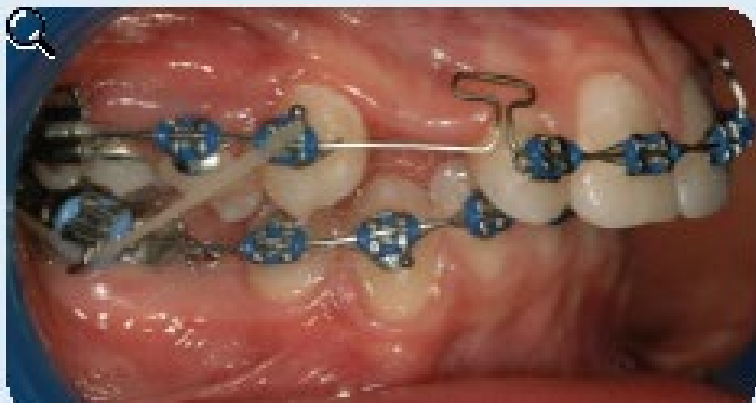

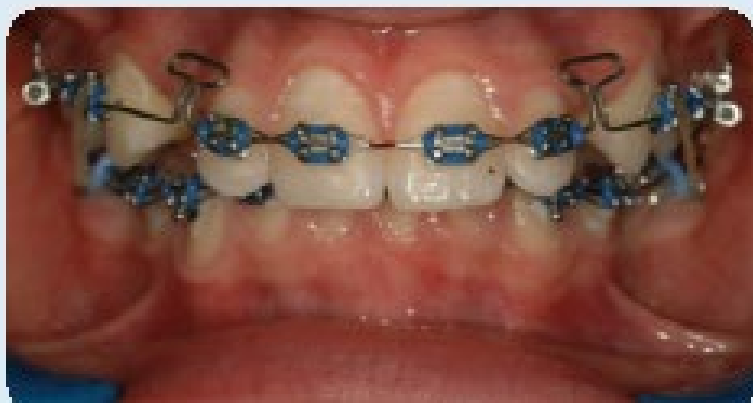

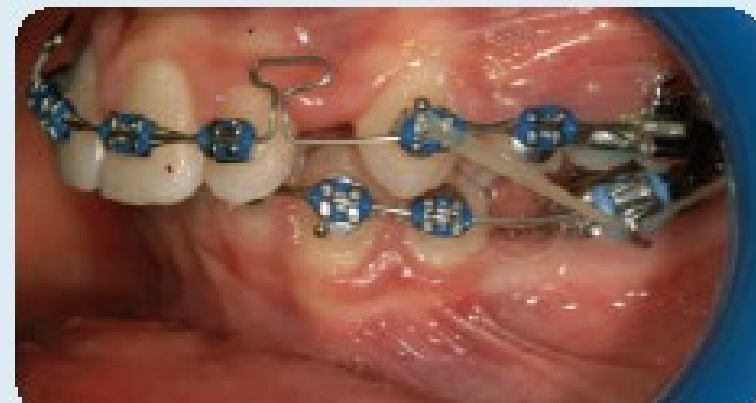

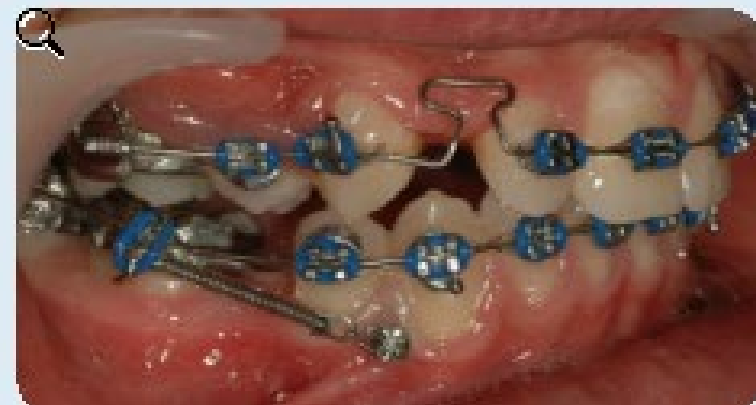

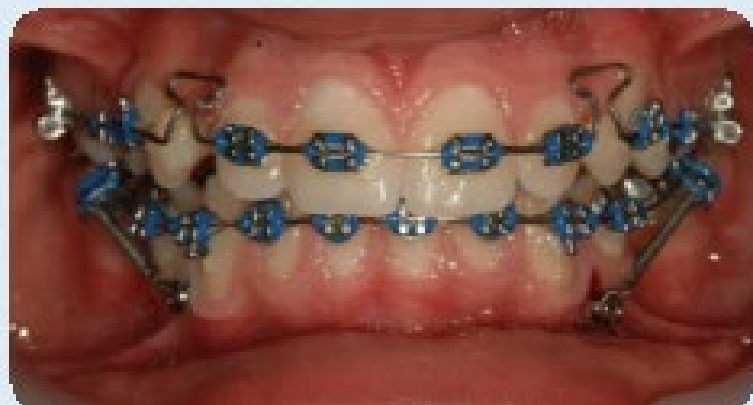

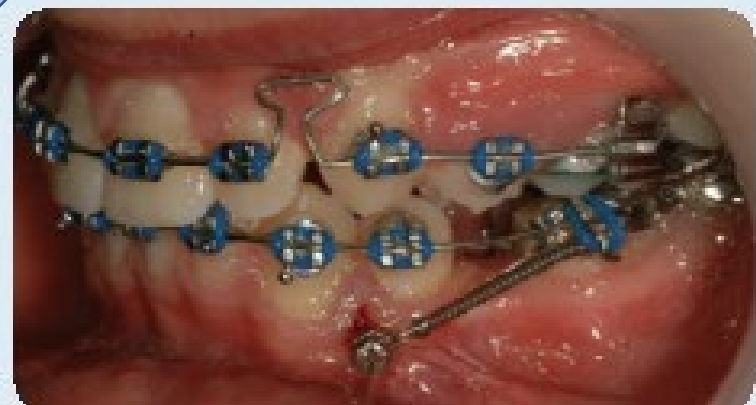

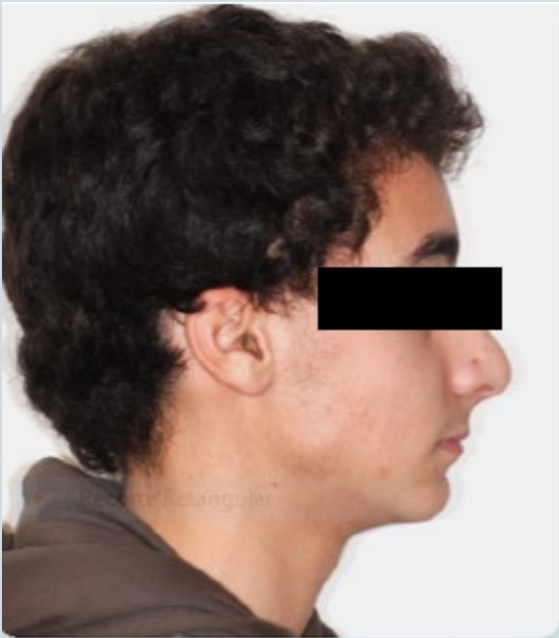

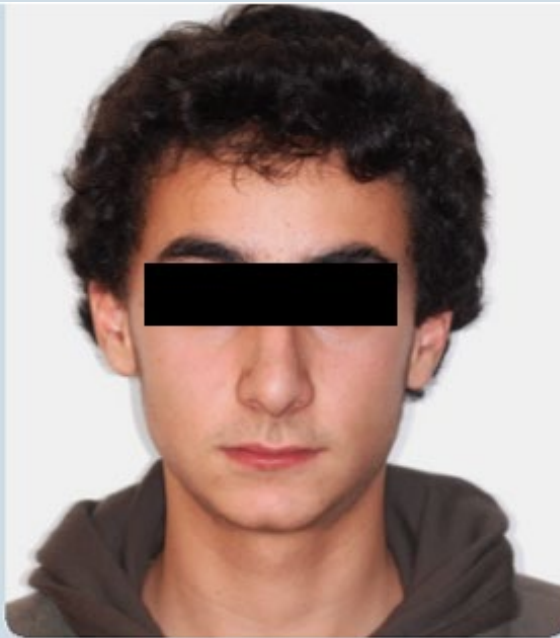

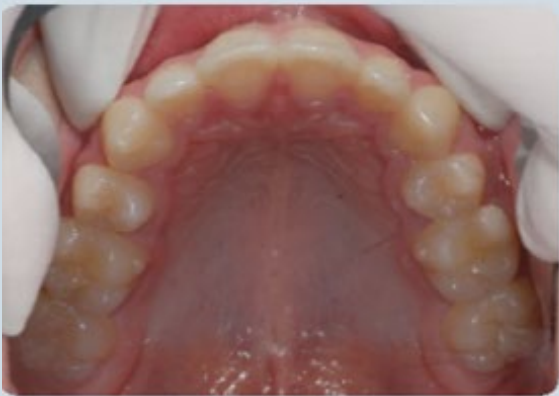

**Protrusion
treated with extractions**

Final





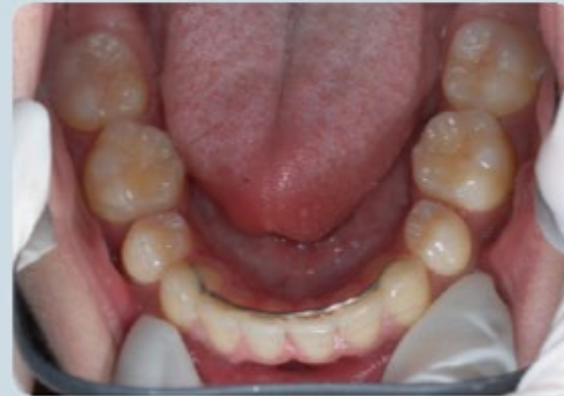

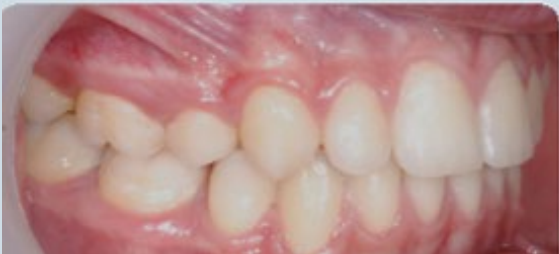

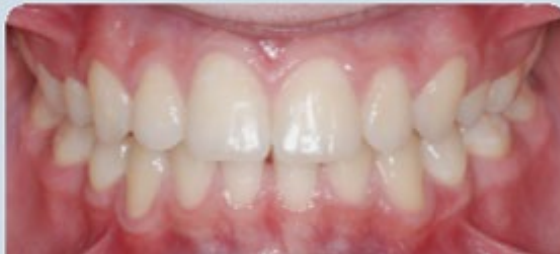

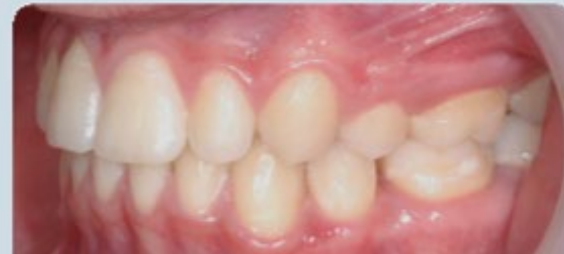

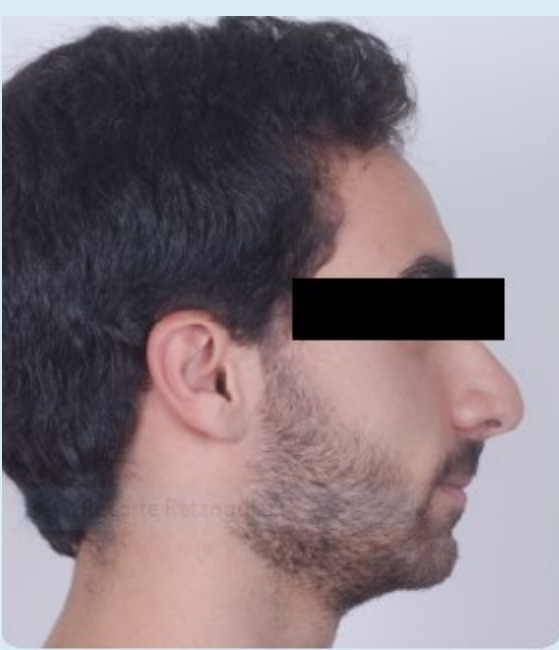

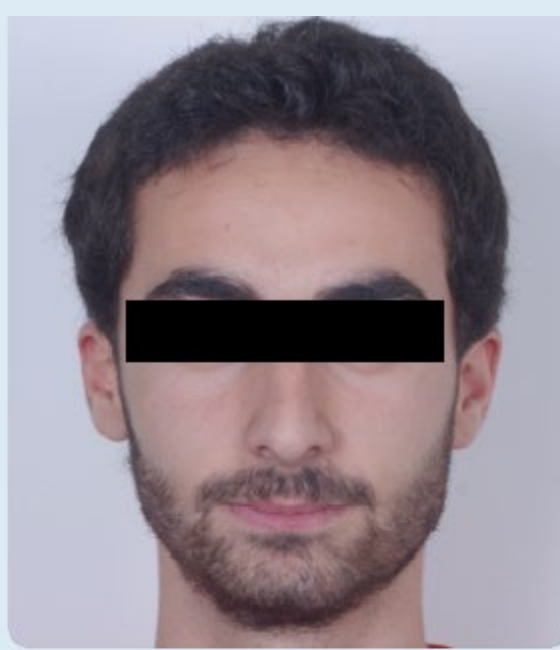

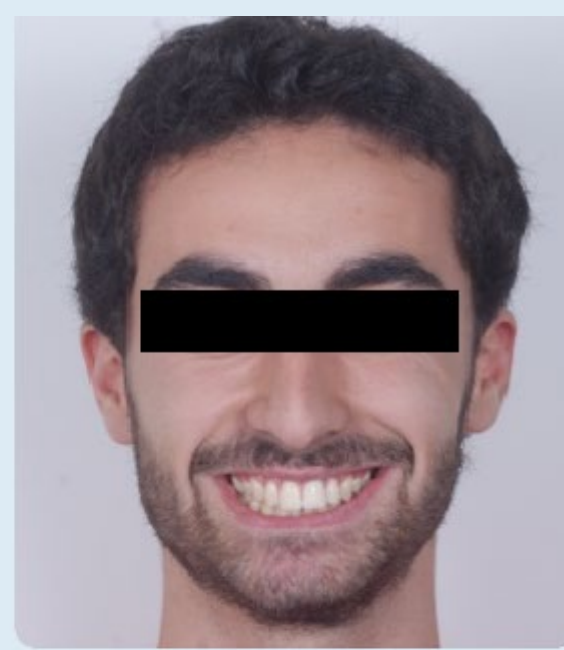

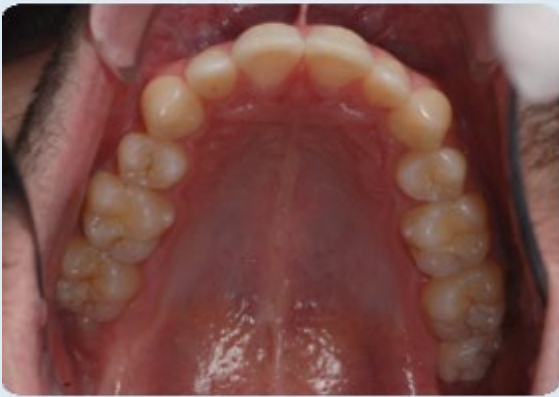

**Protrusion
treated with extractions**

**7 years after
treatment**

